検討症例①

70歳代、男性。膵液(ENPD留置下)

- 膵頭部主膵管の狭窄と尾側の拡張



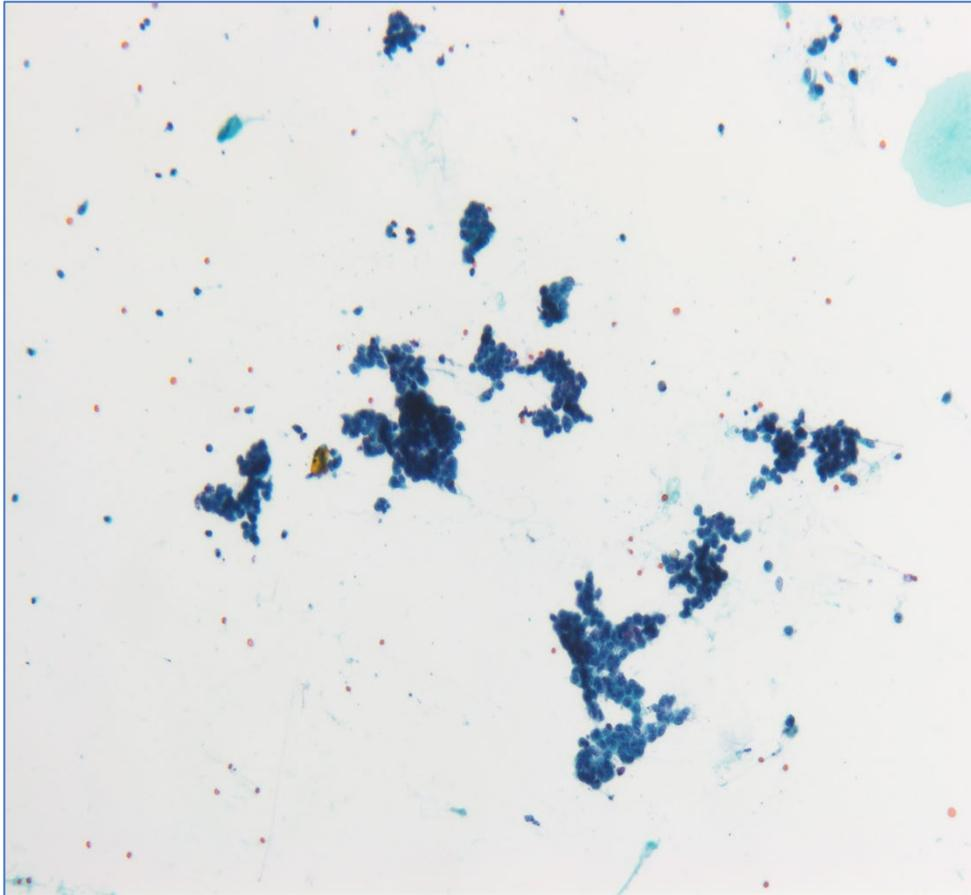

対物 ×10



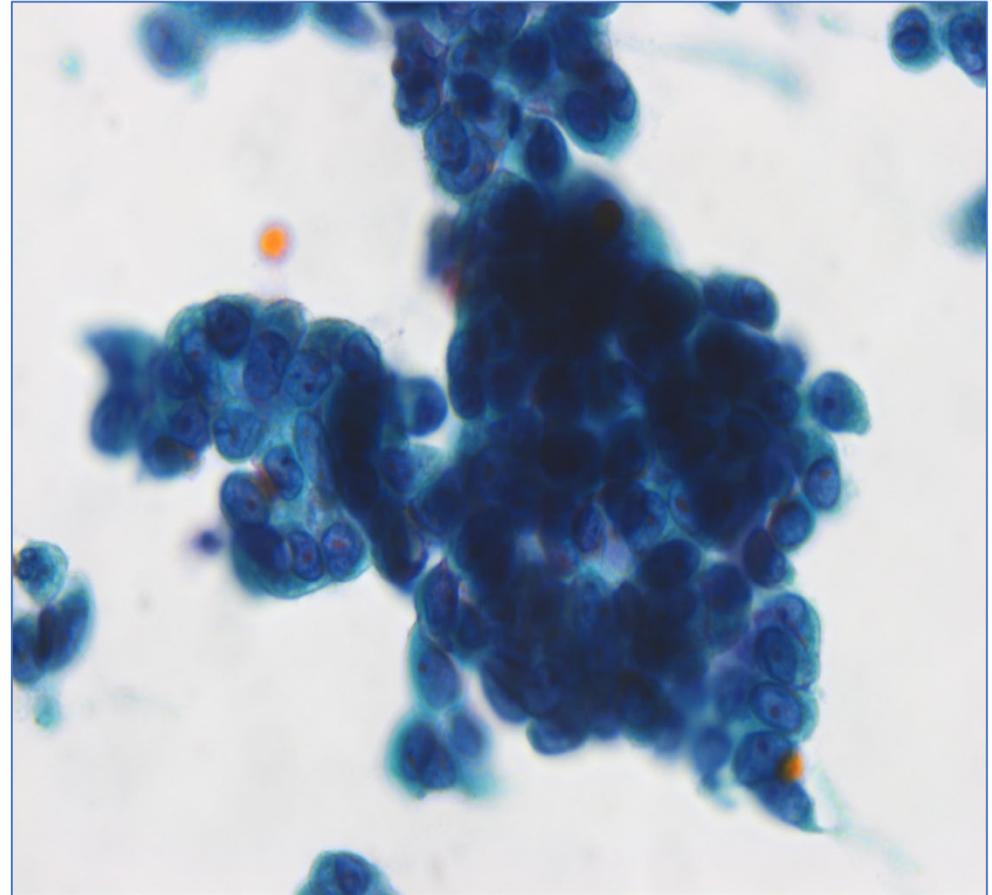

対物
×60

検討症例②

30歳代、女性。 摘出された膵腫瘍の剖面擦過標本



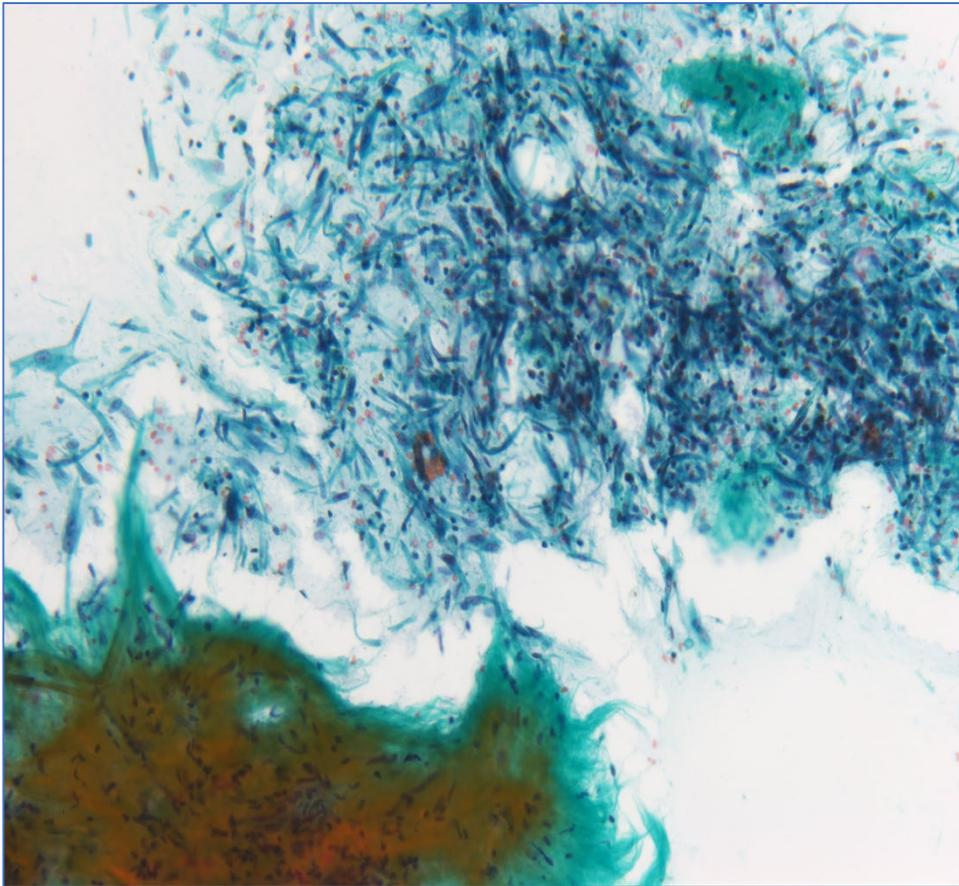

対物 ×10



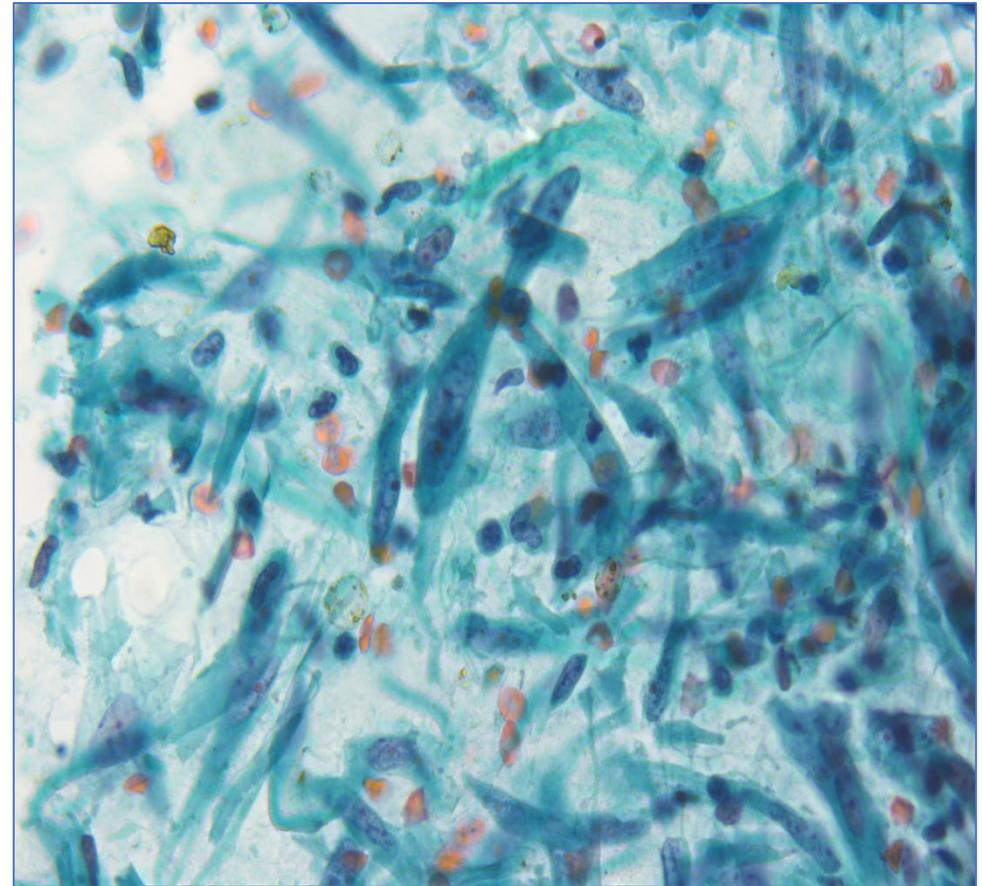

対物
×60