# 検討症例 1

90歳代 男性

心嚢液

慢性心嚢液貯留



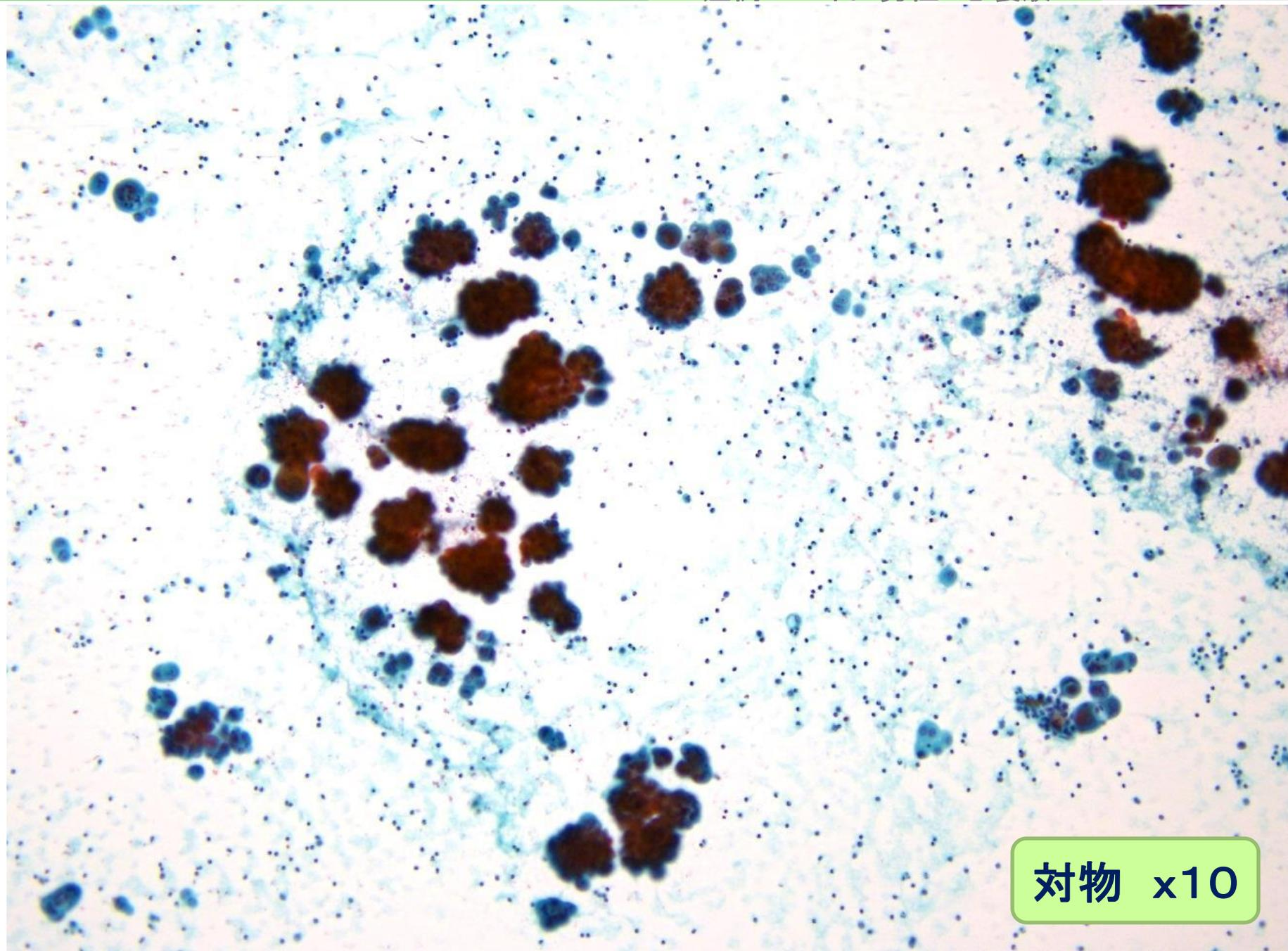

対物 x10



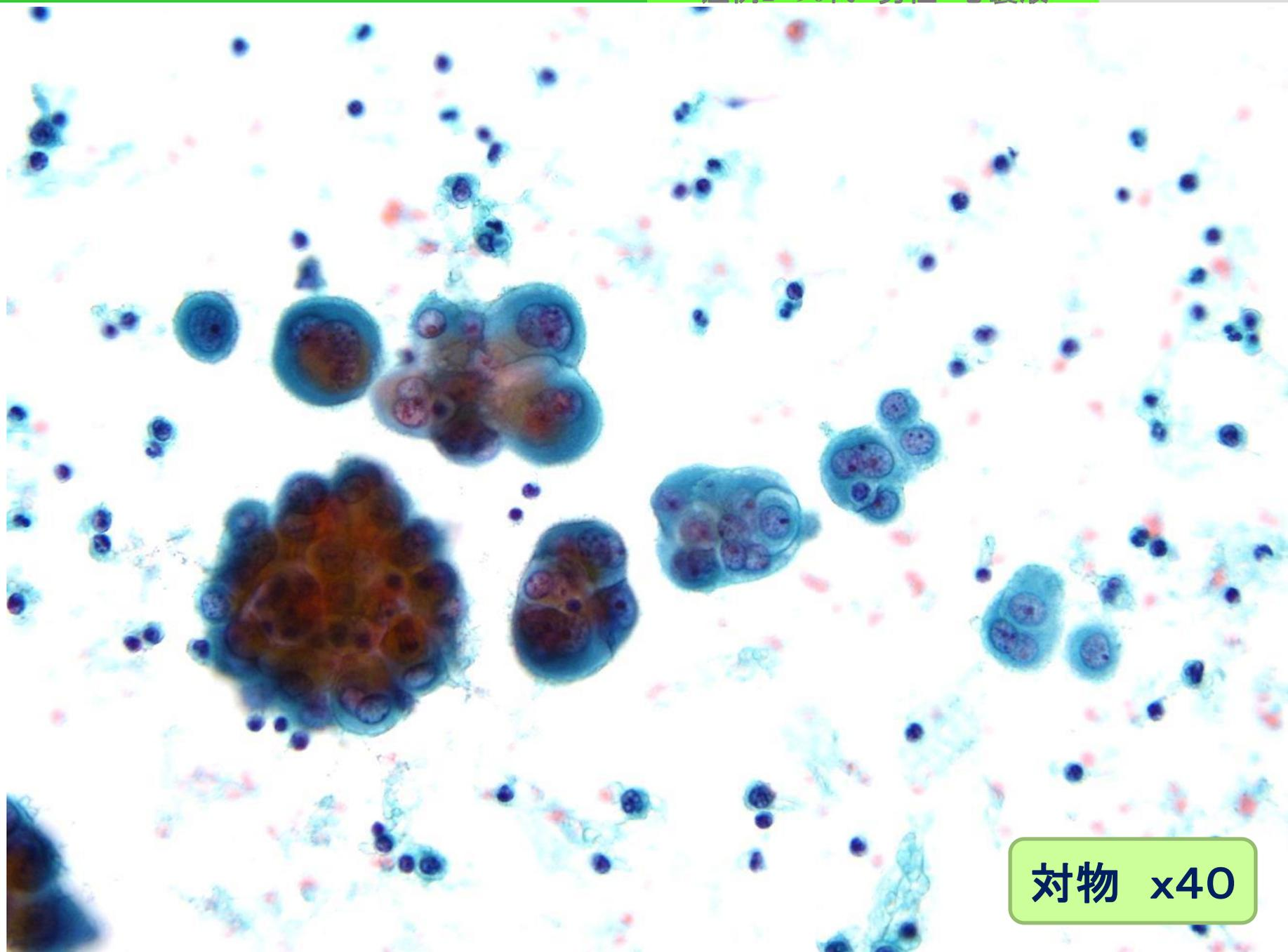

対物 x40



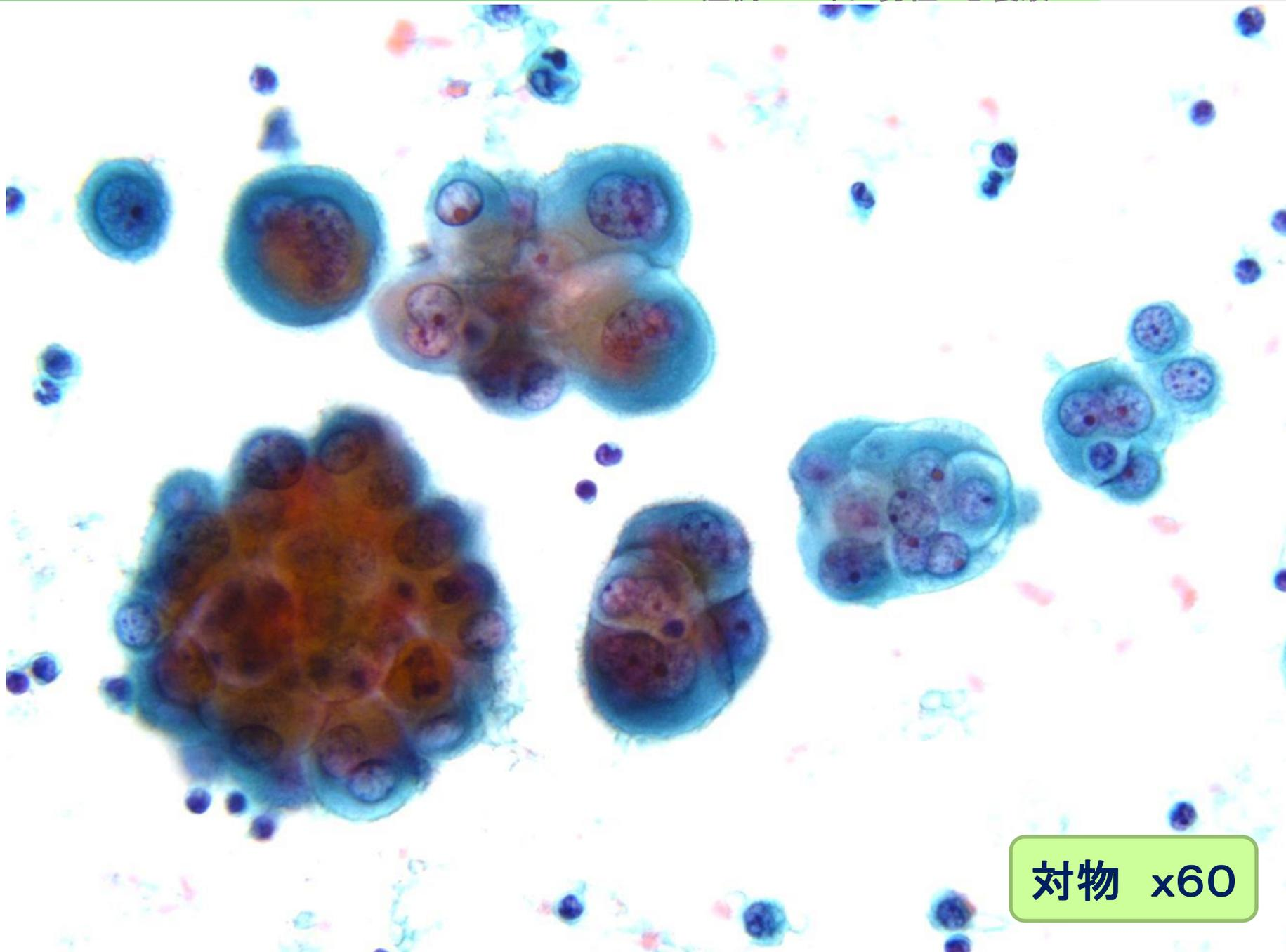

対物 x60



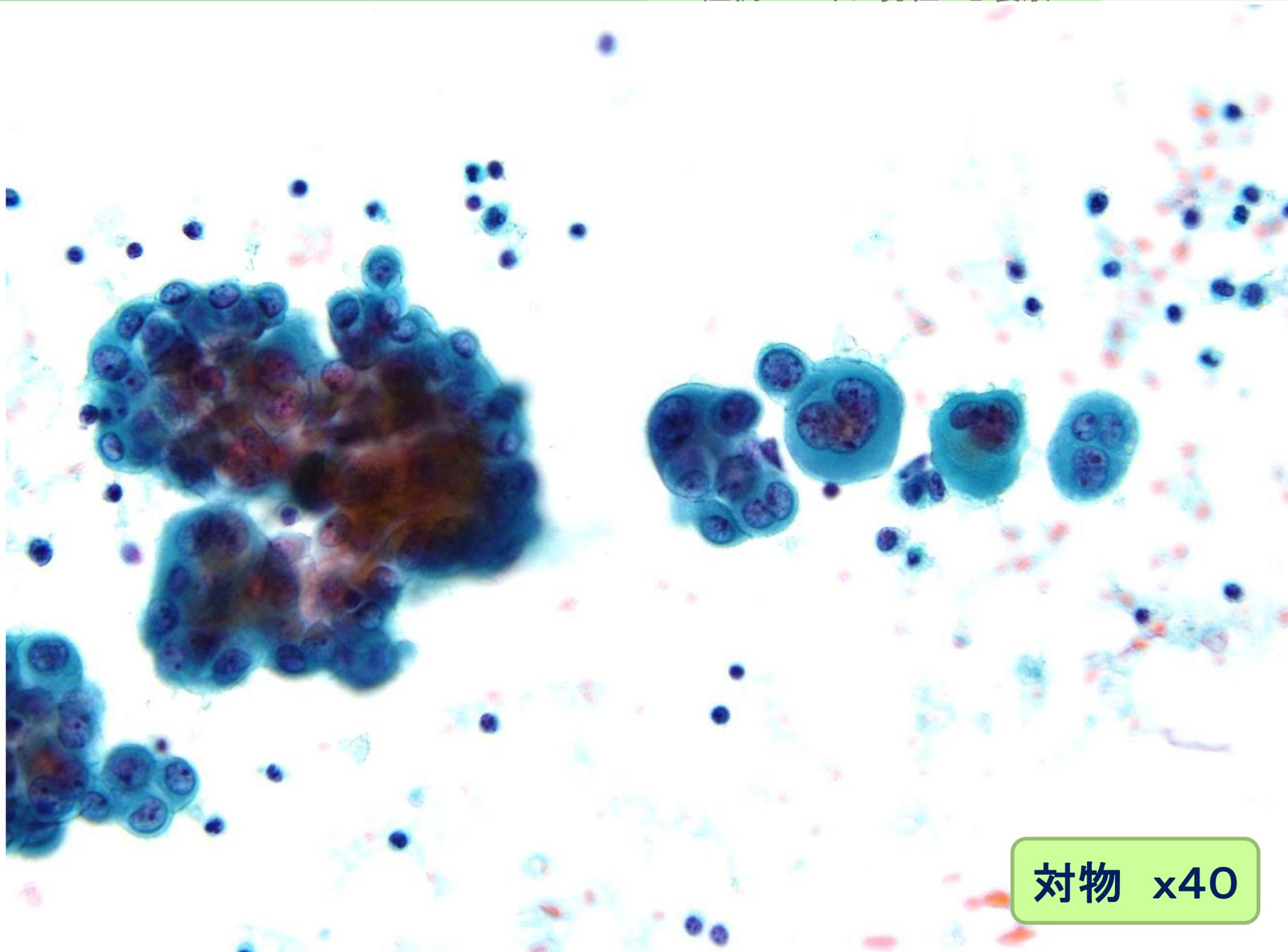

対物 x40



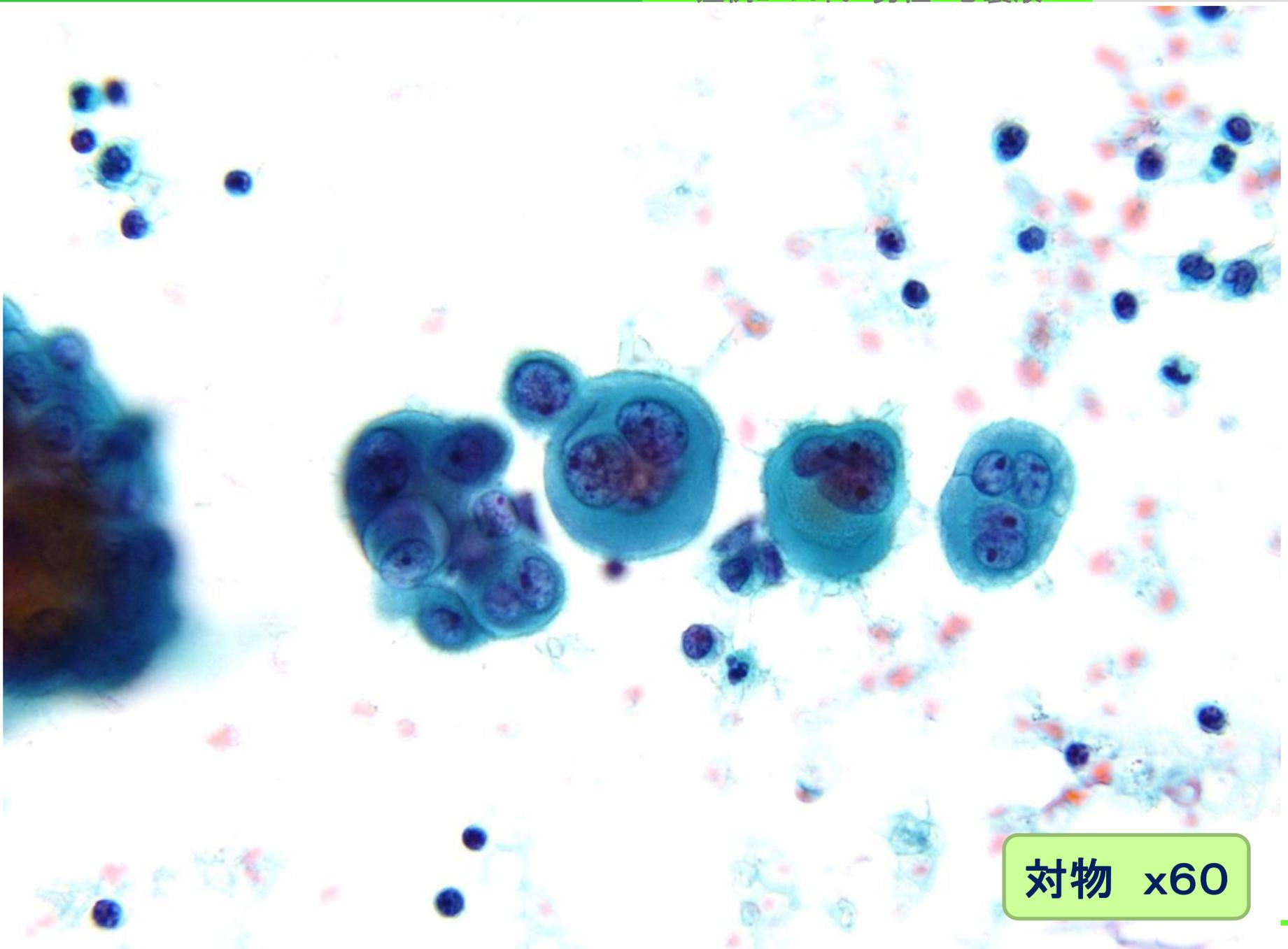

対物 x60

# 選択肢

1. 肺腺癌の転移
  2. 肺扁平上皮癌の転移
  3. 反応性中皮細胞
  4. 悪性中皮腫
  5. 結腸癌の転移
-

# 検討症例 2

80歳代 男性

胸水

直腸癌術後 臍腫瘍疑い



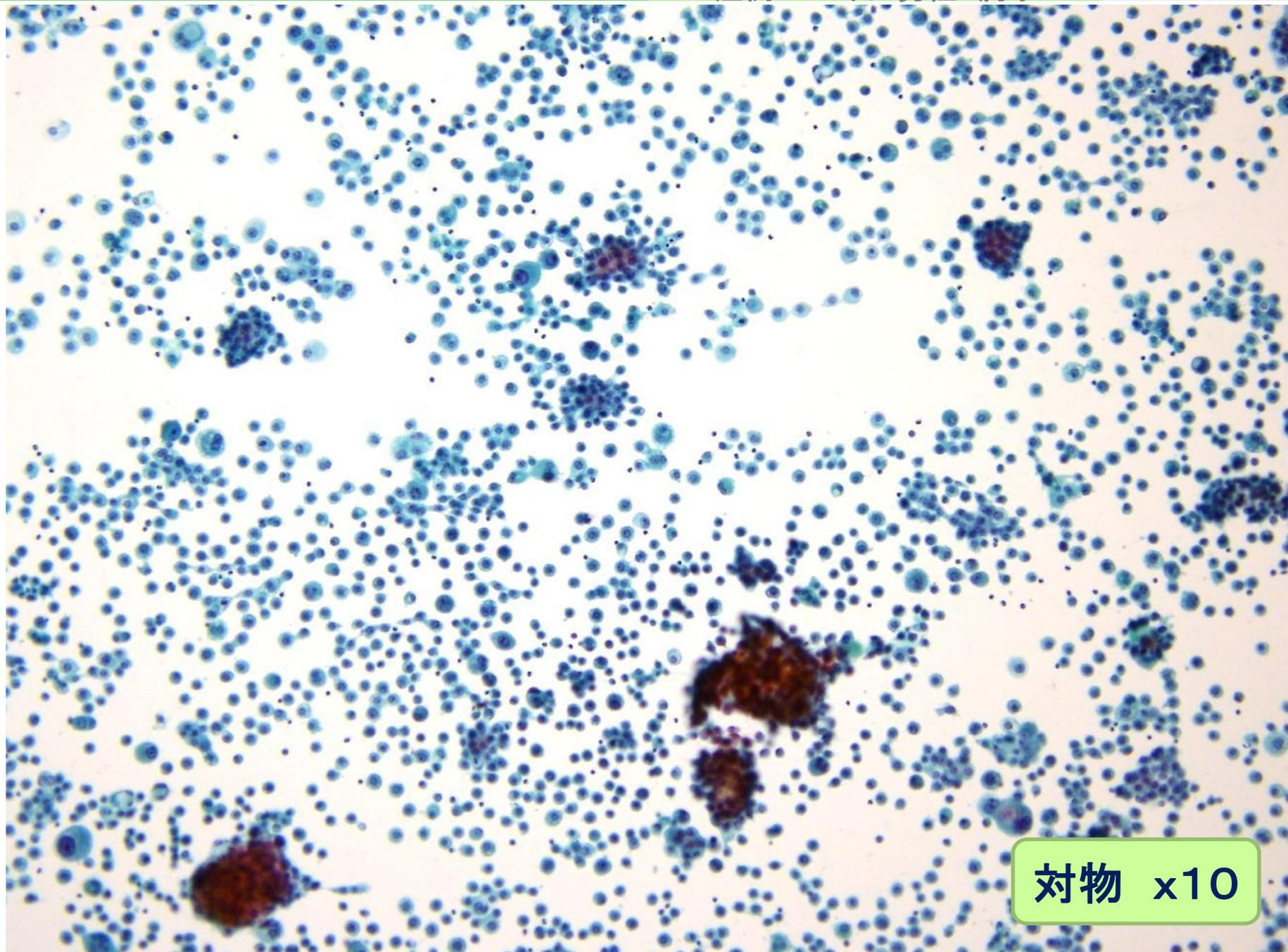

対物 x10



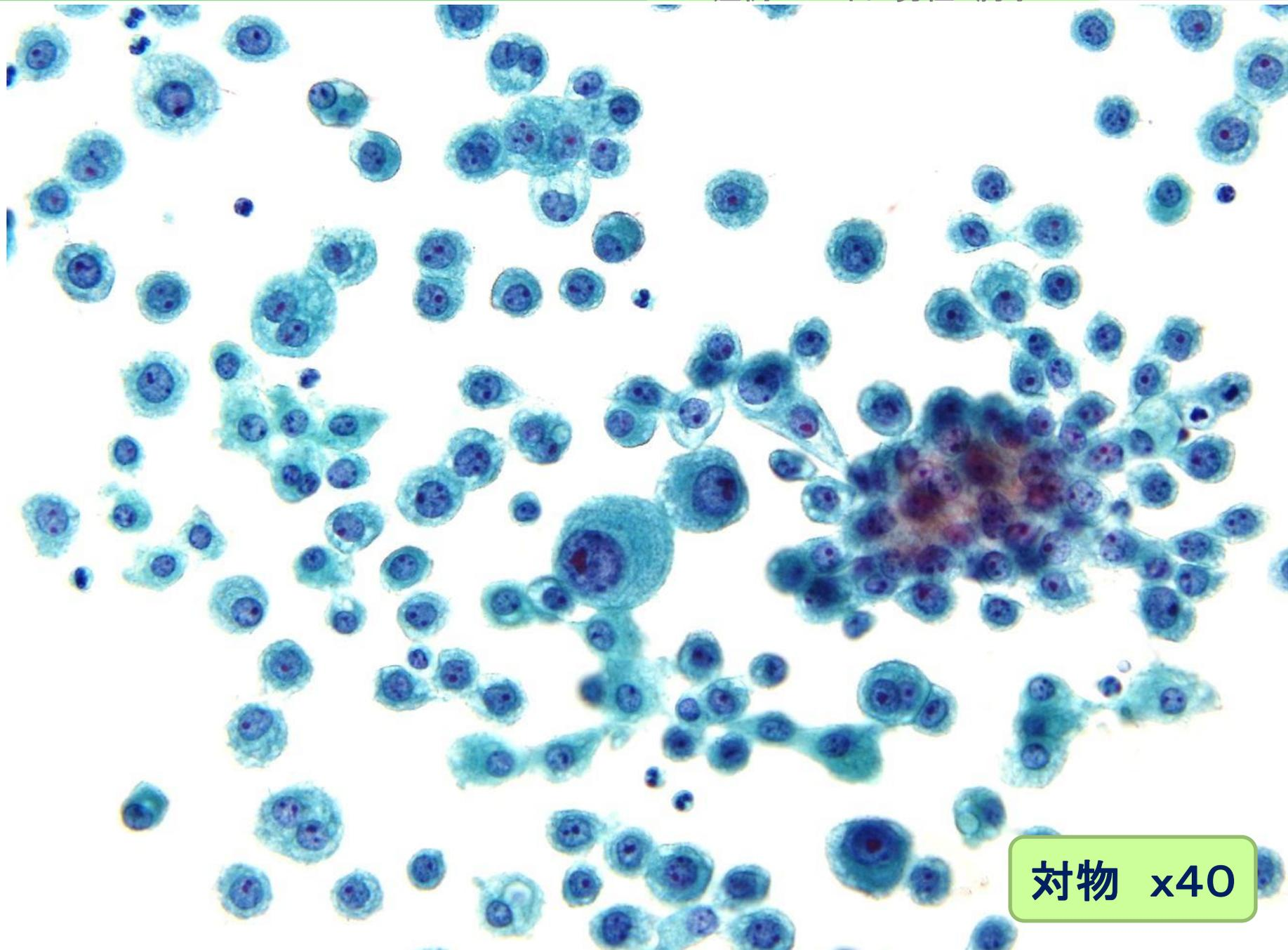

対物 x40



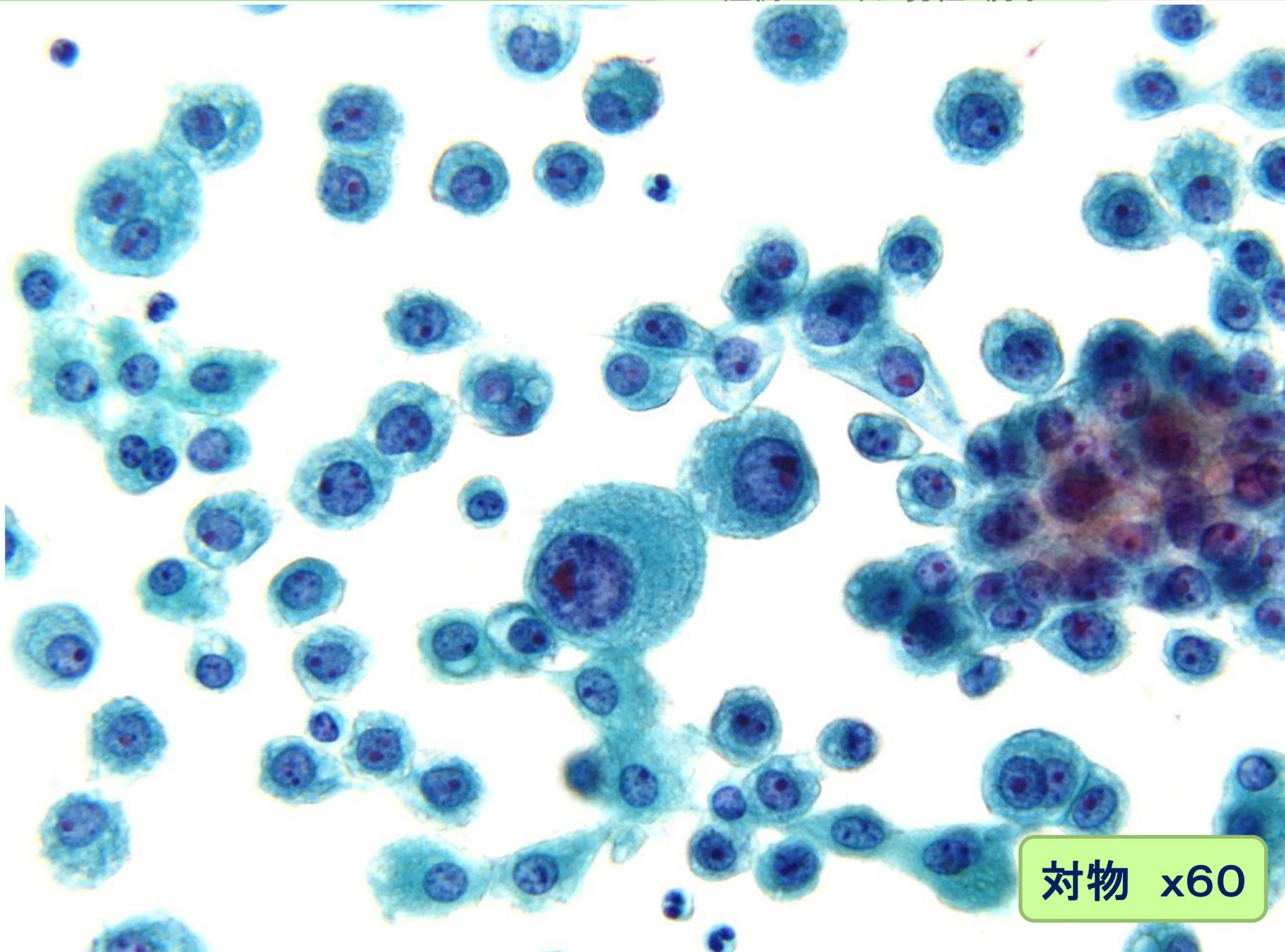

対物 x60



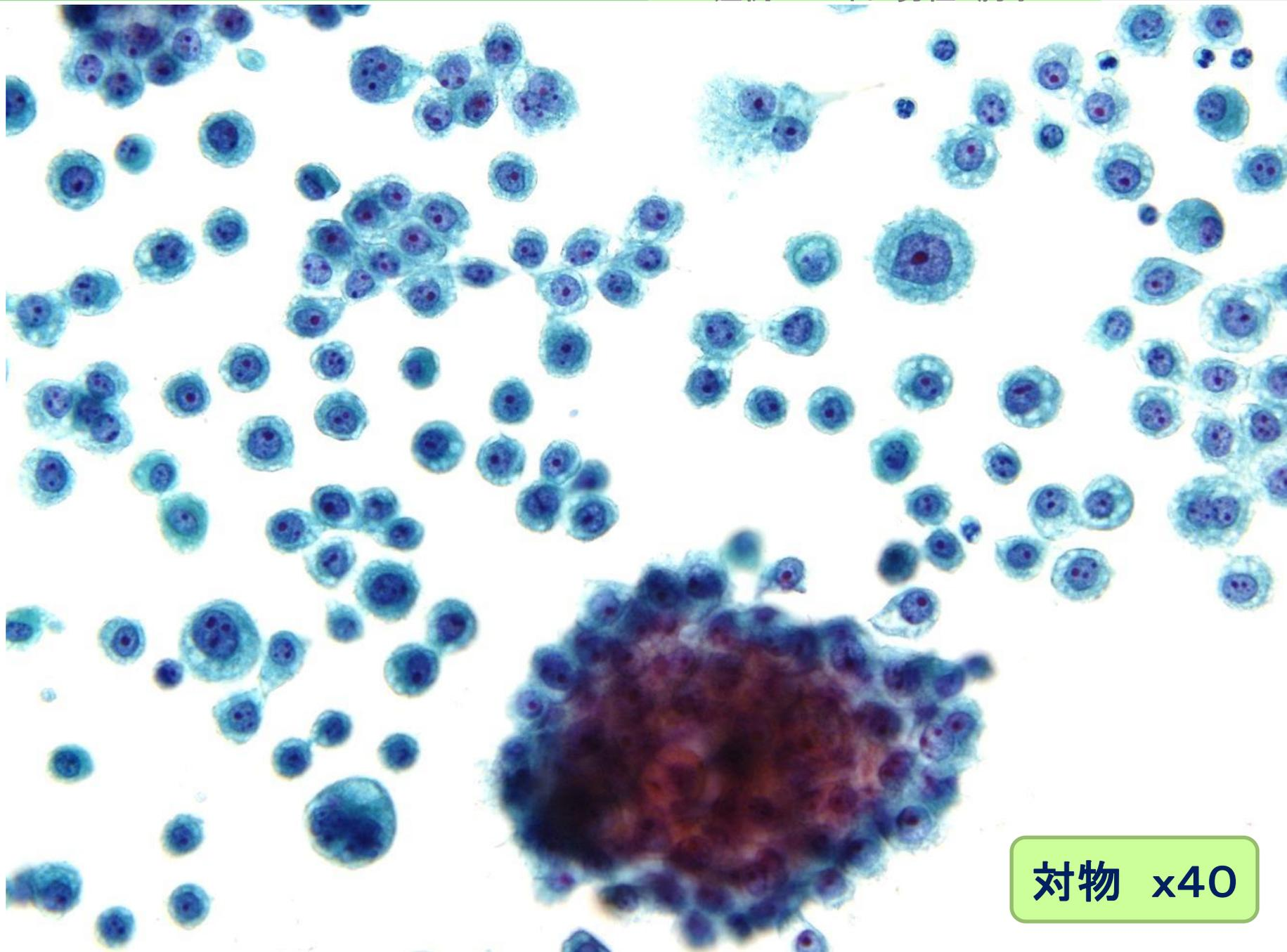

対物 x40



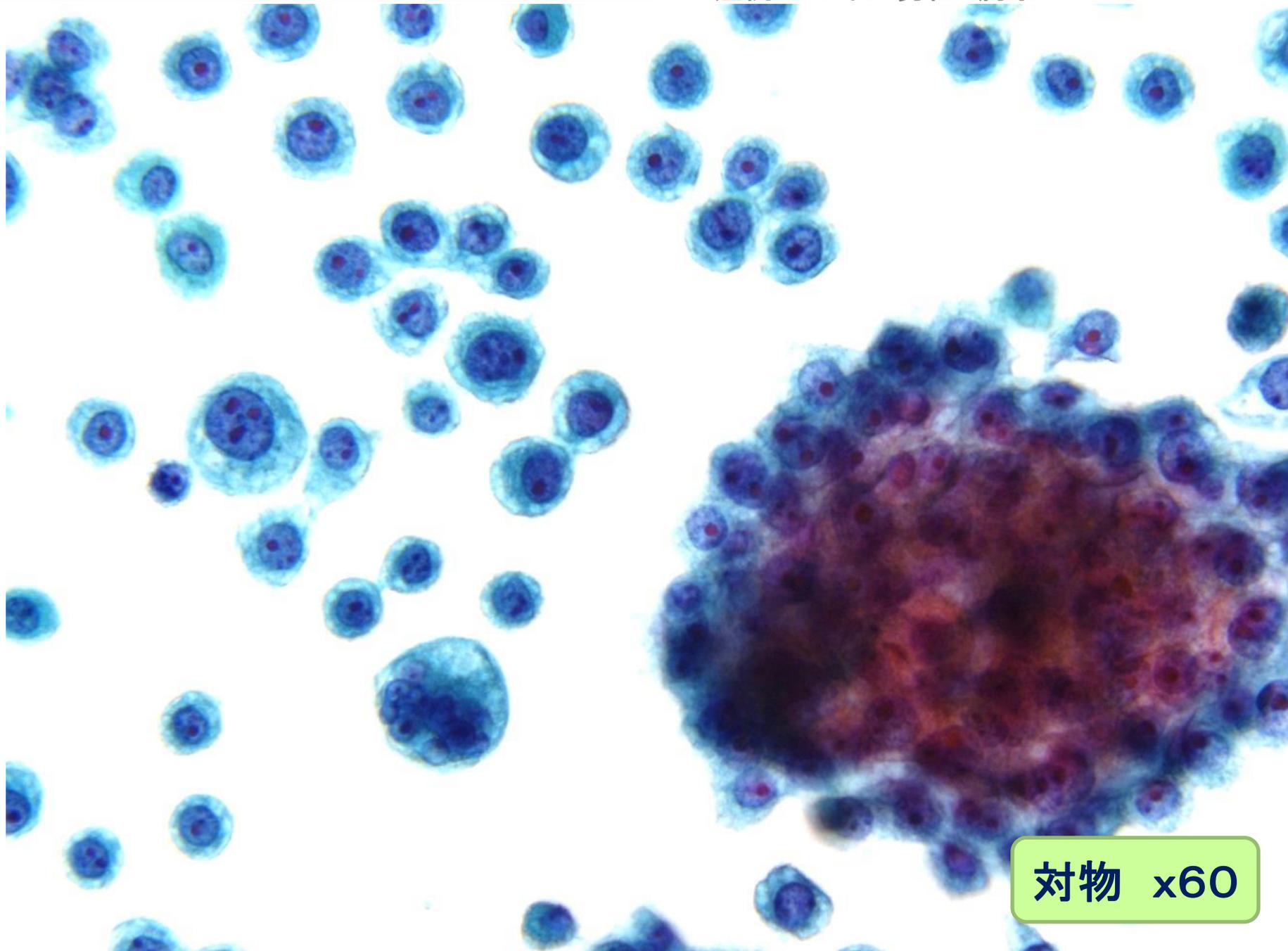

対物 x60

# 選択肢

1. 肺腺癌の転移
  2. 扁平上皮癌の転移
  3. 悪性リンパ腫
  4. 悪性中皮腫
  5. 組織球
-

# 検討症例 3

50歳代 女性

腹水

腹腔内腫瘍 卵巣癌疑い



対物 x10



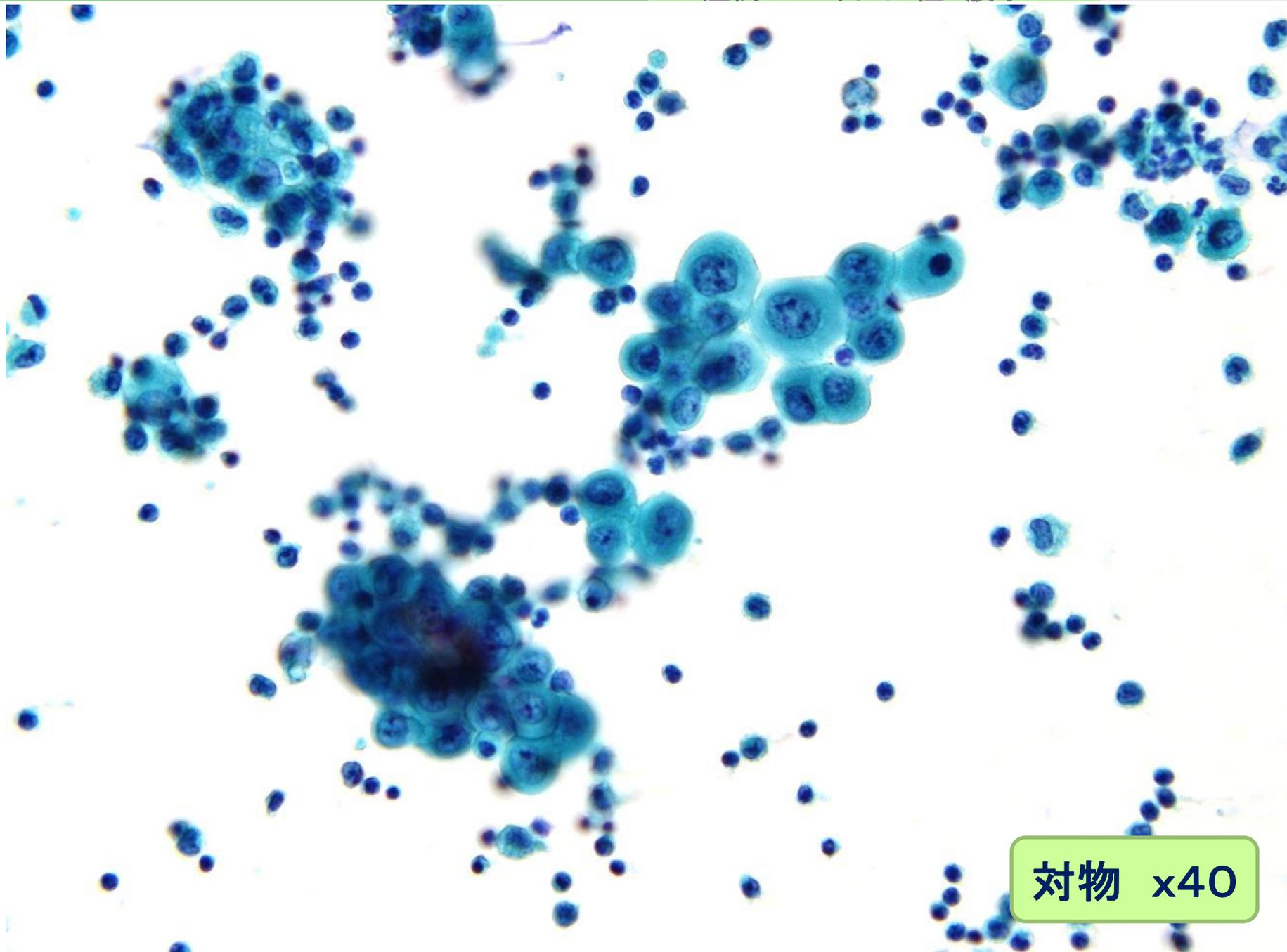

対物 x40



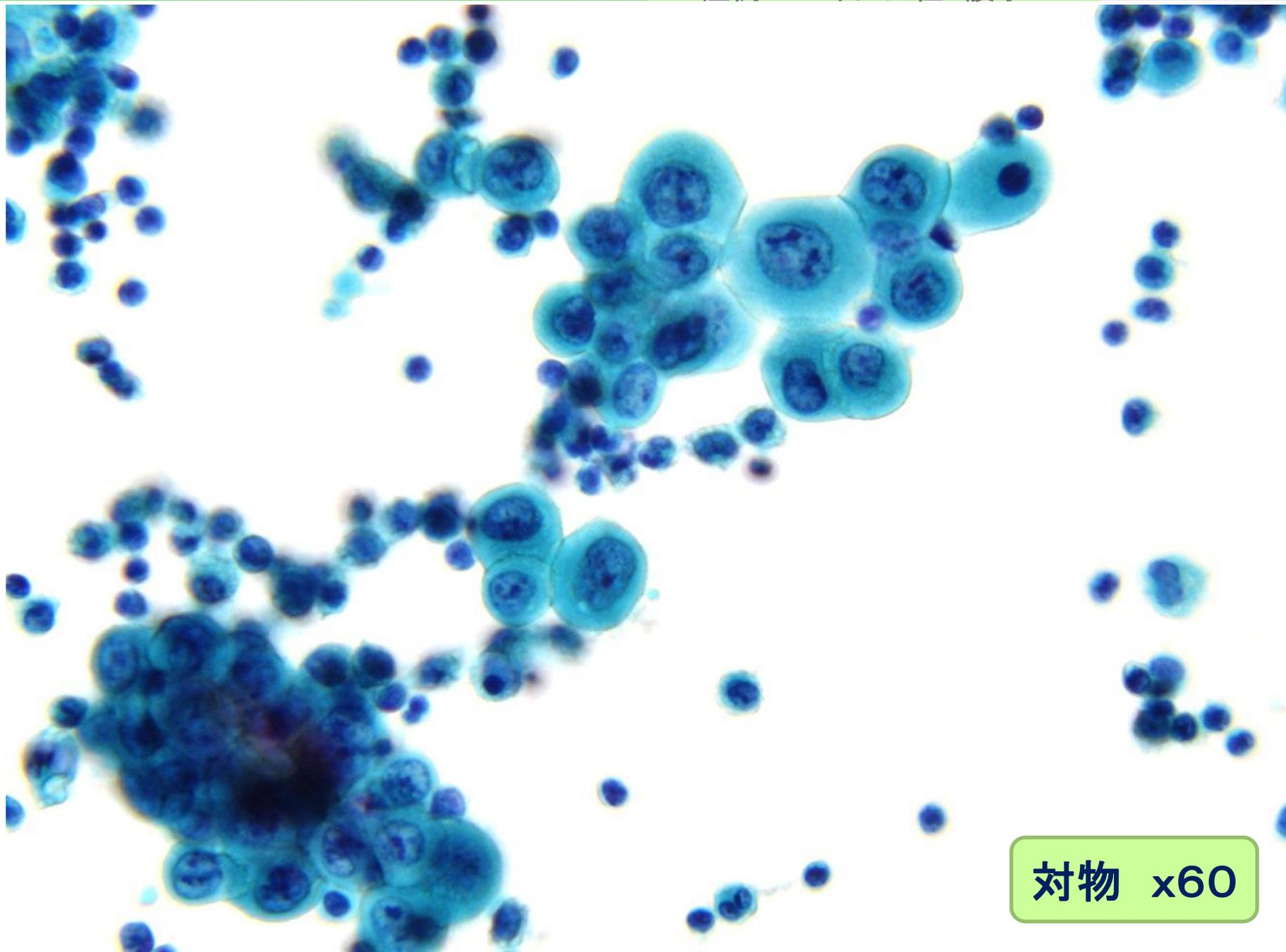

対物 x60



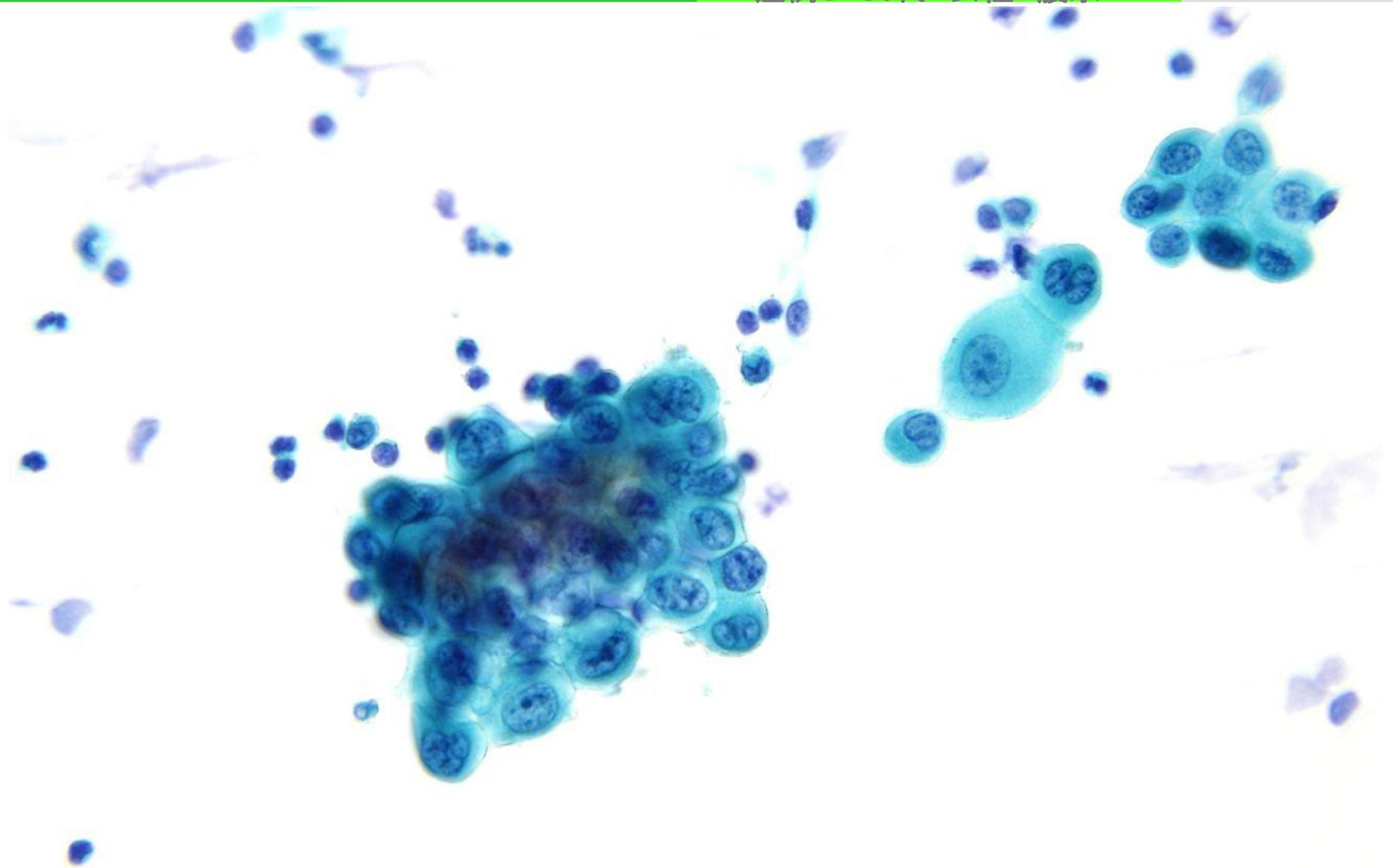

対物 x40



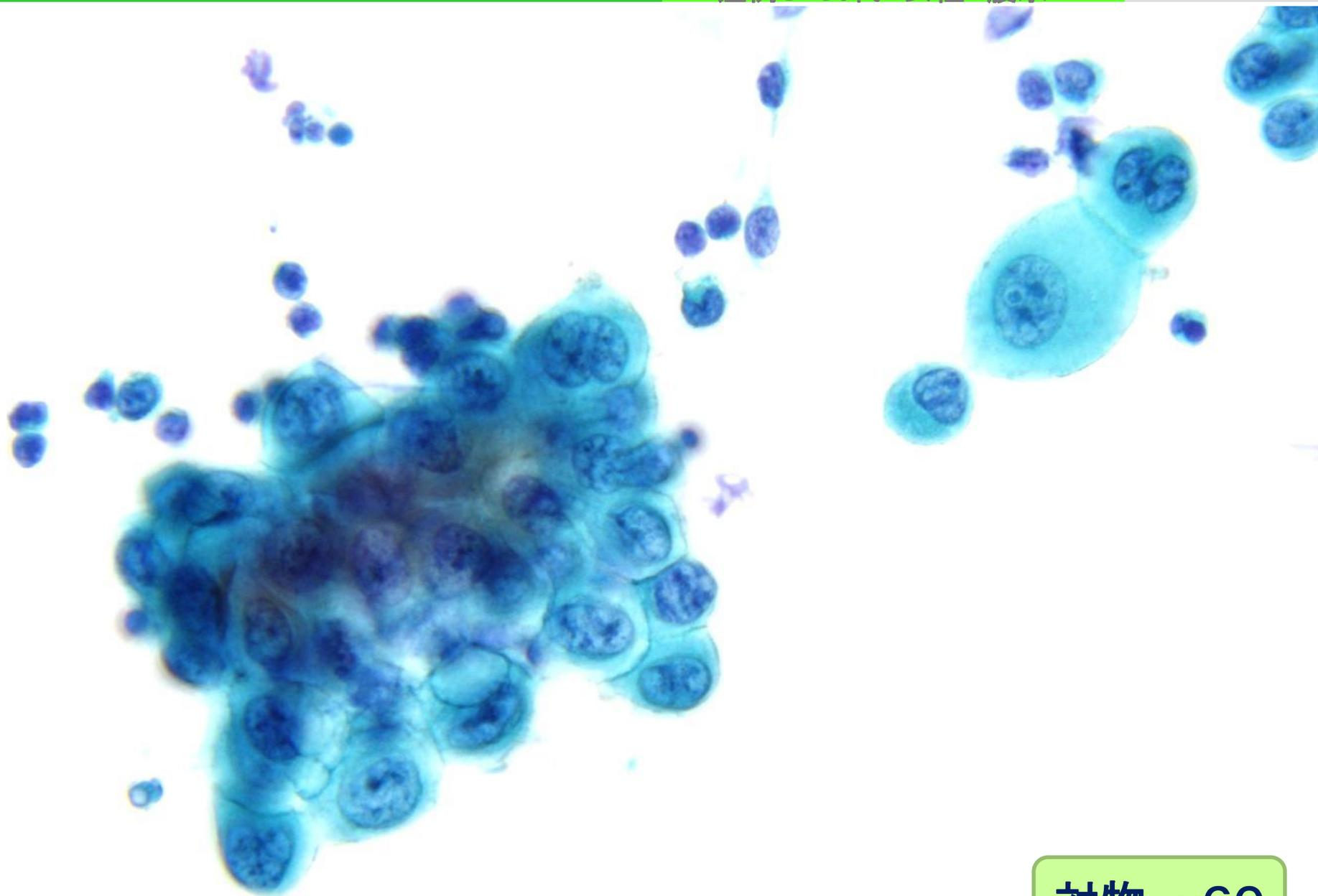

対物 x60

# 選択肢

1. 卵巣(漿液性)腺癌
2. 扁平上皮癌の転移
3. 反応性中皮細胞
4. 悪性中皮腫
5. 組織球