症例4

- 症 例：70代 女性
- 喫 煙 歴：20本/日
- 材 料：気管支擦過
- 臨床所見：左頸部痛，右肋骨痛で他院受診し，胸部レントゲンで右肺門部腫瘤影，胸部CTでも右肺門部及び縦隔に腫瘤を認め，肺癌やリンパ腫が疑われ当院受診。



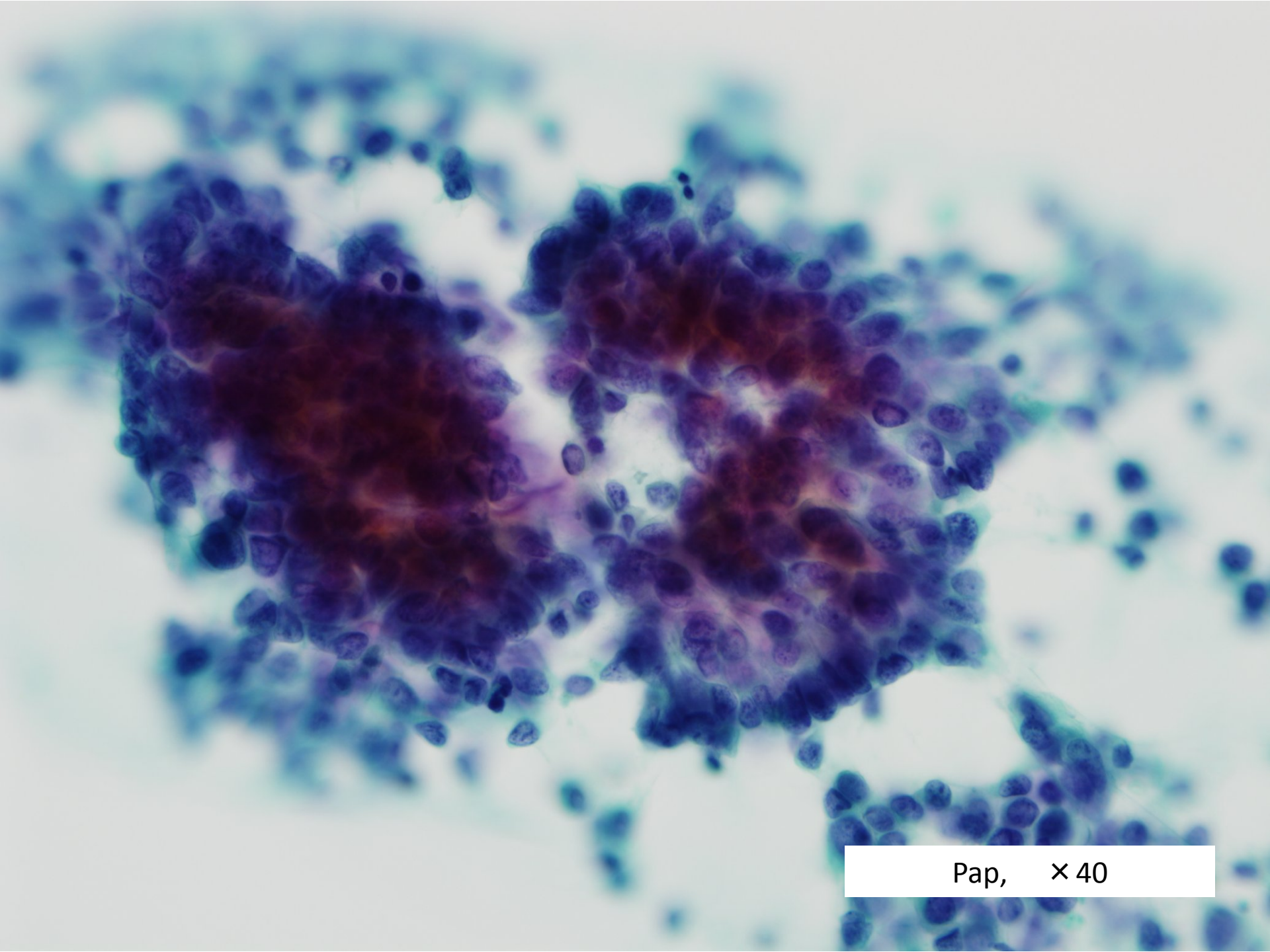

Pap, × 40



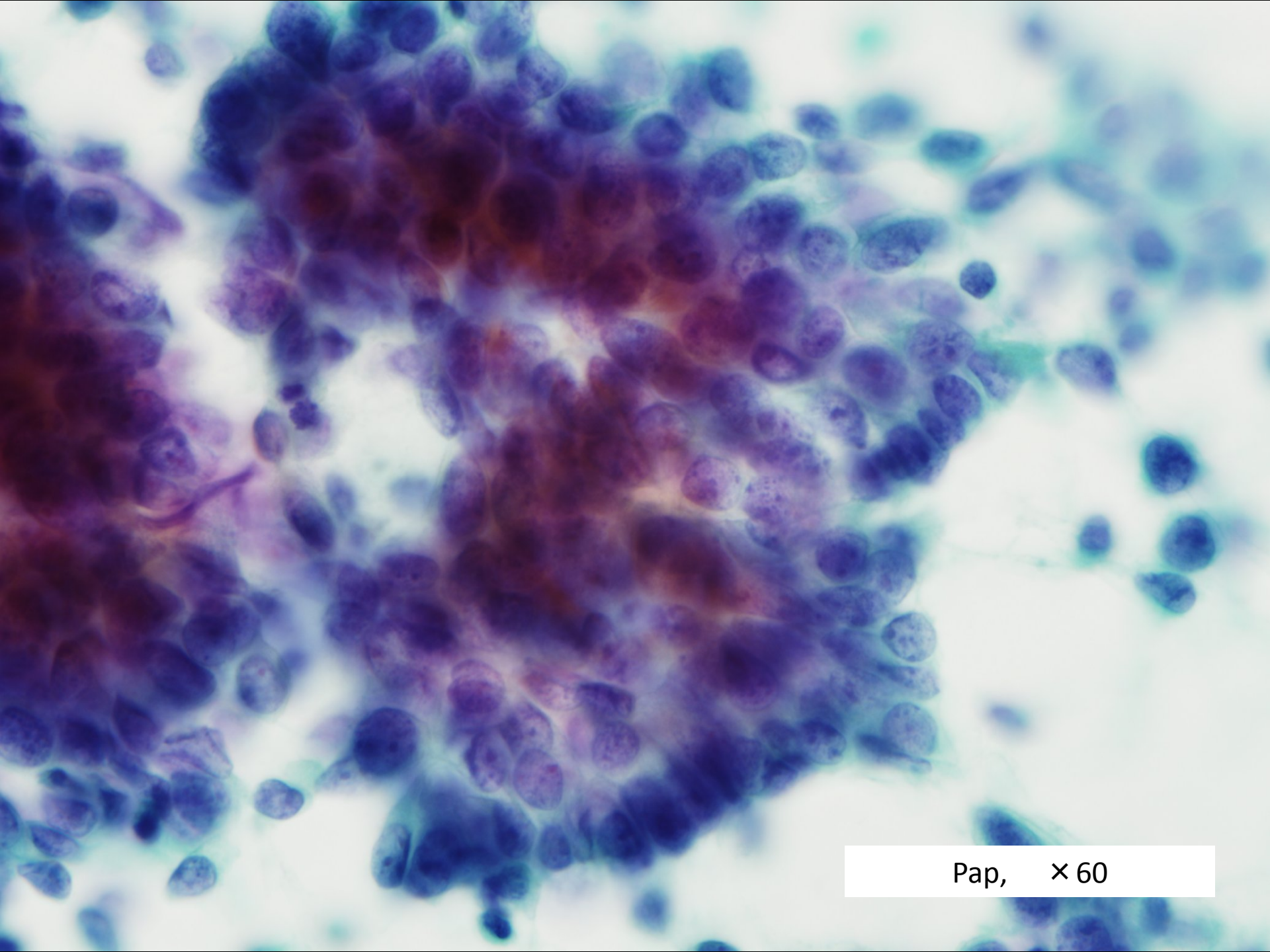

Pap, × 60



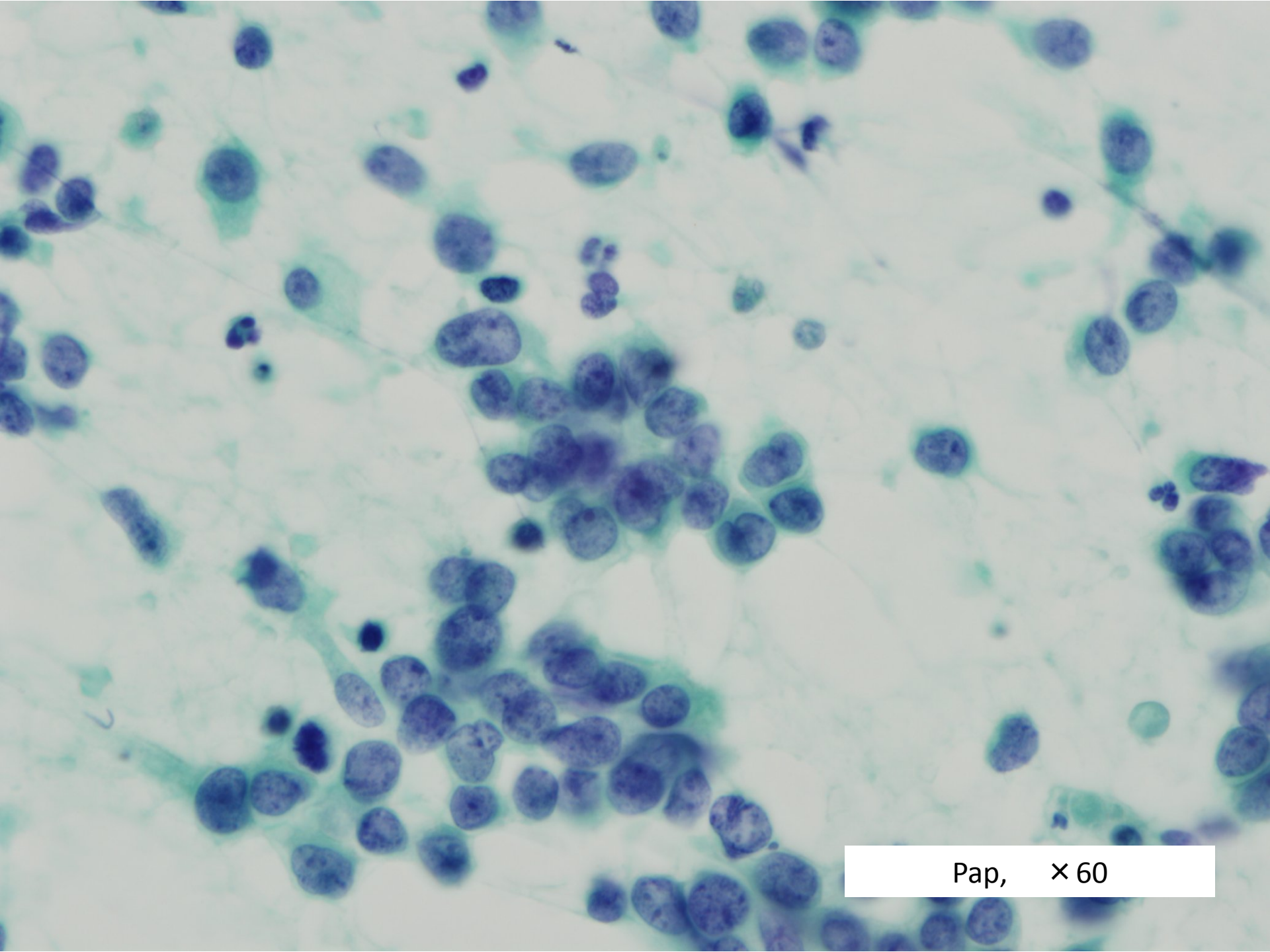

Pap, × 60



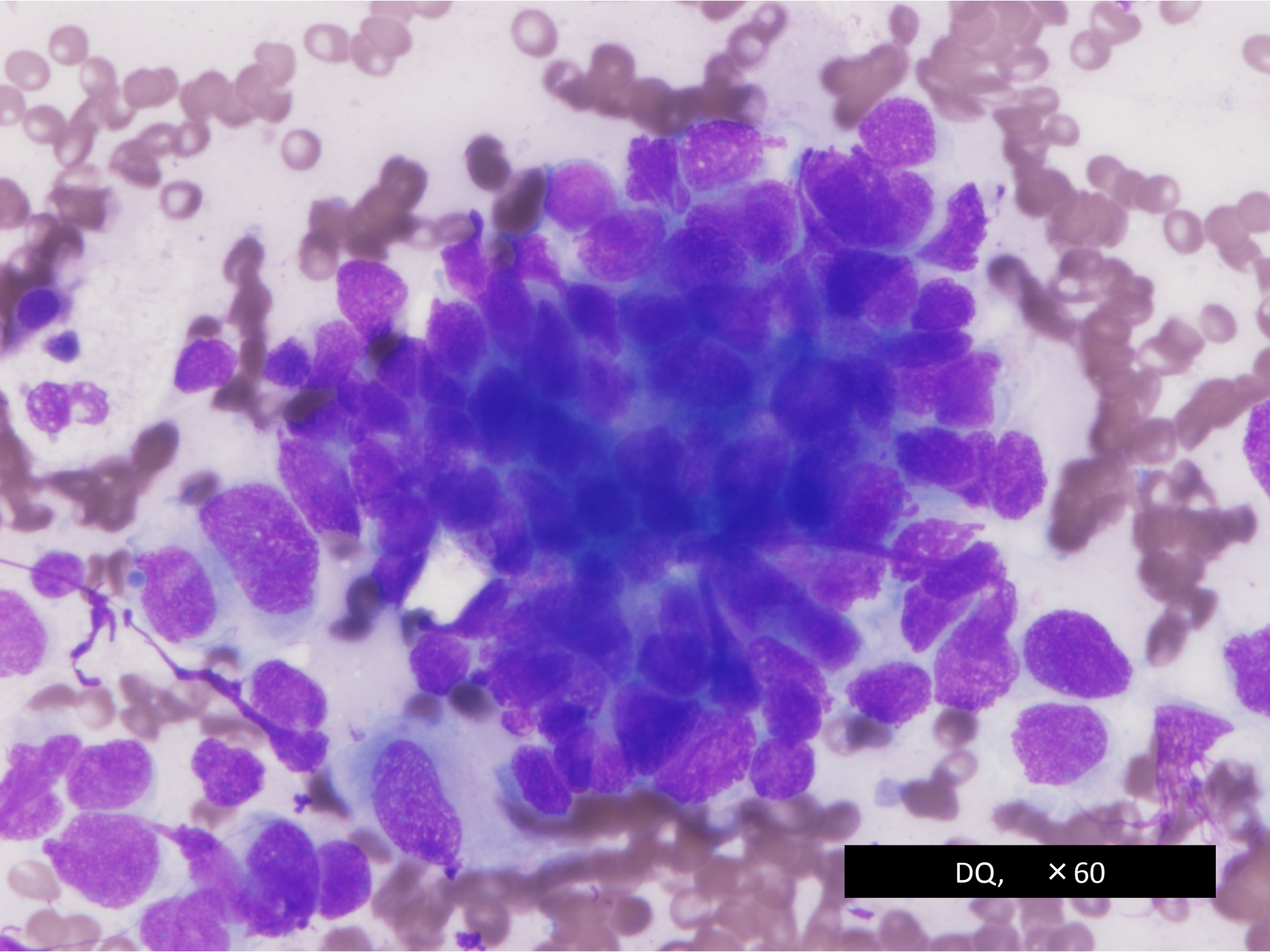

DQ, × 60



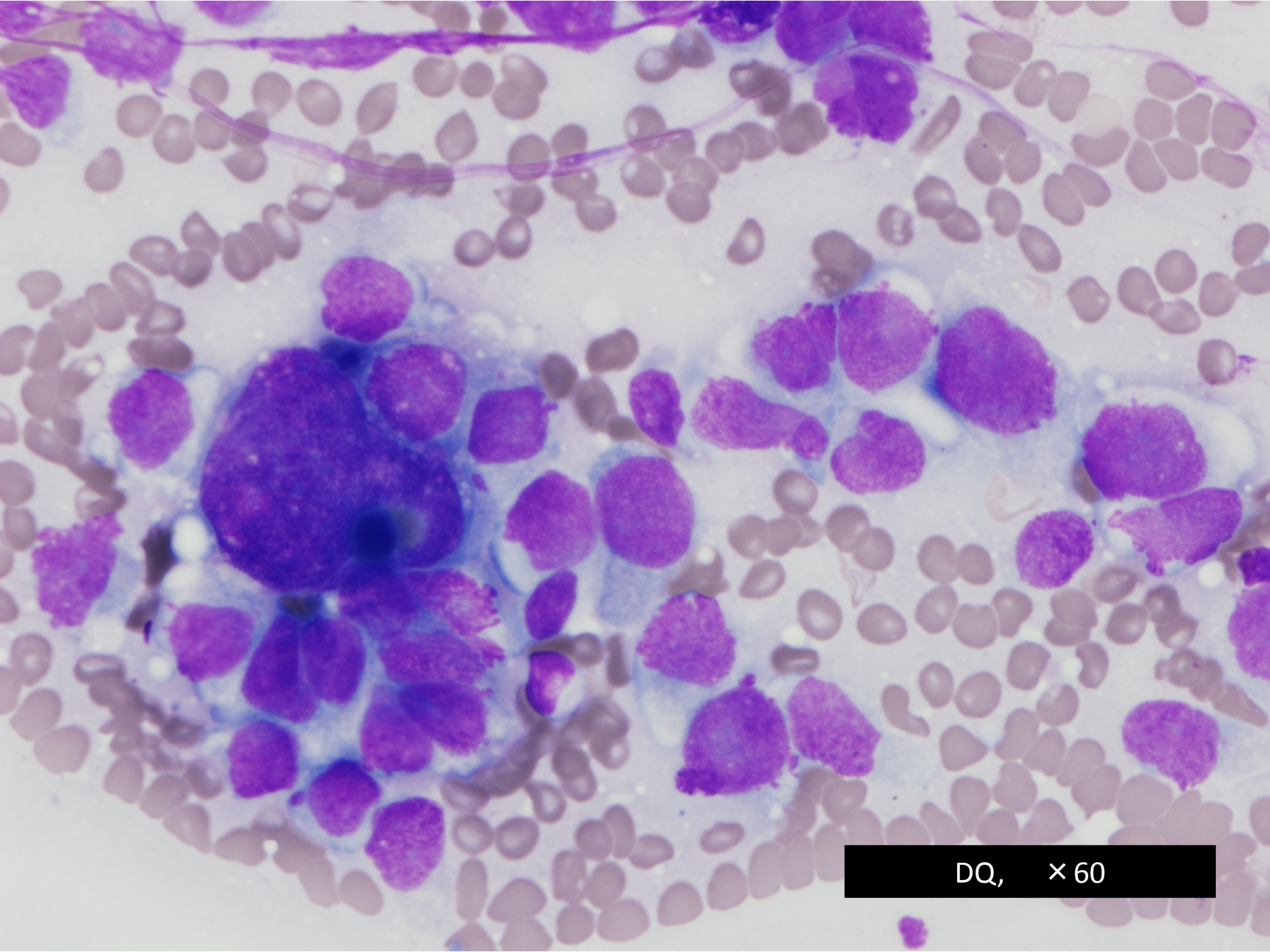

DQ, × 60