症例2

- 症 例：60代 男性
- 喫 煙 歴：20本/日
- 材 料：気管支擦過
- 臨床所見：他院にて糖尿病の為通院中，感冒症状があり，胸部レントゲンで左肺門部腫瘍影を認め，精査目的で当院受診。



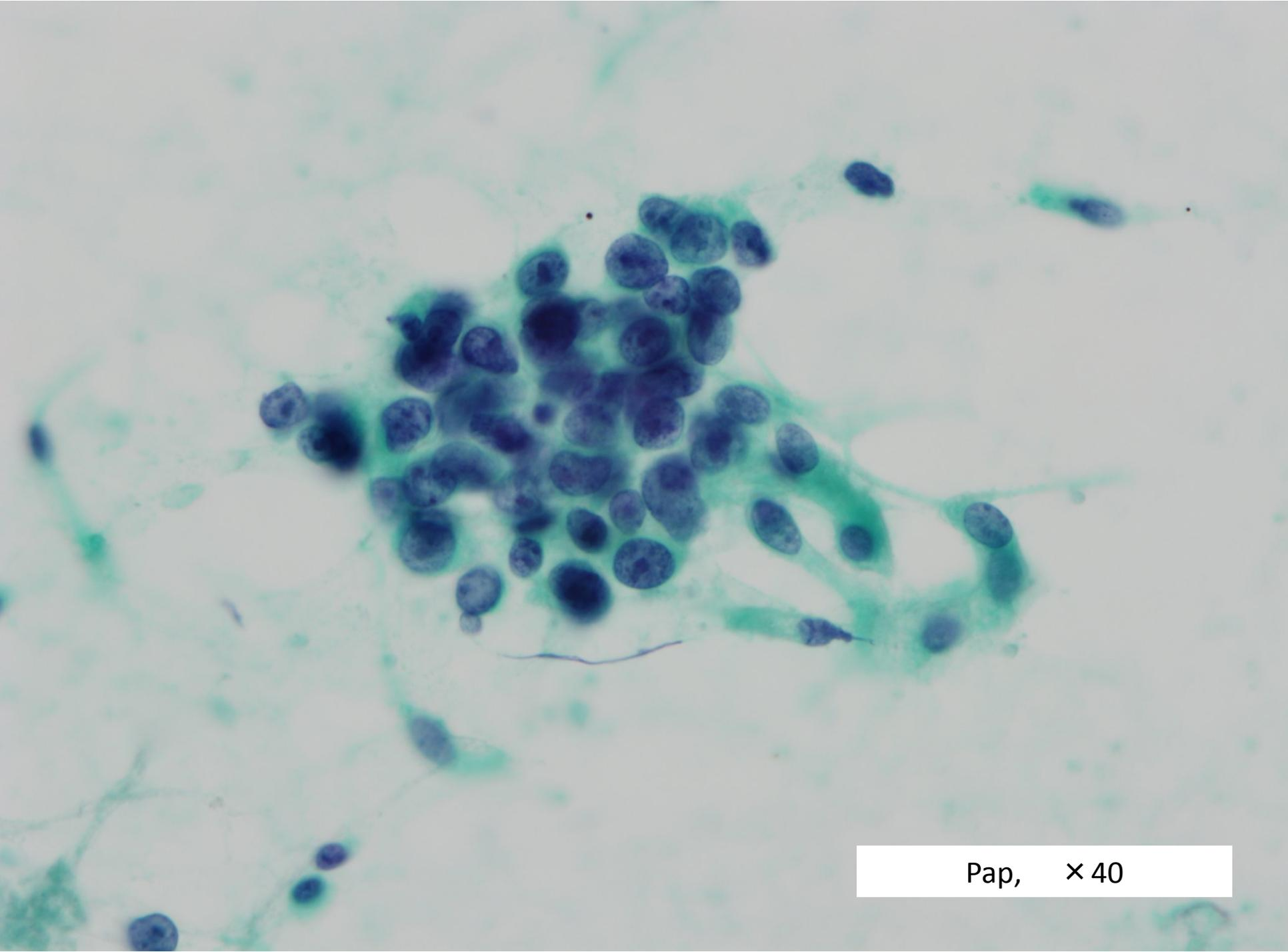

Pap, × 40



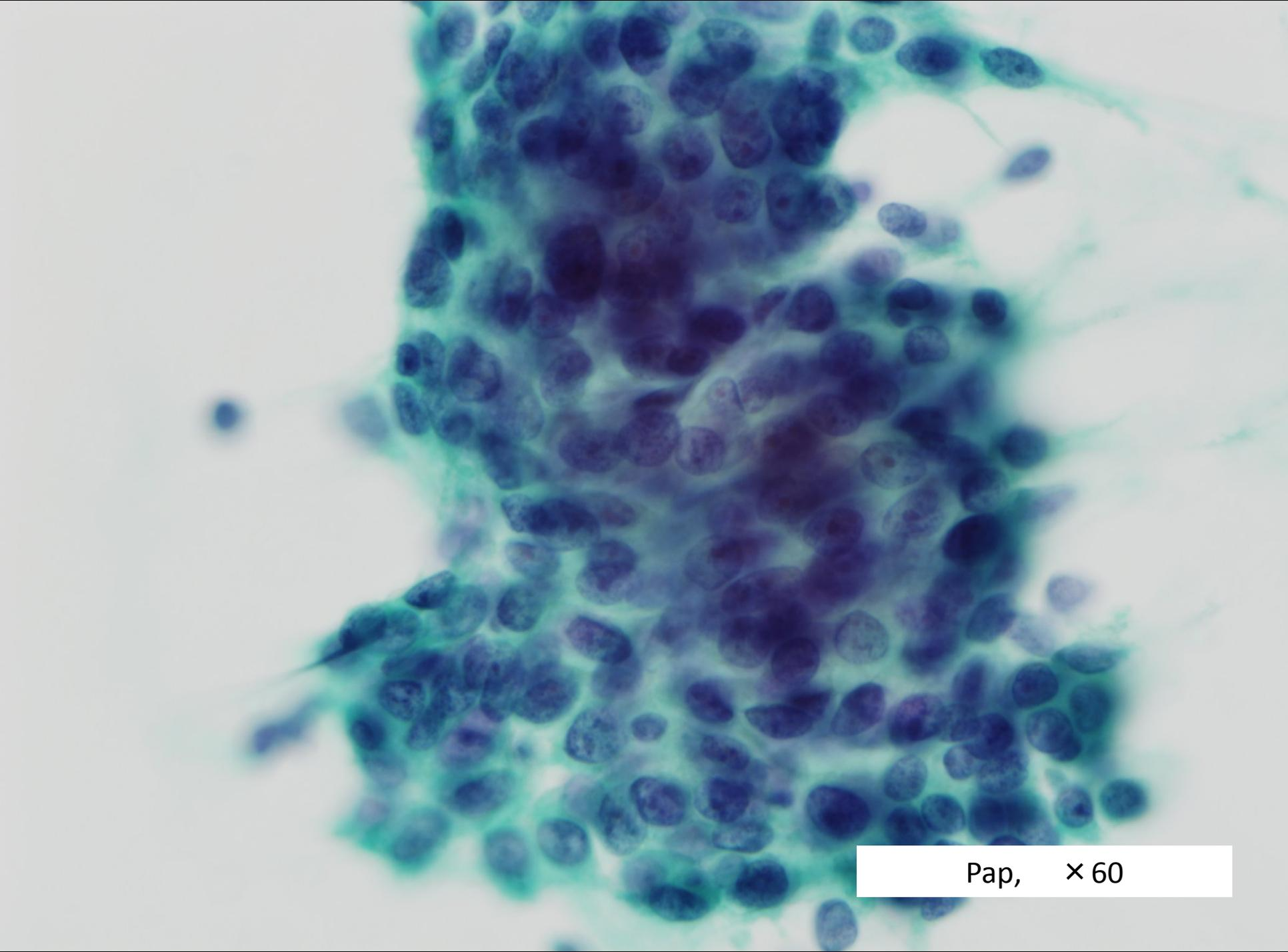

Pap, × 60



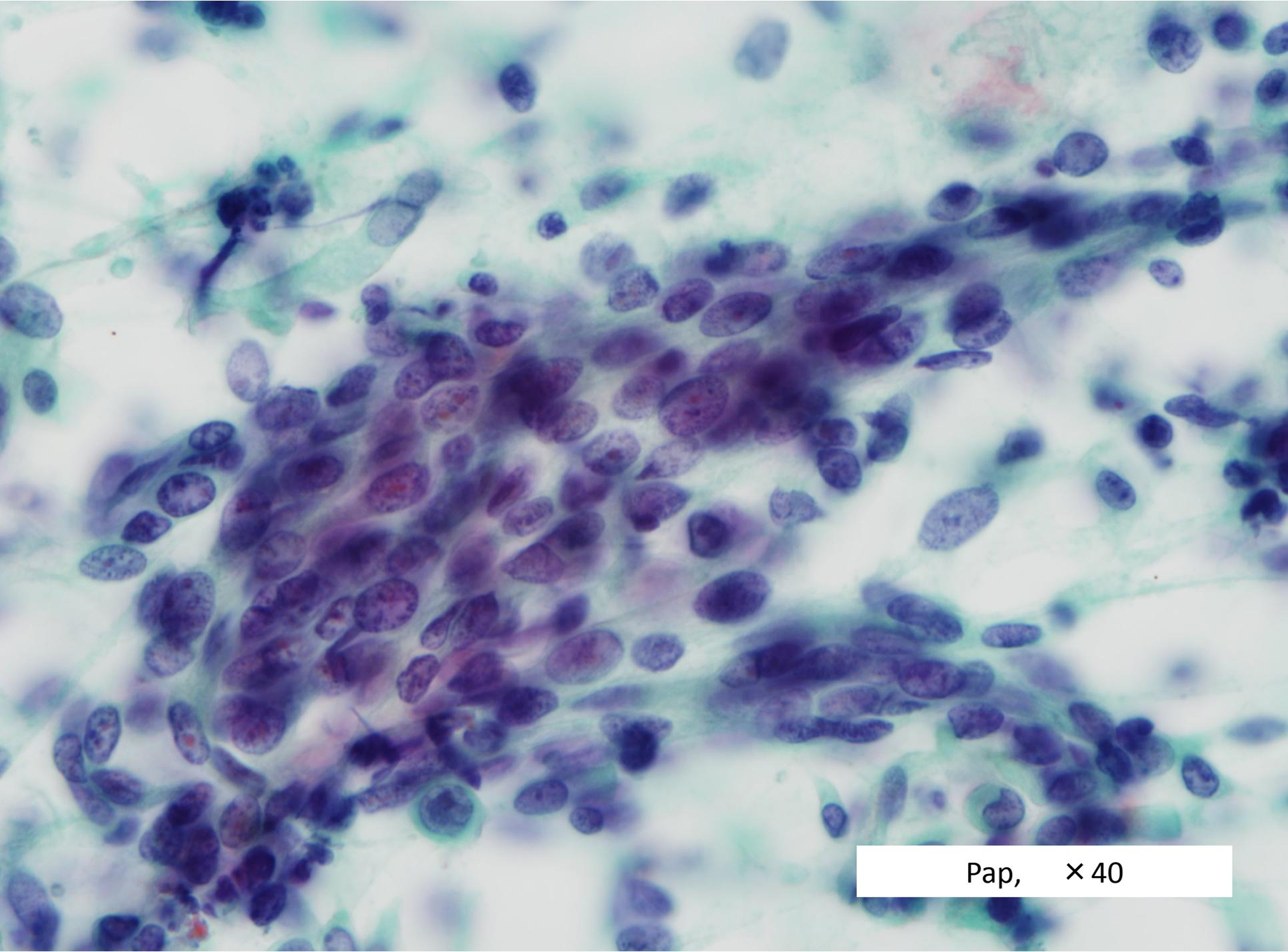

Pap, × 40



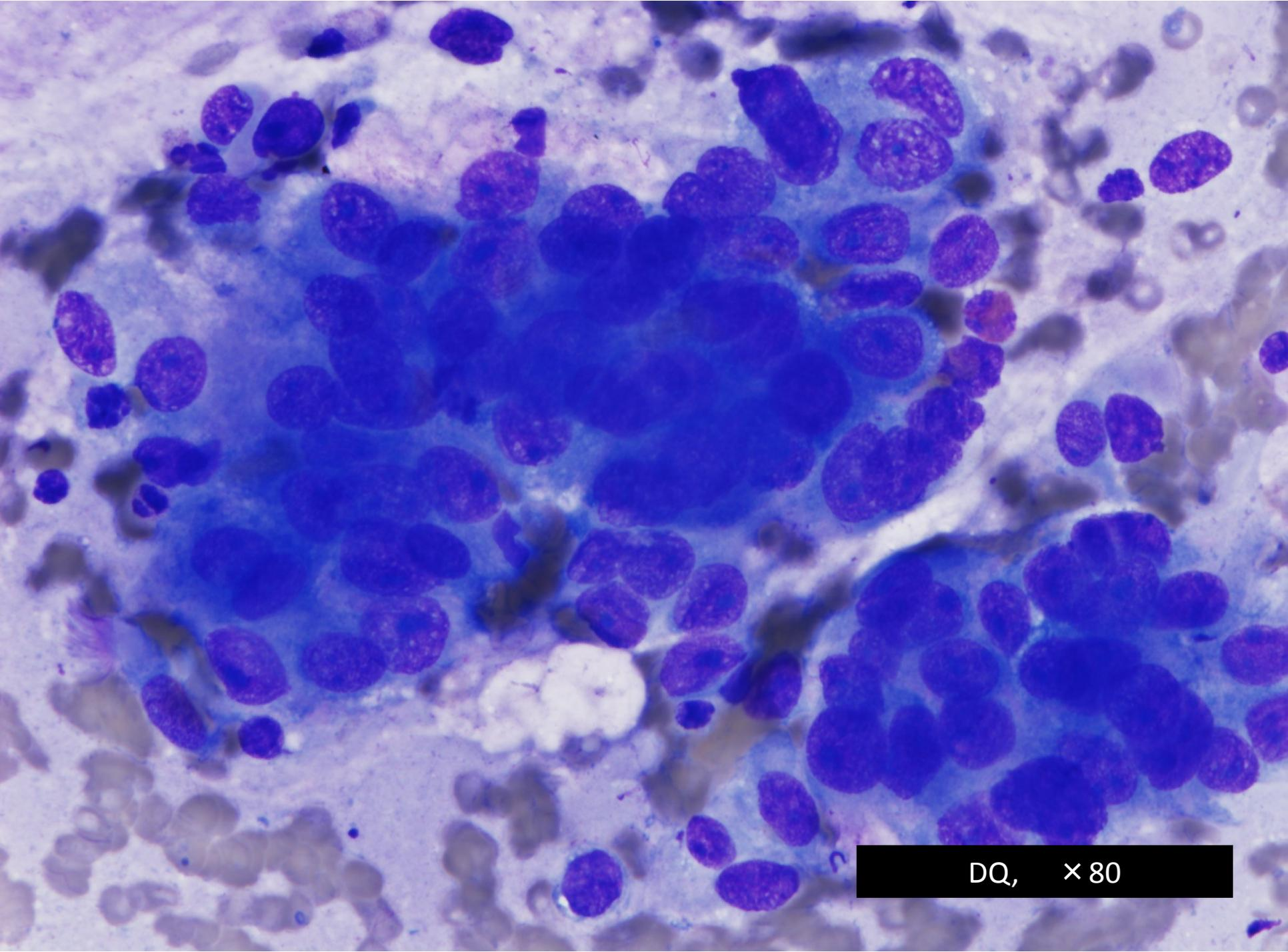

DQ, x 80