症例：60歳代 男性

現病歴：他院にて、関節リウマチのfollow中、CT検査で左頸部および腹部大動脈周囲のリンパ節腫脹を指摘され当院に紹介となった。

材料：リンパ節捺印標本



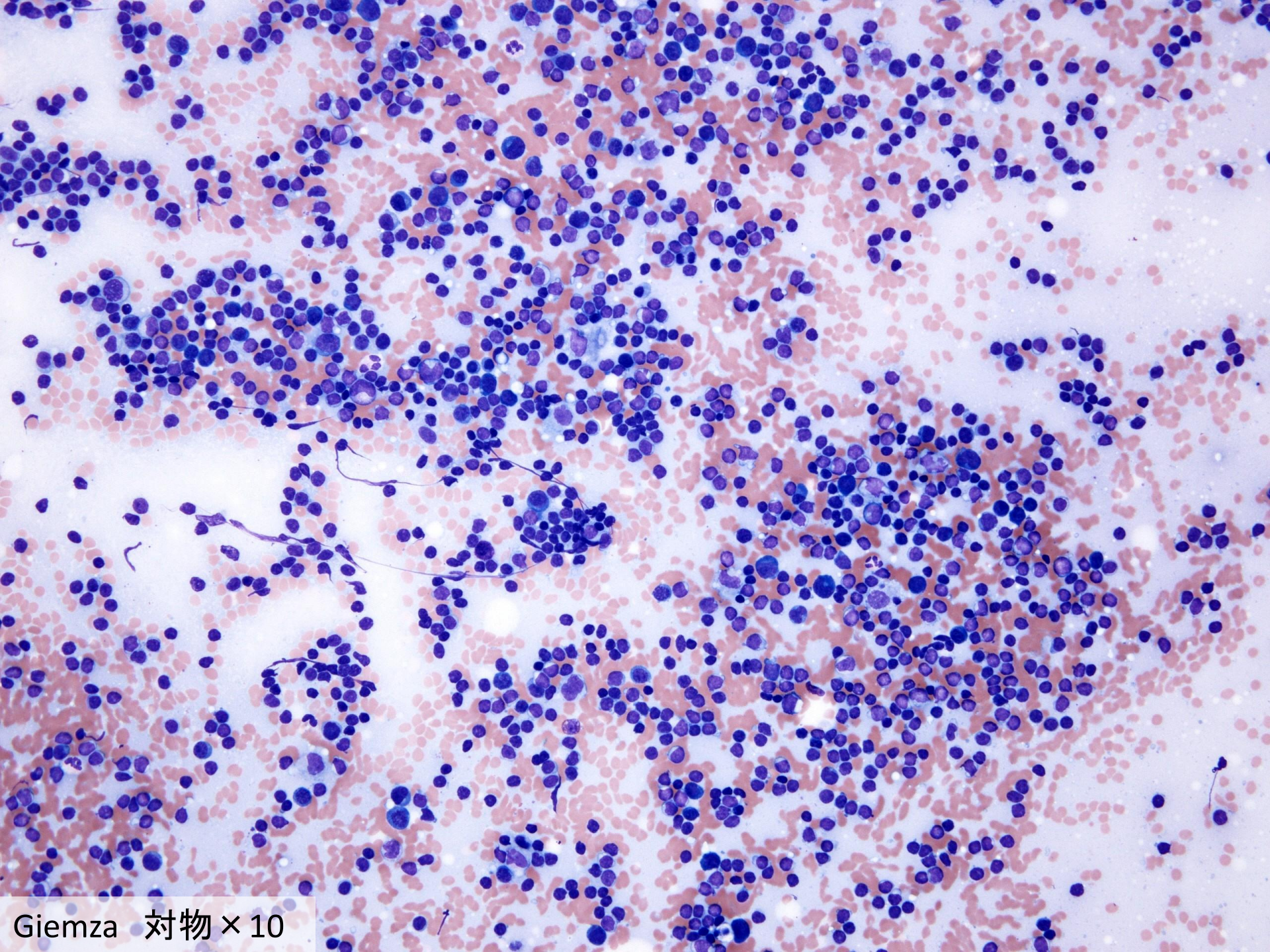

Giemza 対物×10



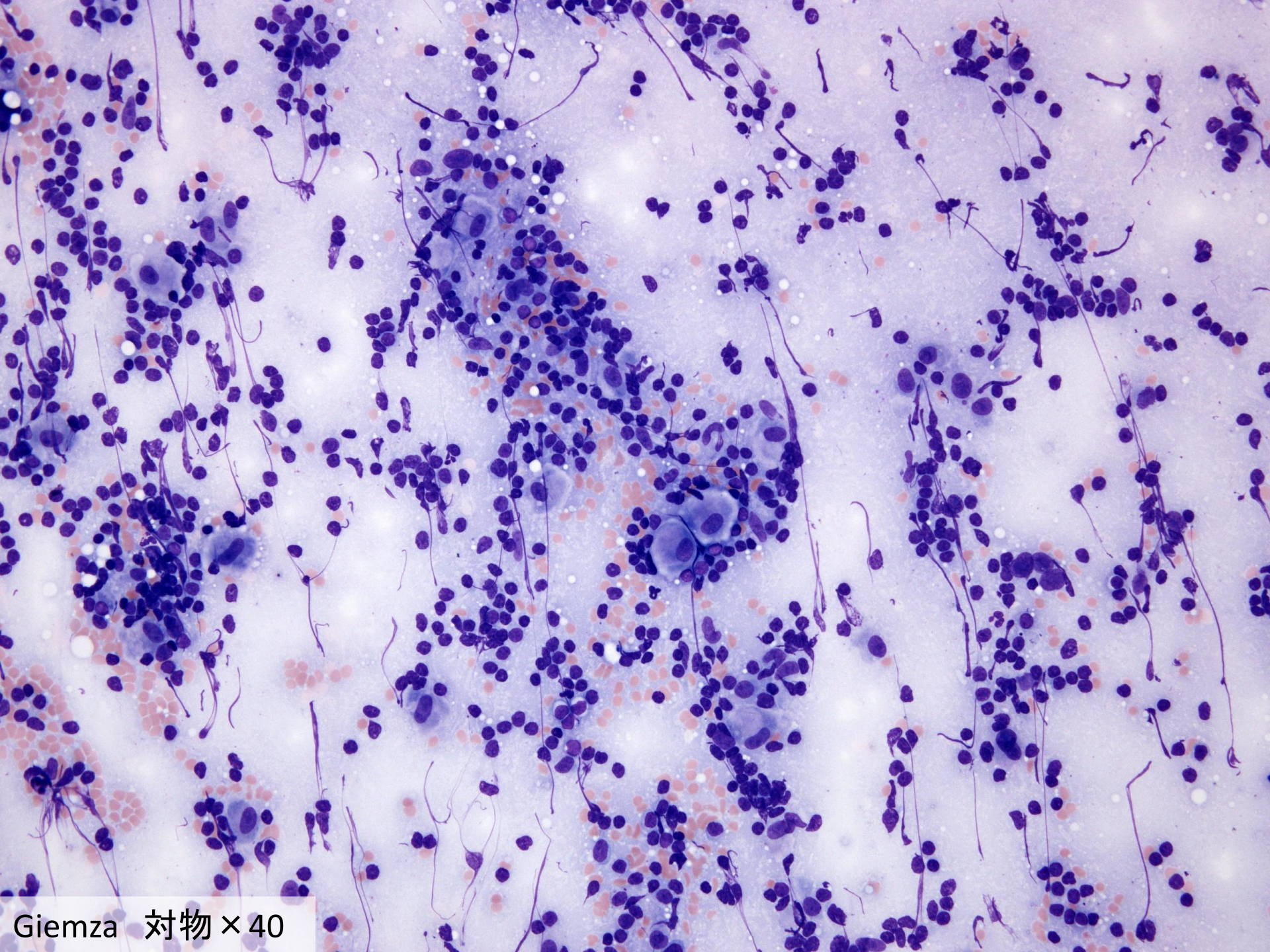

Giemza 対物×40



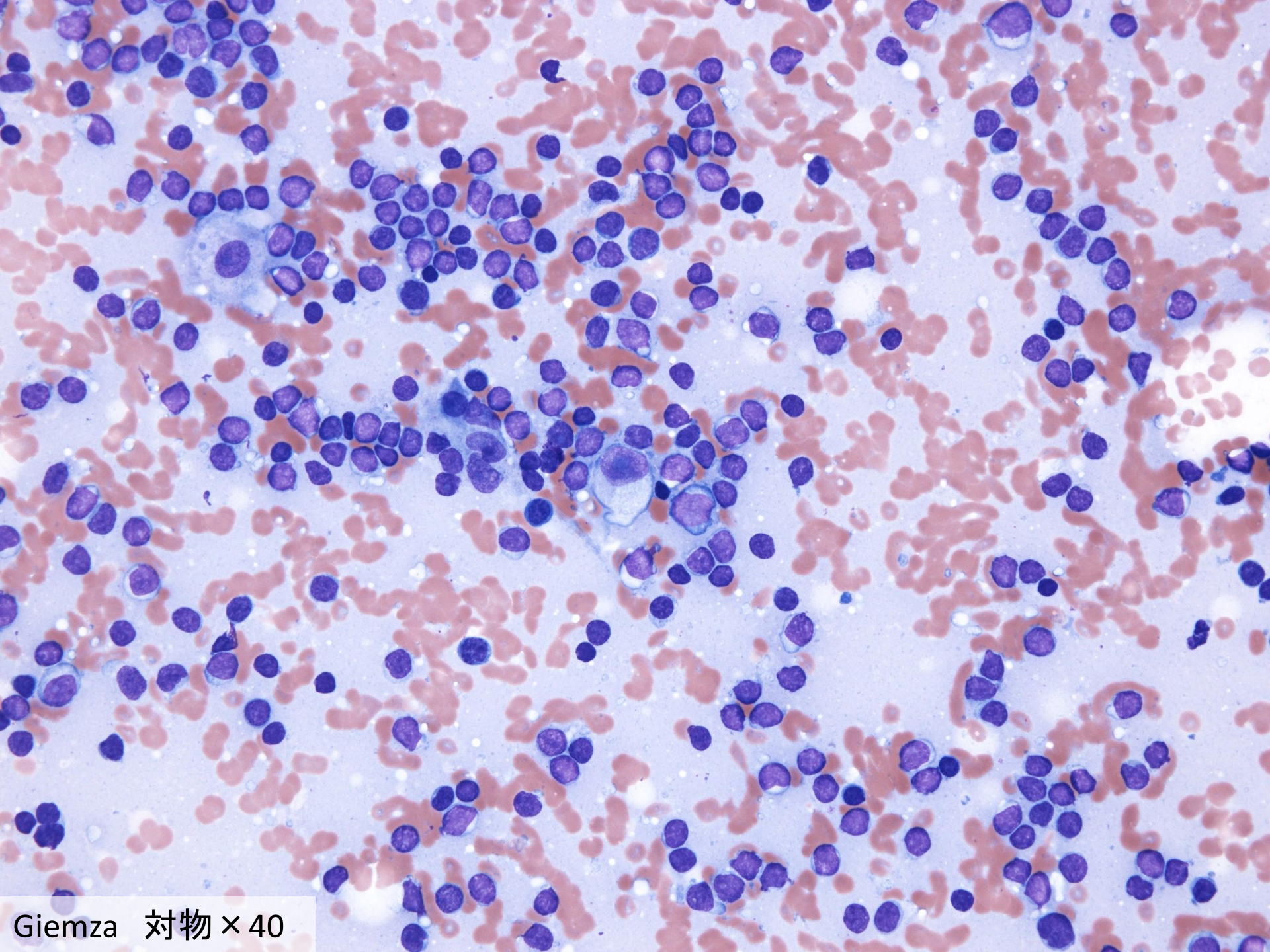

Giemza 対物×40



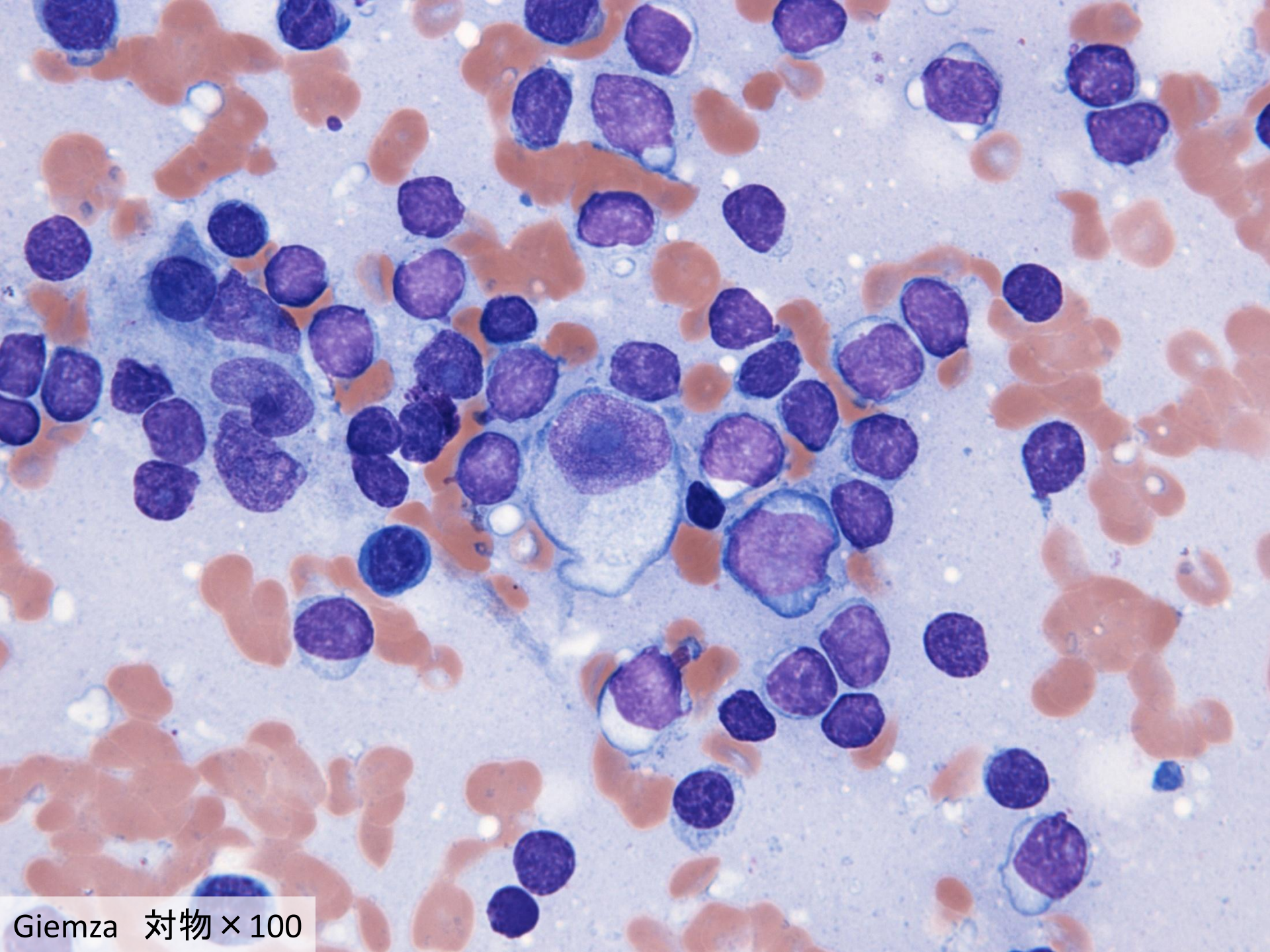

Giemza 対物×100



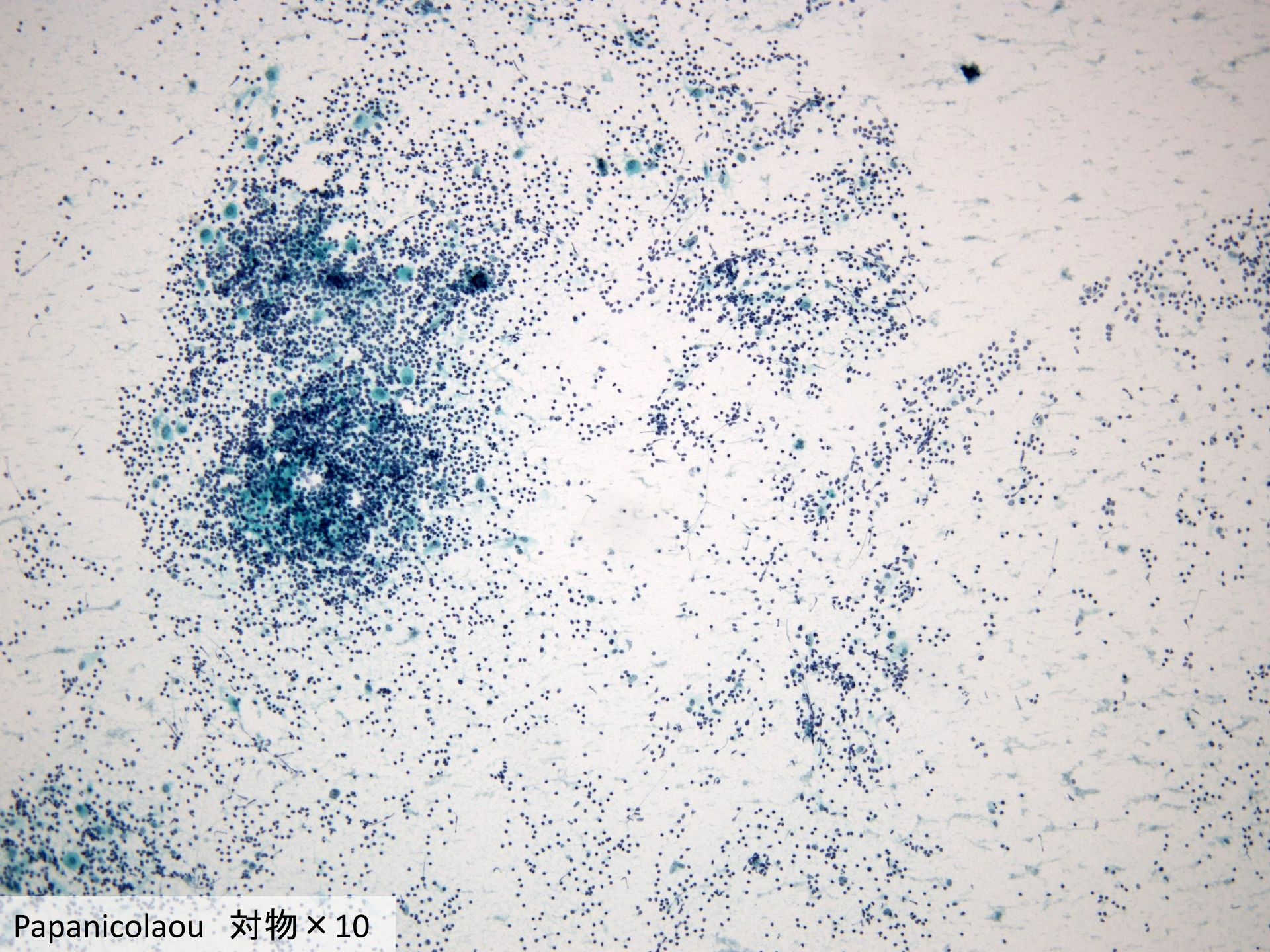

Papanicolaou 対物×10



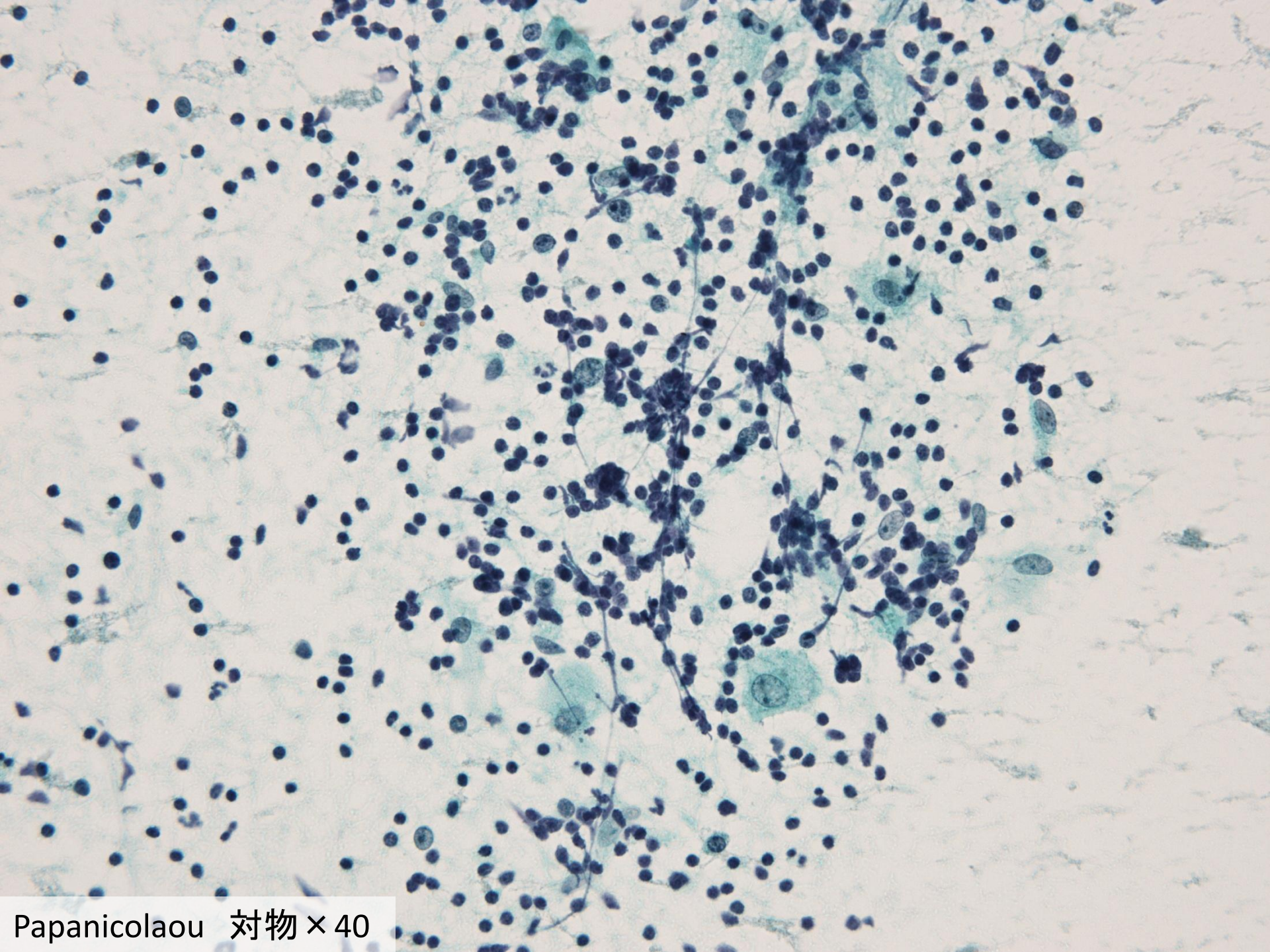

Papanicolaou 対物 × 40



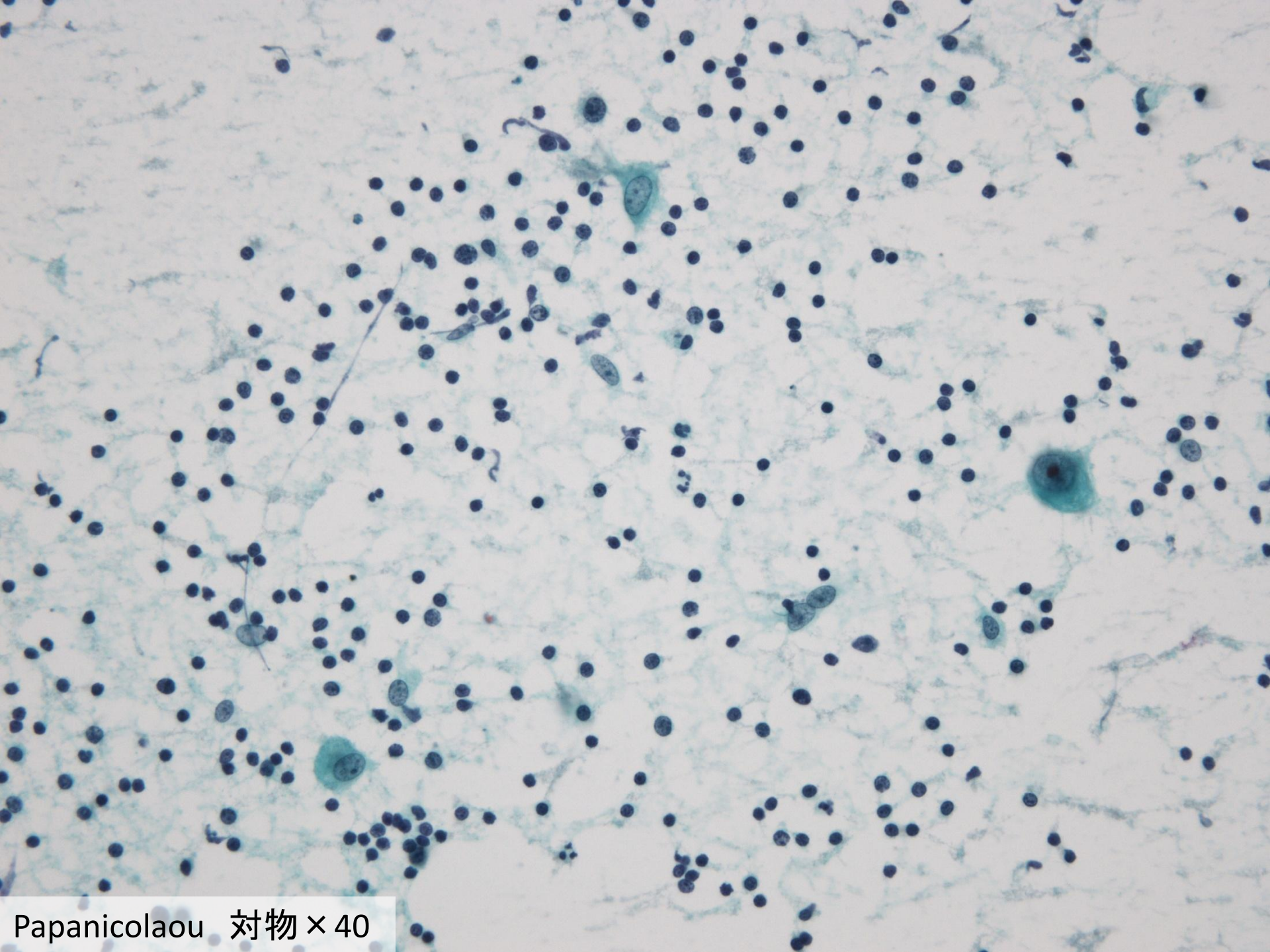

Papanicolaou 対物 × 40



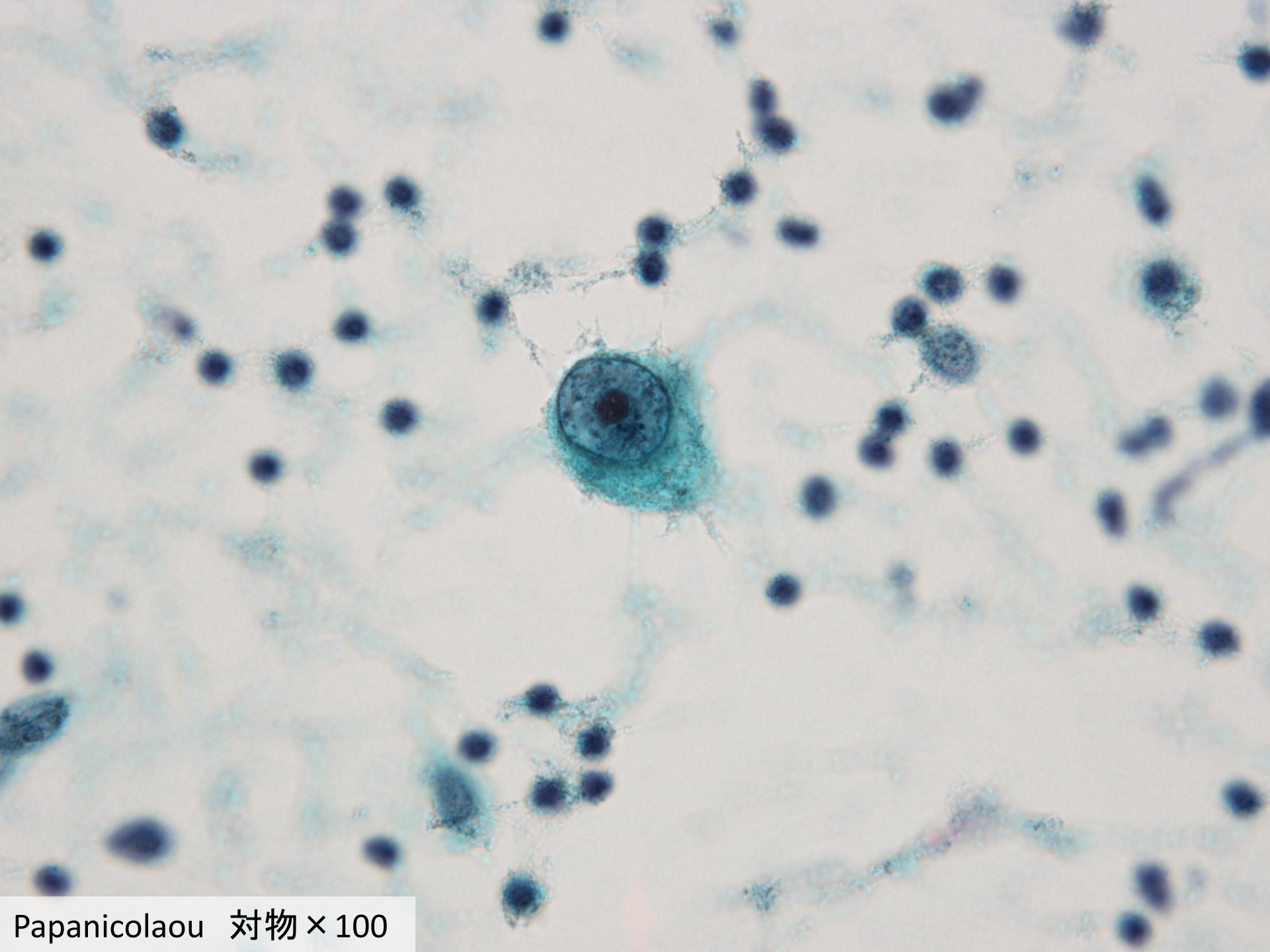

Papanicolaou 対物 × 100