症例　3

- 50代, 男性
- 十二指腸生検捺印標本
- 臨床診断:十二指腸SMT
- 臨床所見:十二指腸下行部にSMTあり

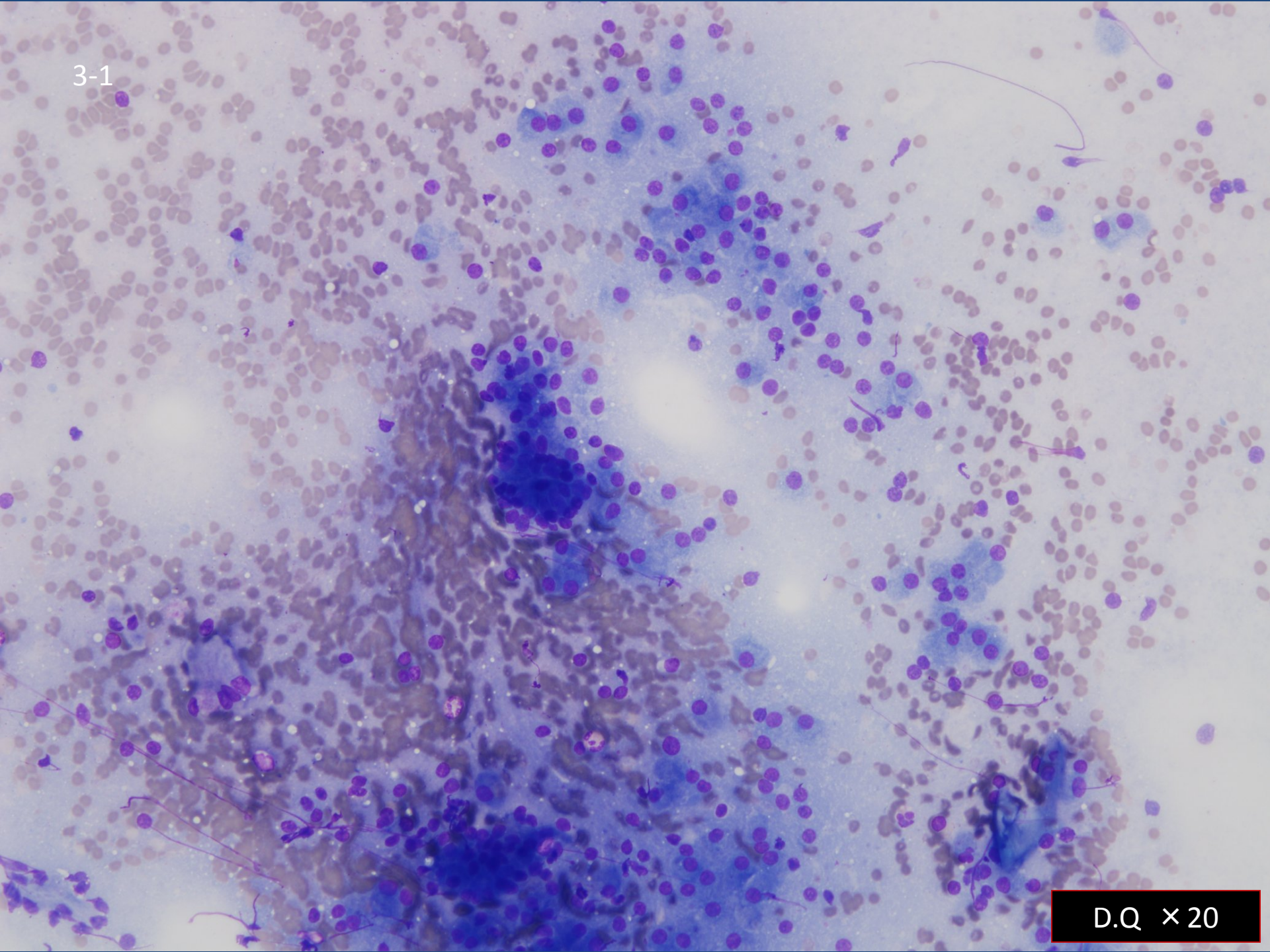
3-1
D.Q ×20

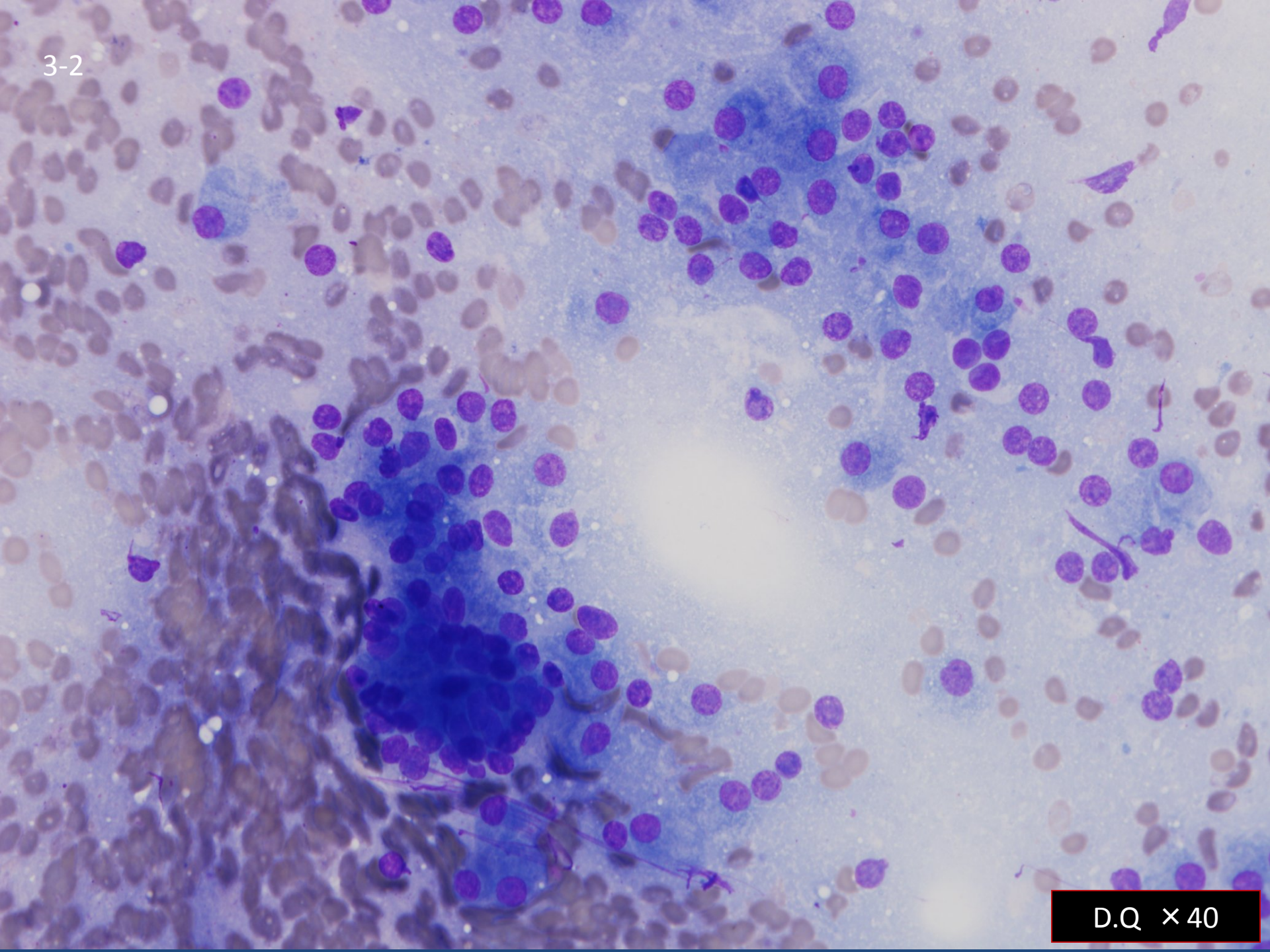
3-2
D.Q ×40

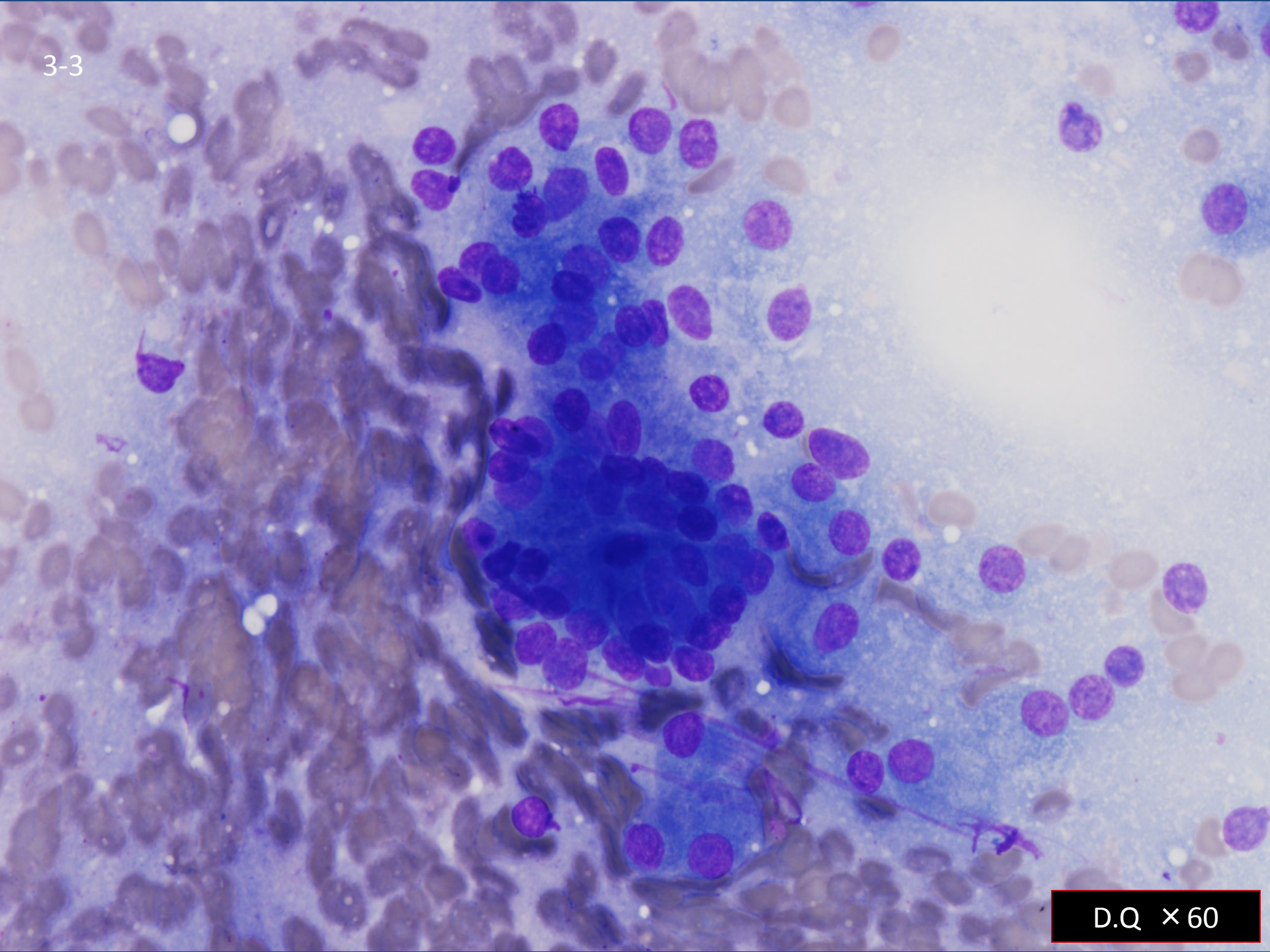
3-3
D.Q ×60

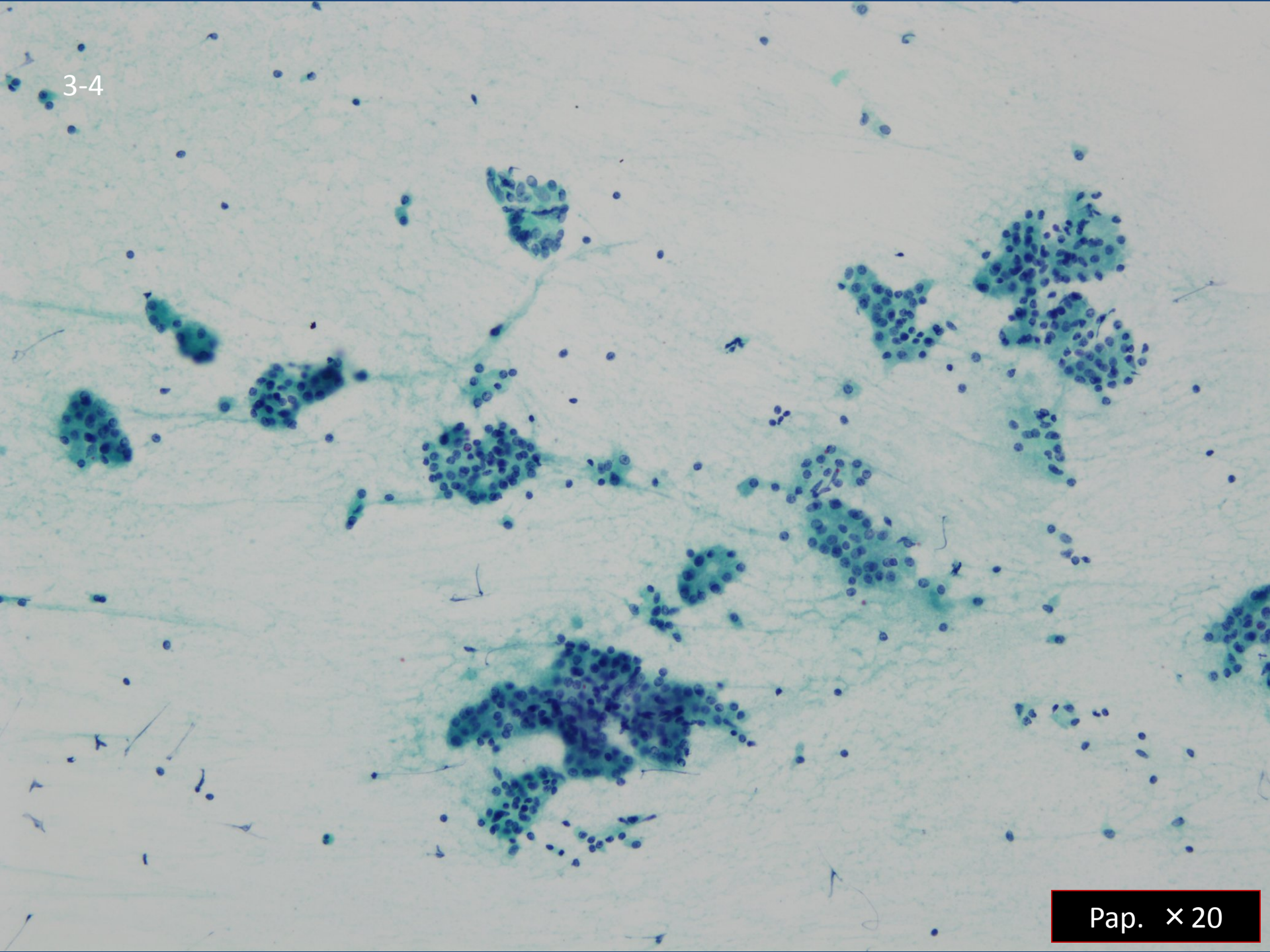
3-4
Pap. ×20

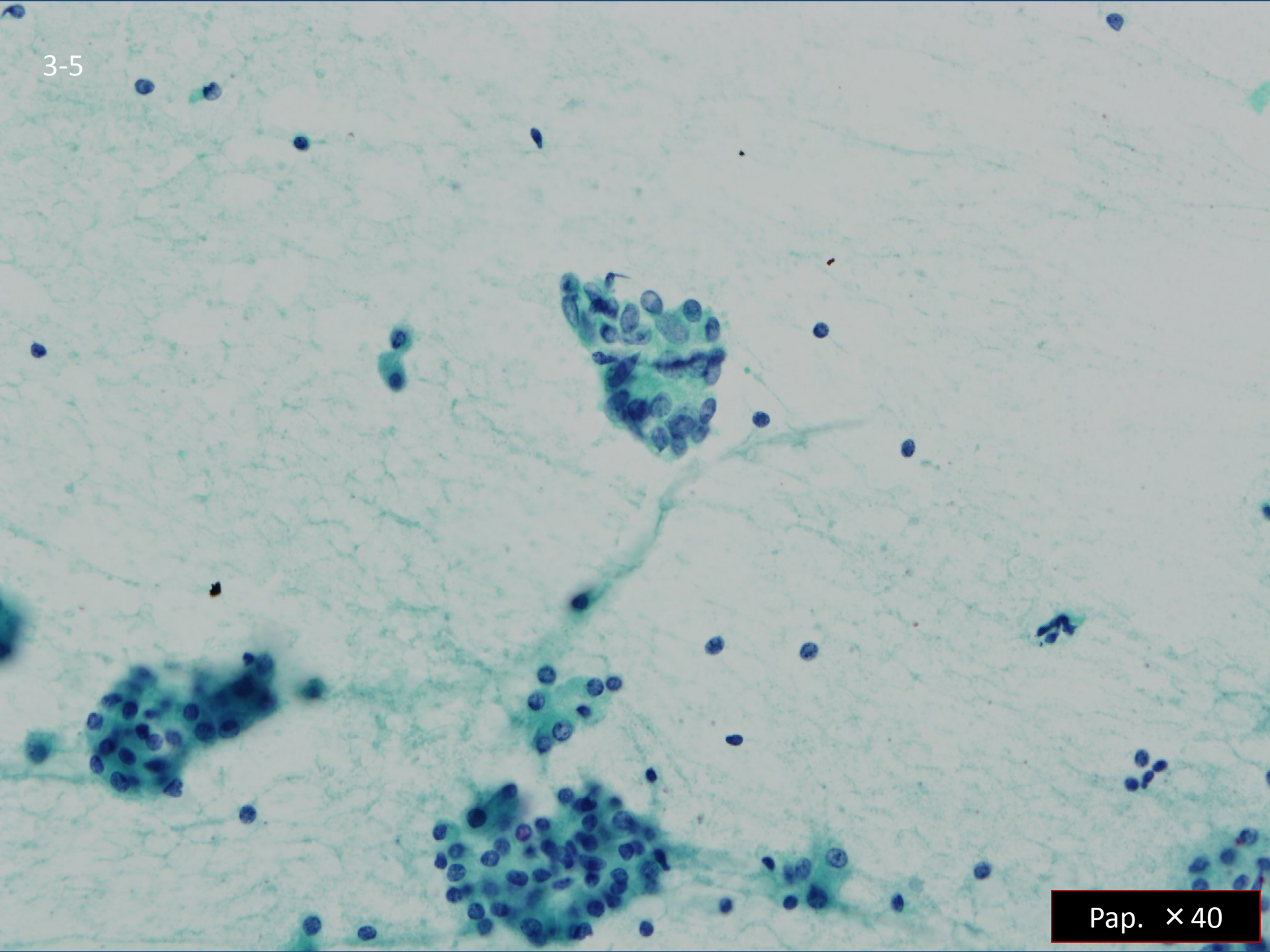
3-5
Pap. ×40

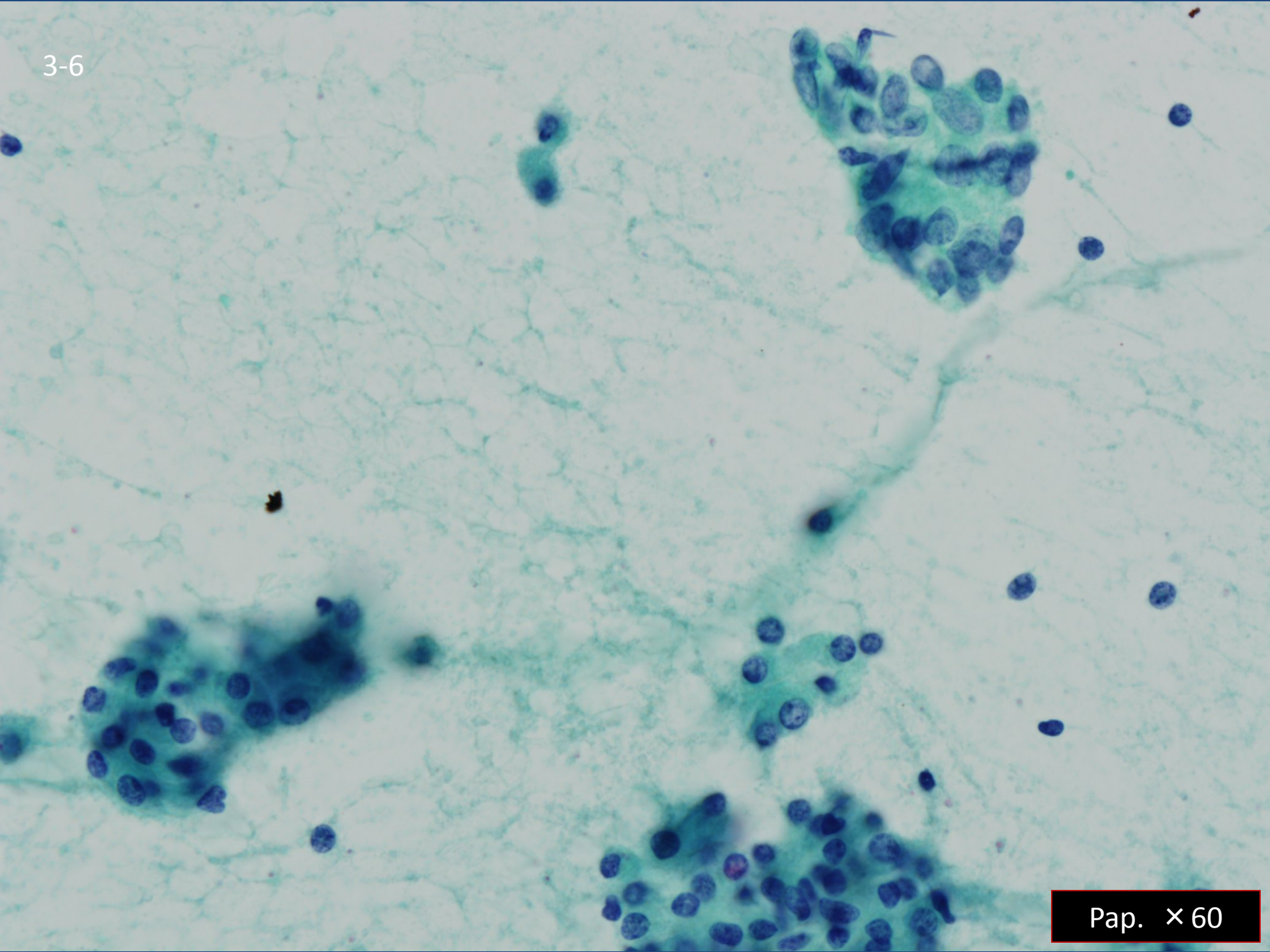
3-6
Pap. ×60

3-7

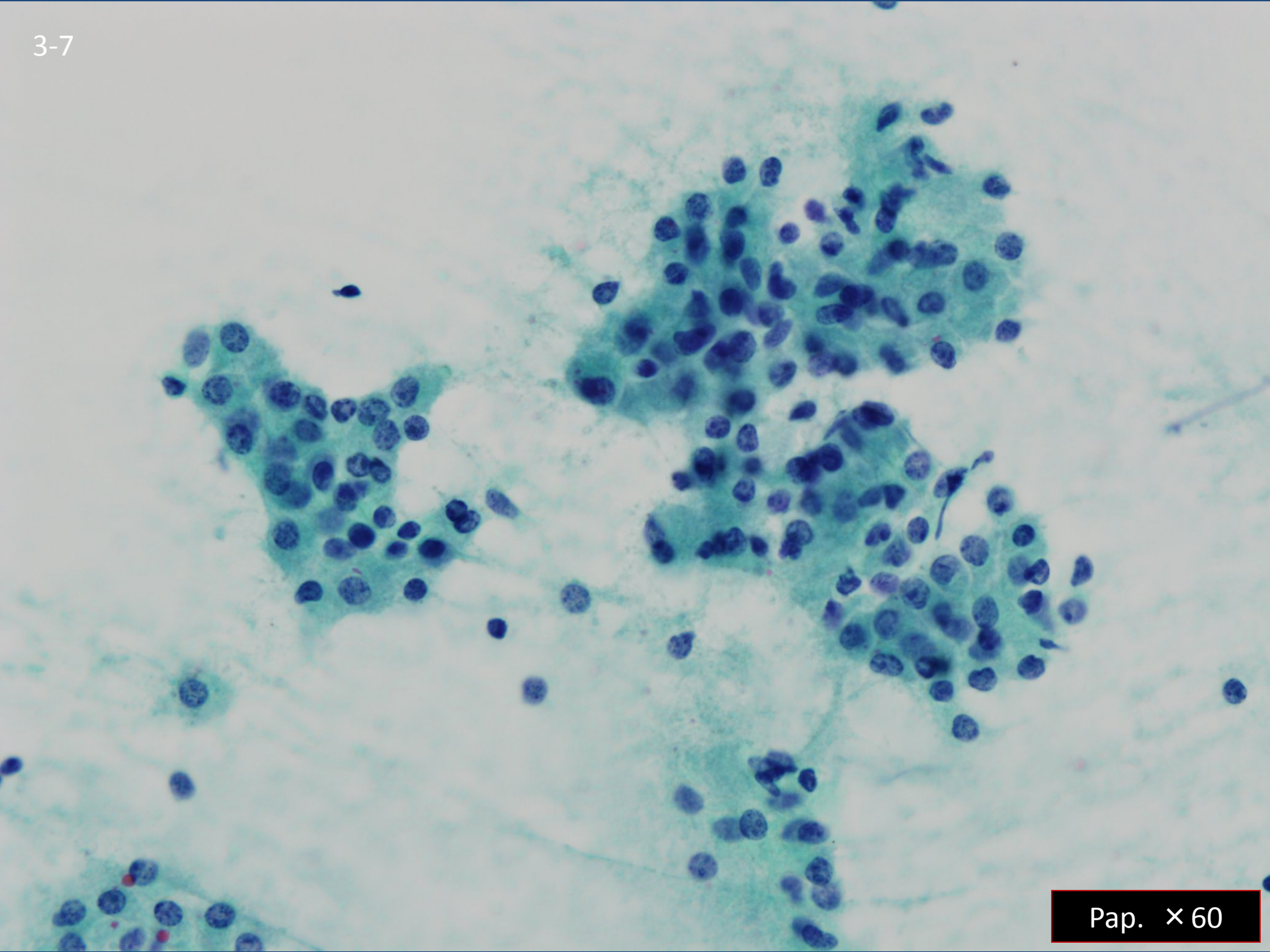

Pap. ×60