症例 3

- •50代, 男性
- •十二指腸生検捺印標本
- ·臨床診断:十二指腸SMT
- ・臨床所見:十二指腸下行部にSMTあり

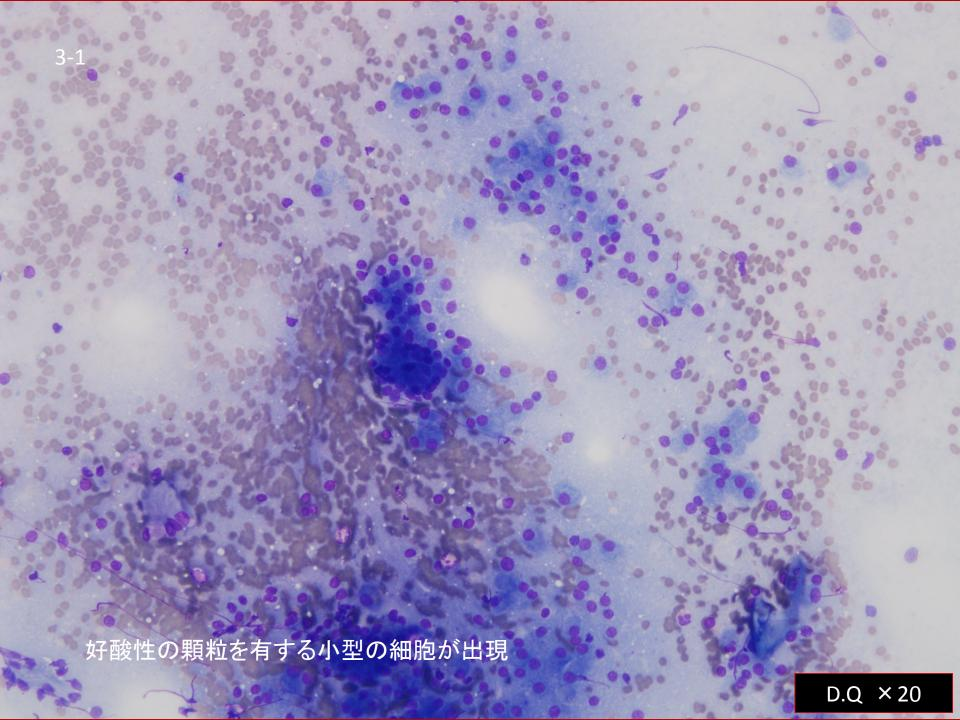

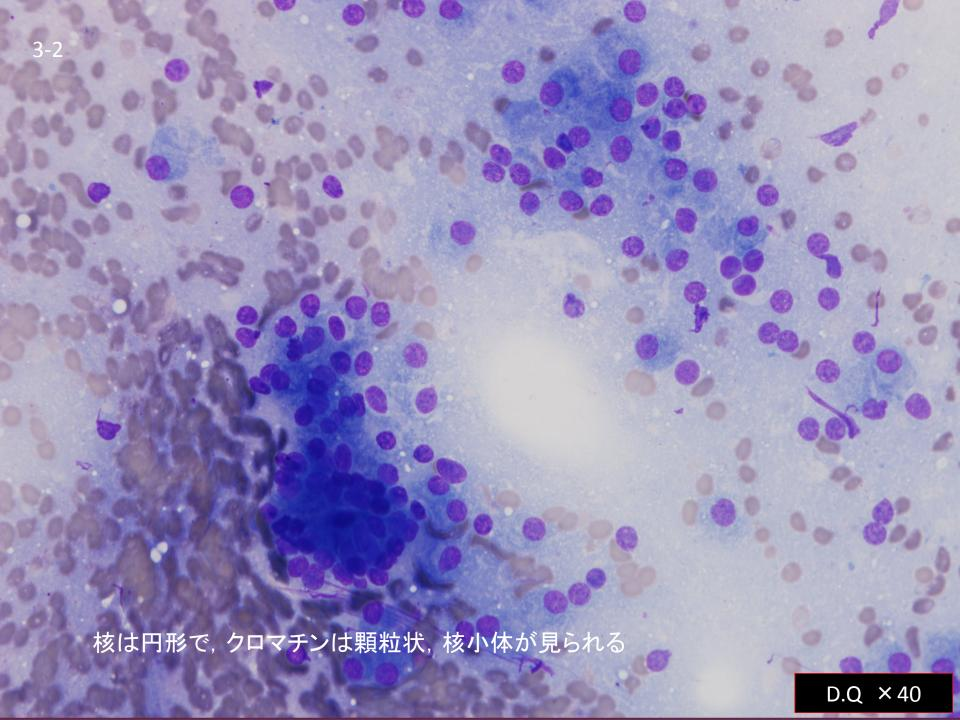

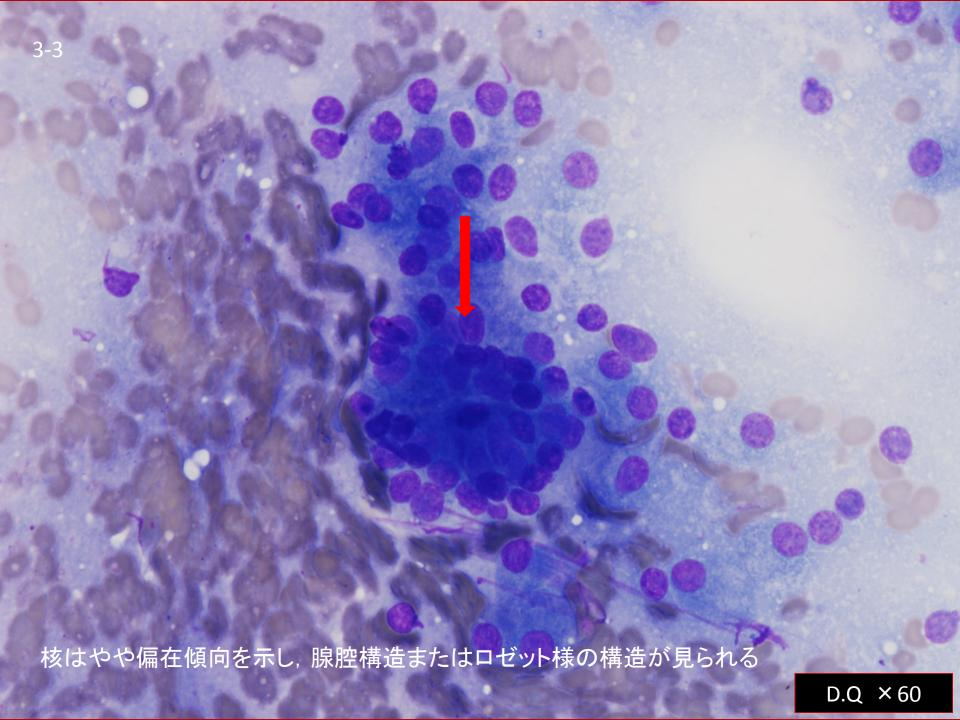

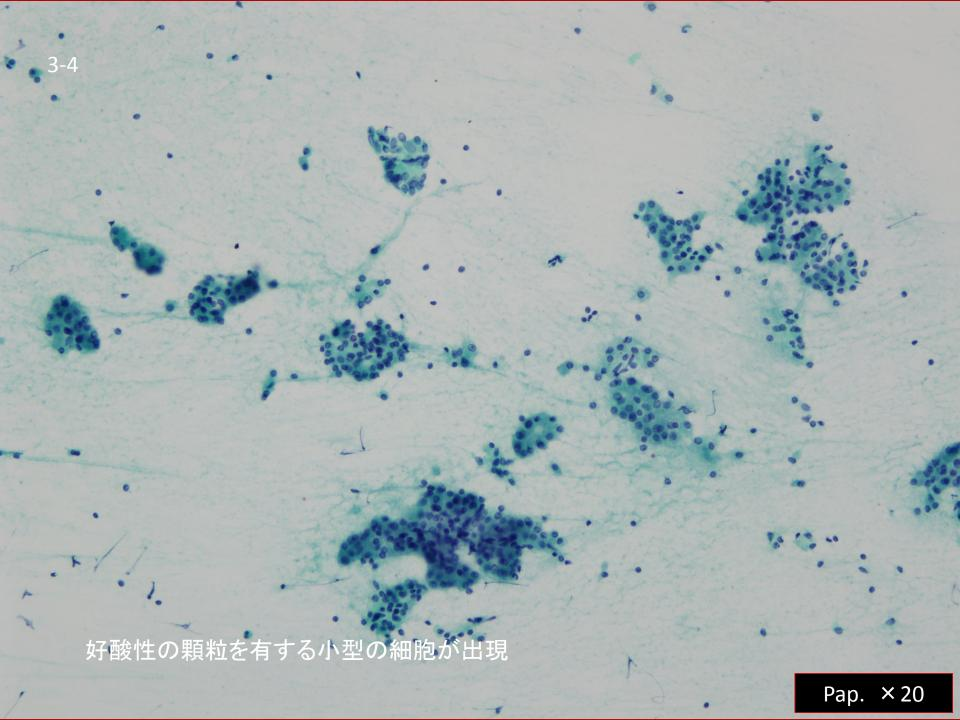

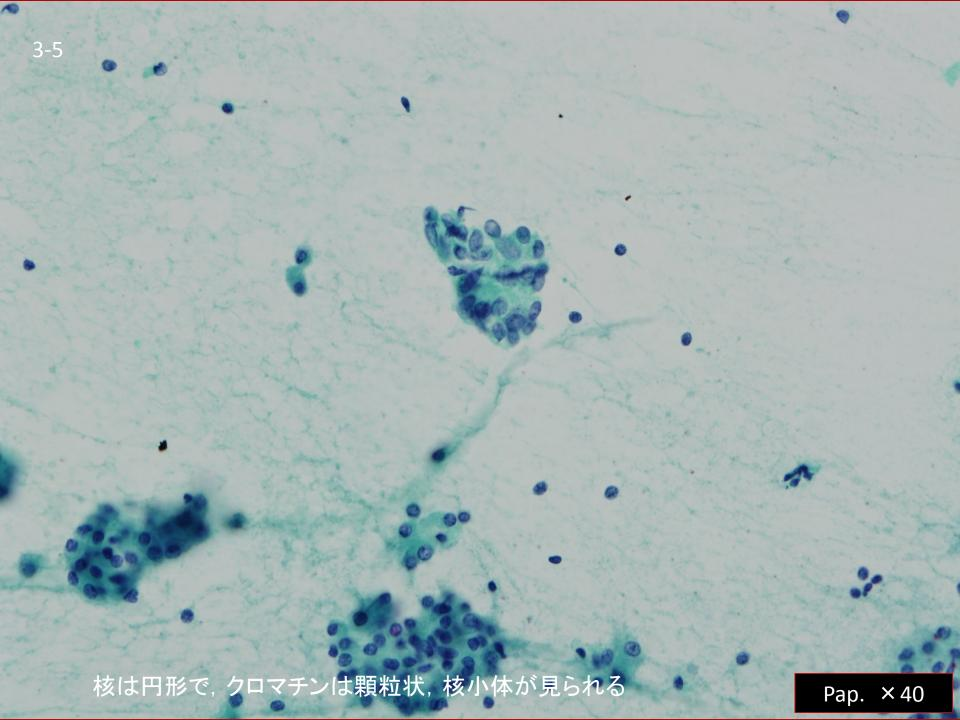

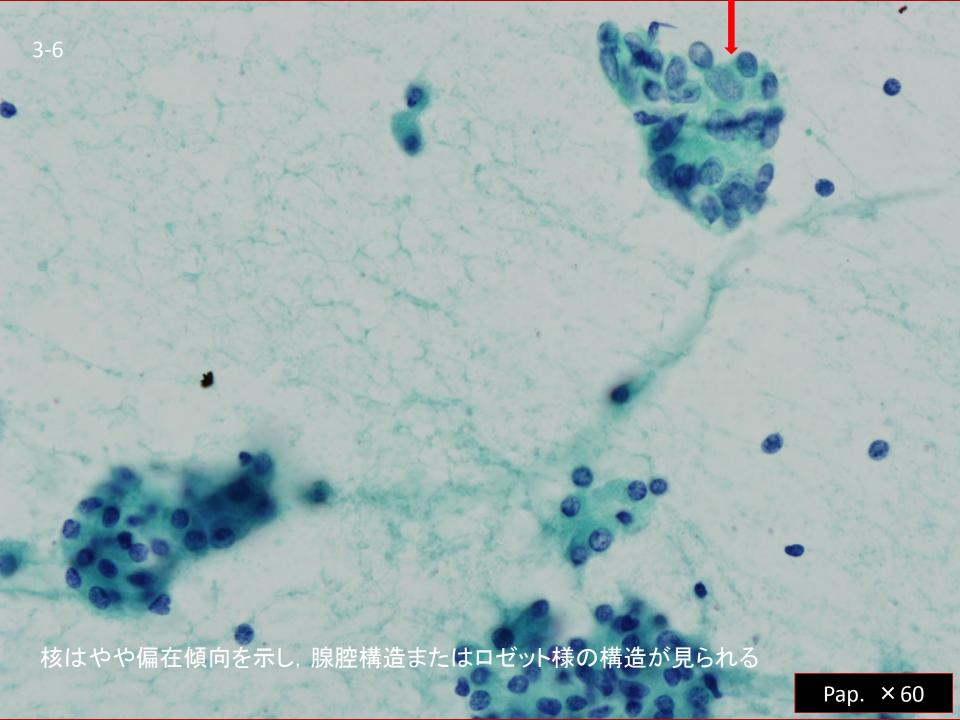

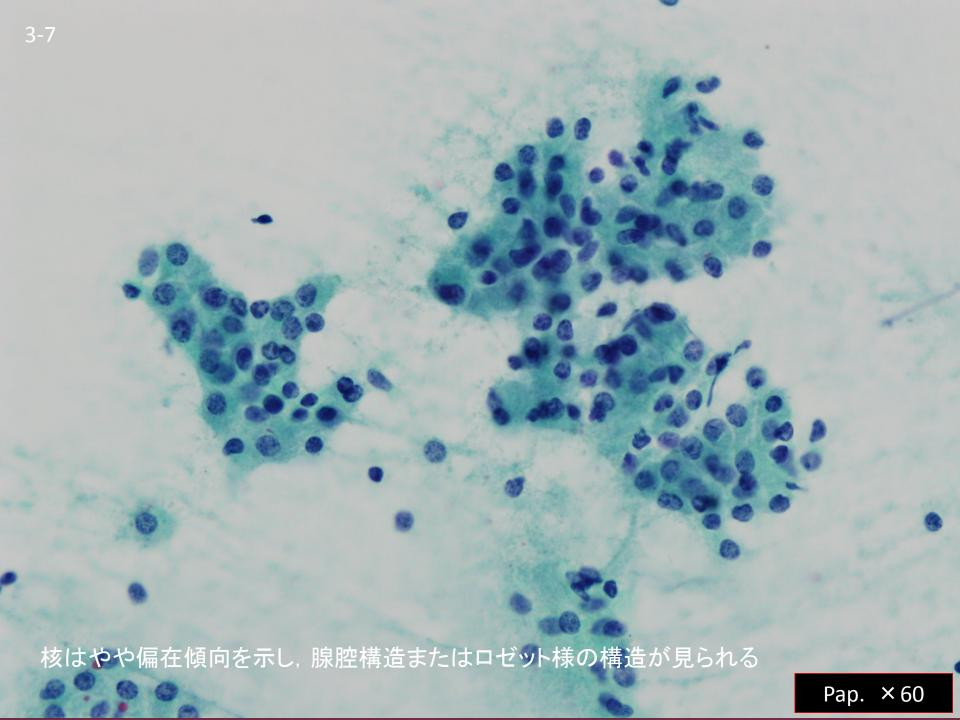

細胞診断

•良悪鑑別困難

カルチノイドを疑うが、良性細胞との鑑別が困難



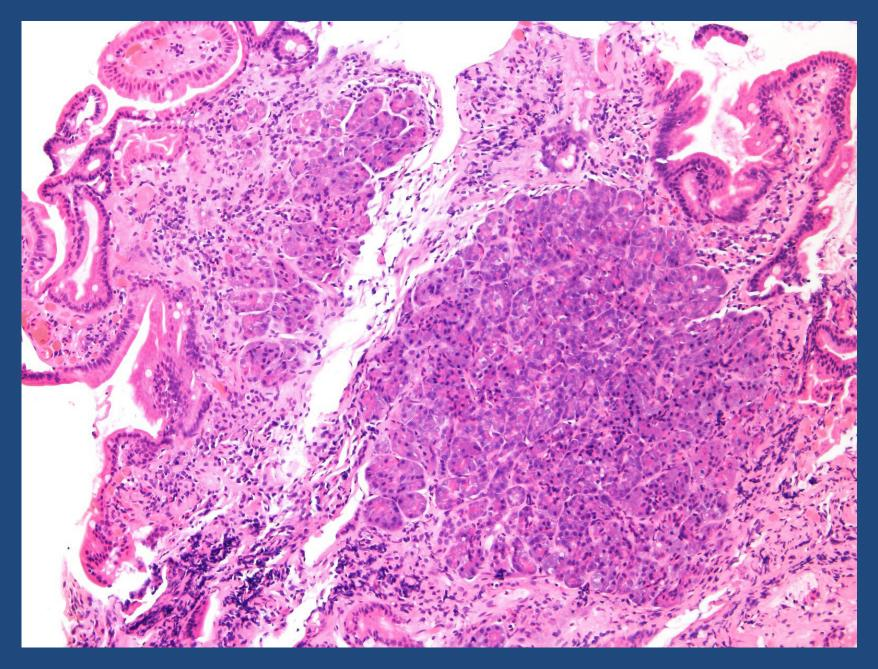

・上皮の中に腺房組織が含まれています







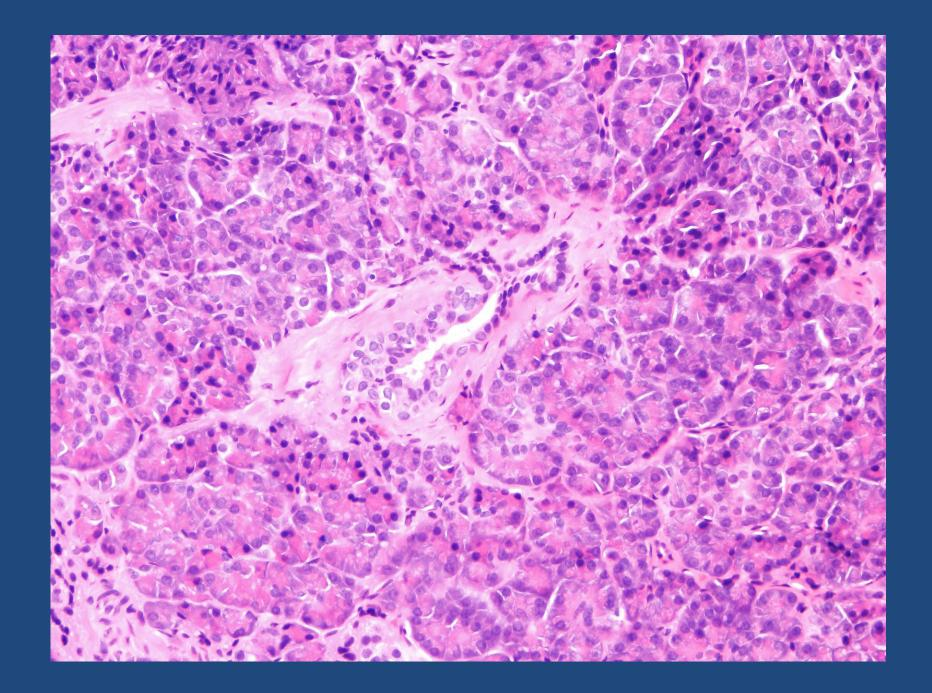

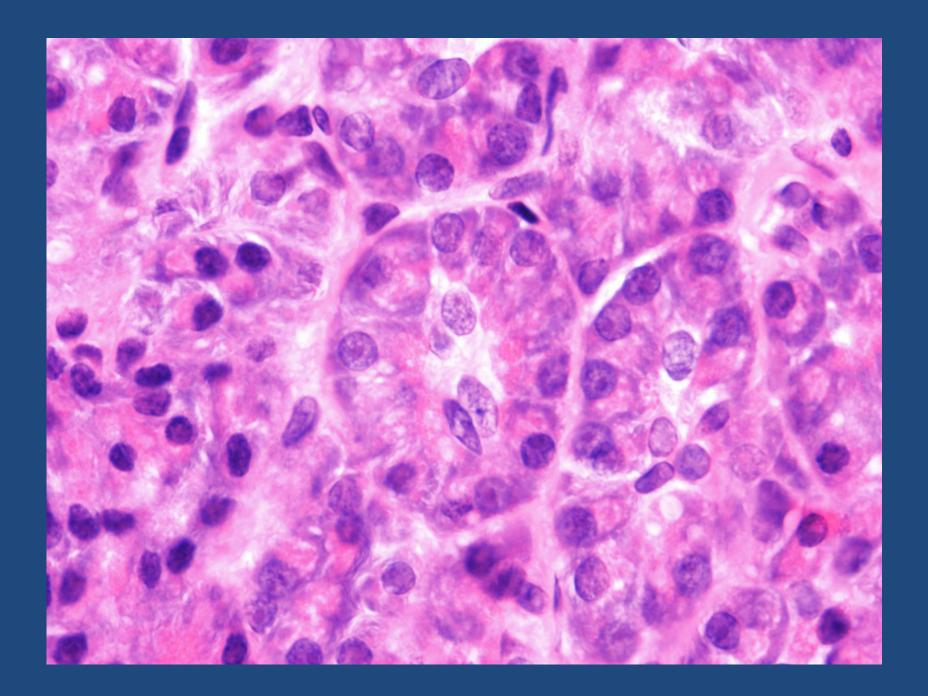

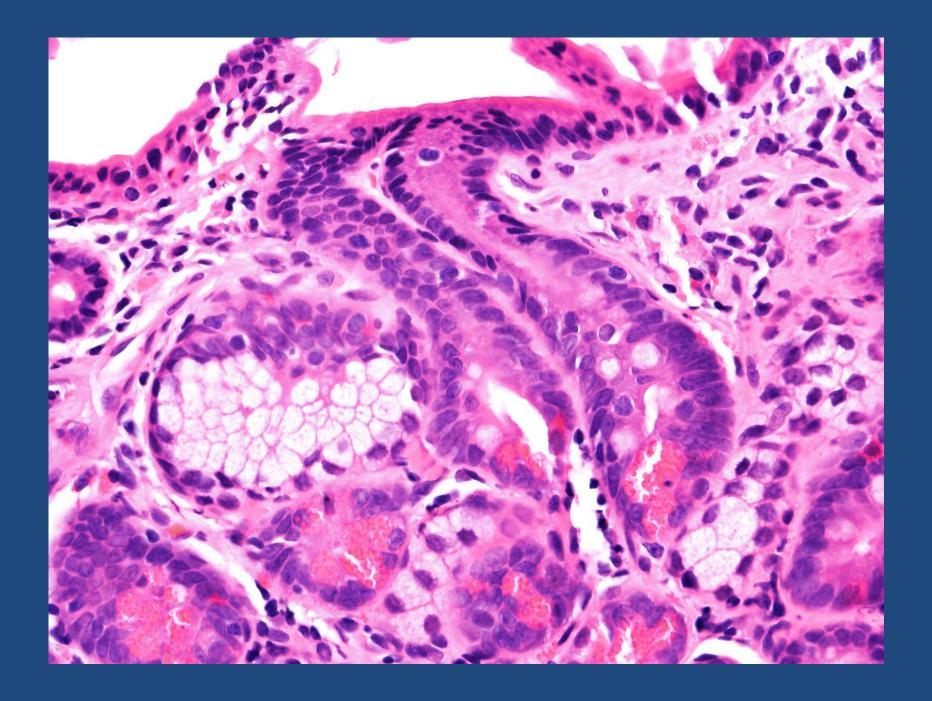

組織診断

■No malignancy, biopsy of duodenum (異所性膵)

