症例 1

- 80代, 女性
- 食道生検捺印標本
- 臨床診断: 食道癌の疑い
- 臨床所見: 食道狭窄

1-1



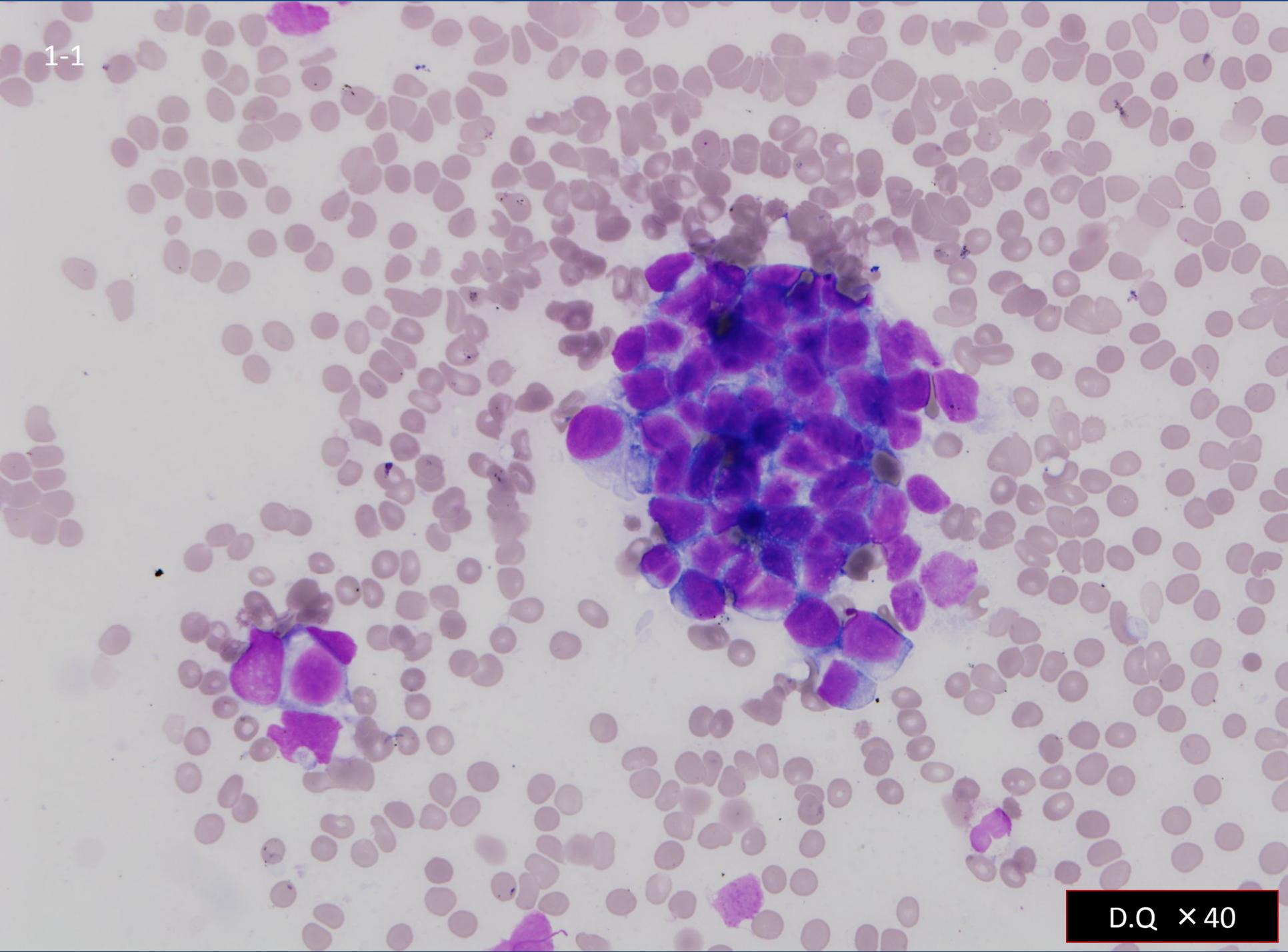

D.Q × 40

1-2

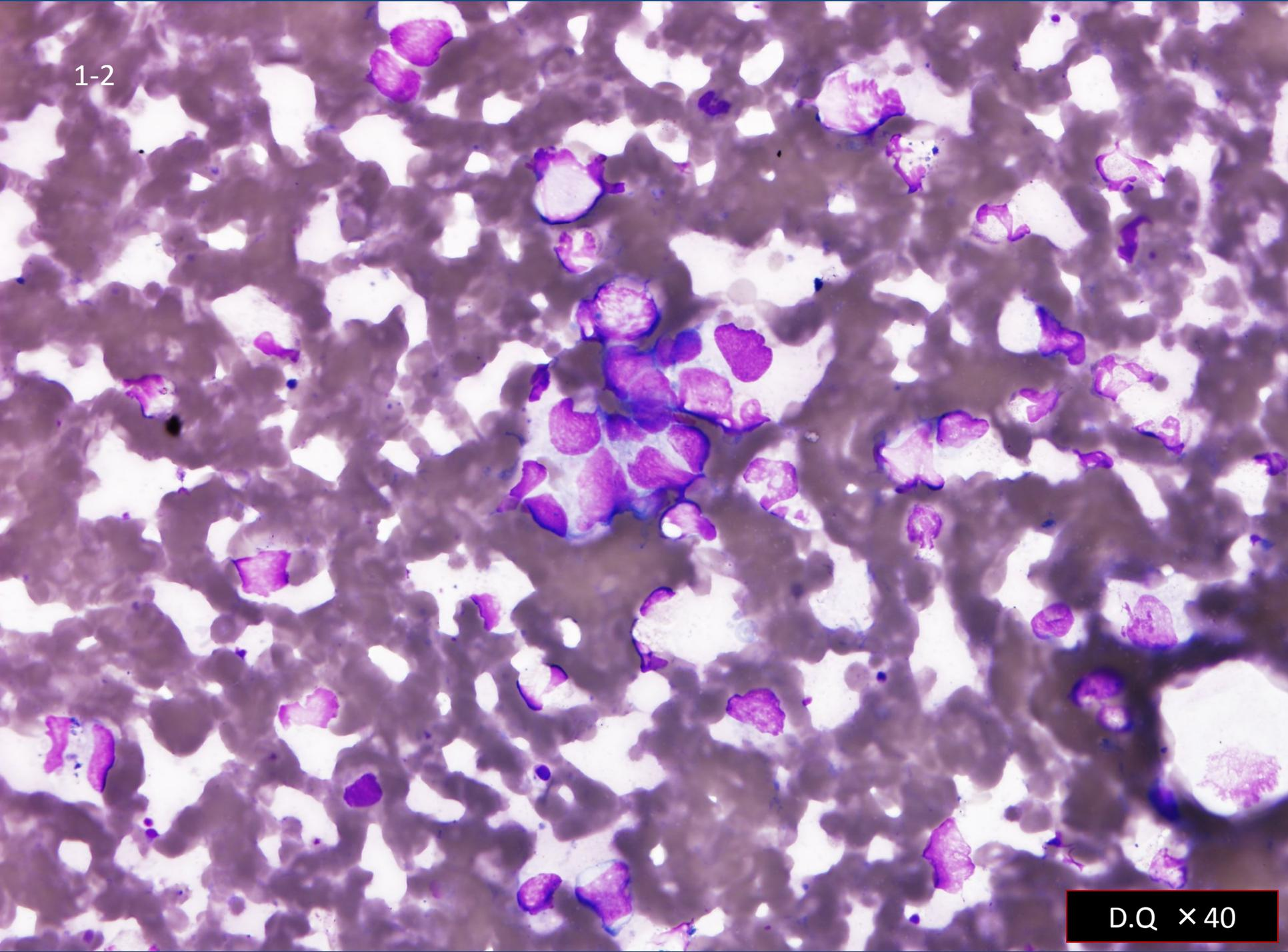

D.Q × 40

1-3



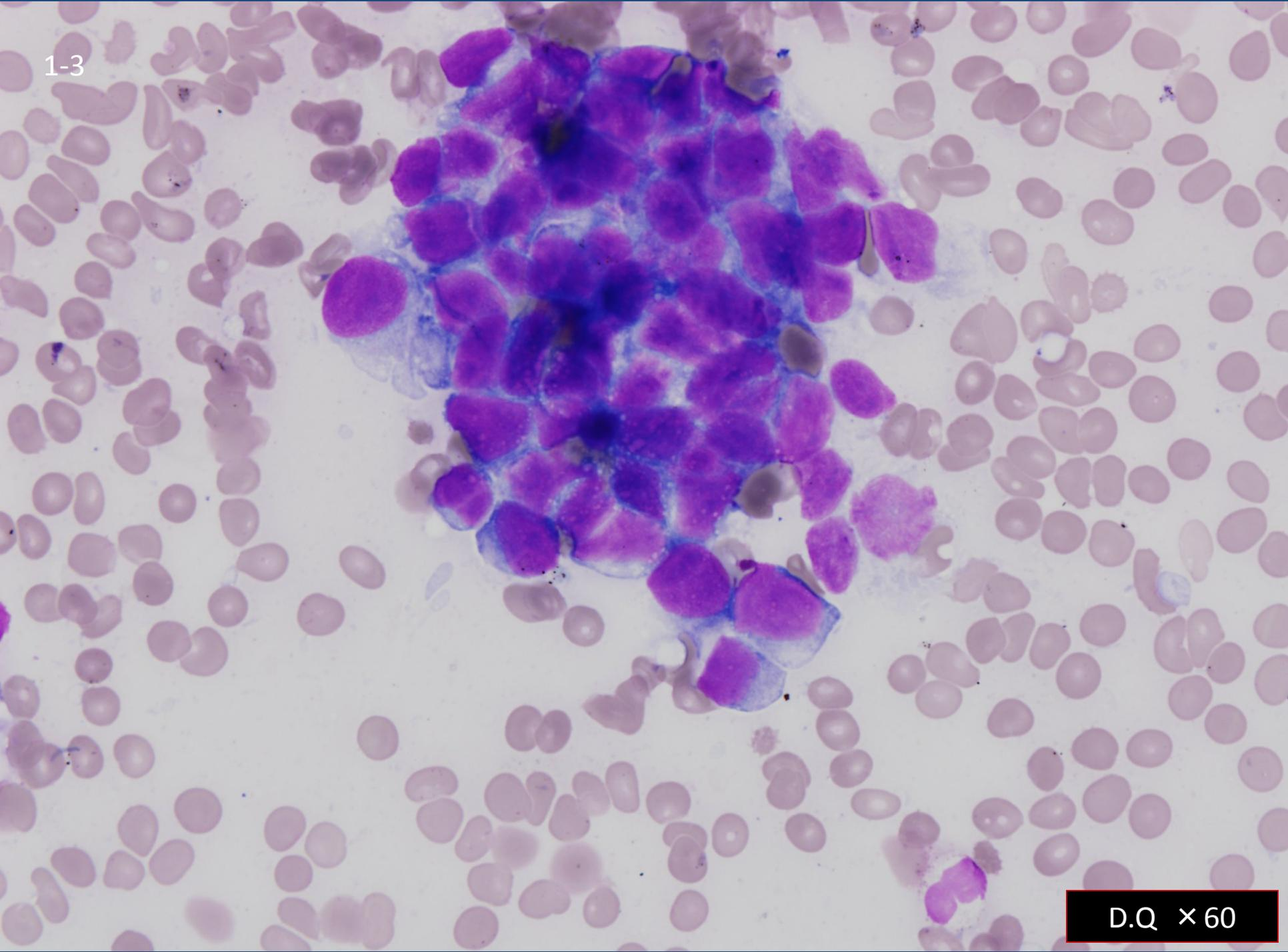

1-4



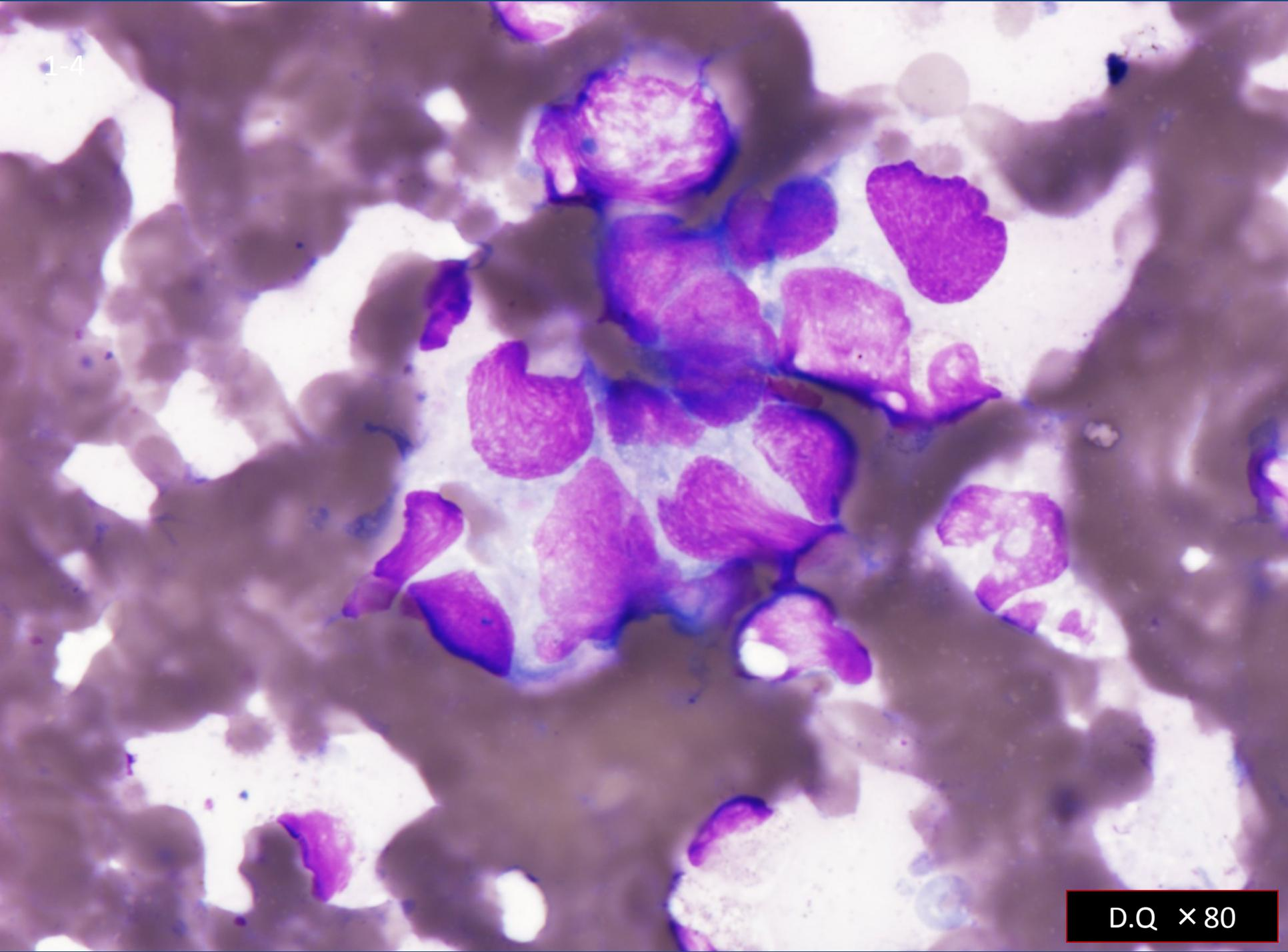

D.Q × 80

2-4

Pap. × 20

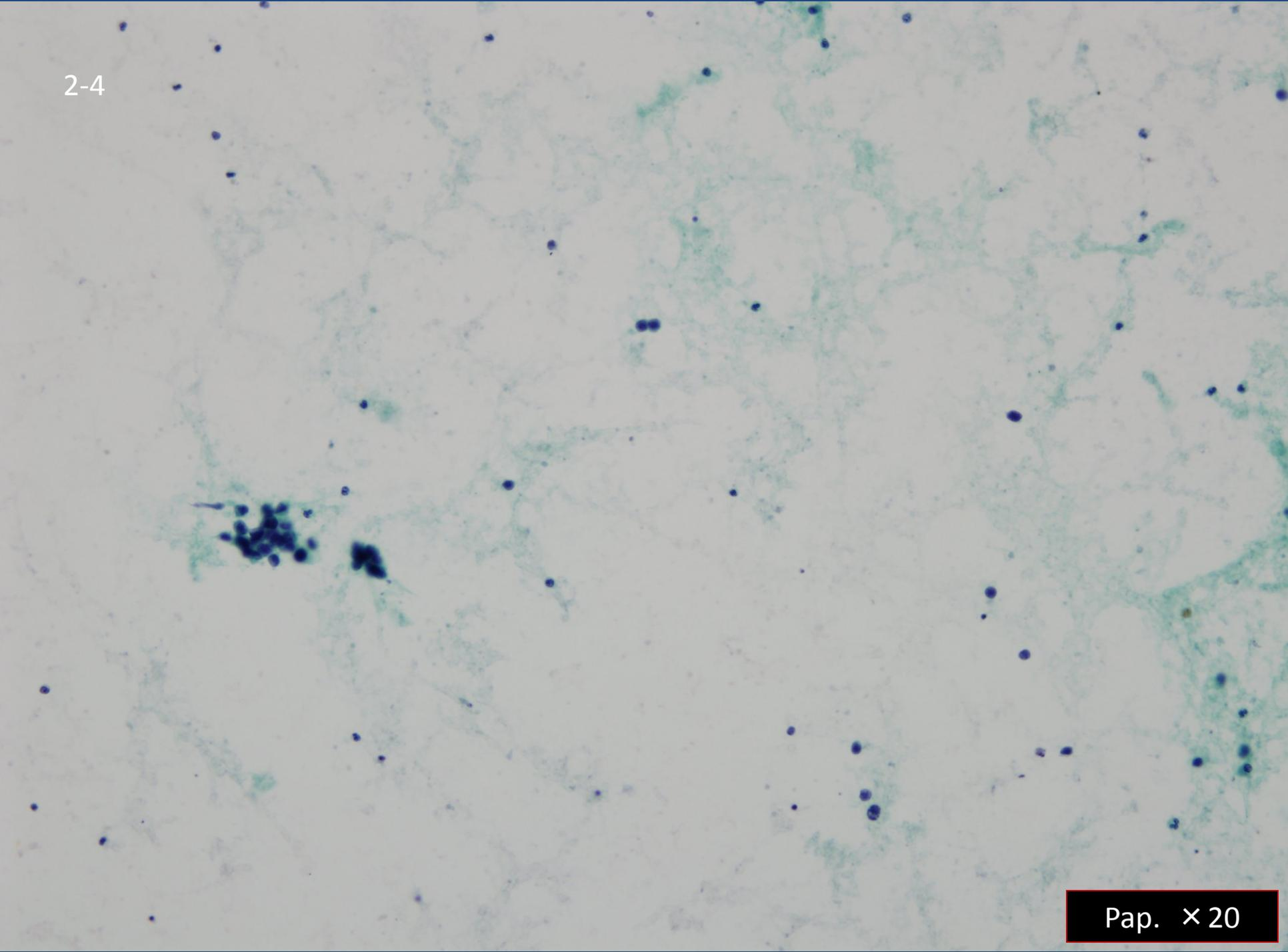

2-L



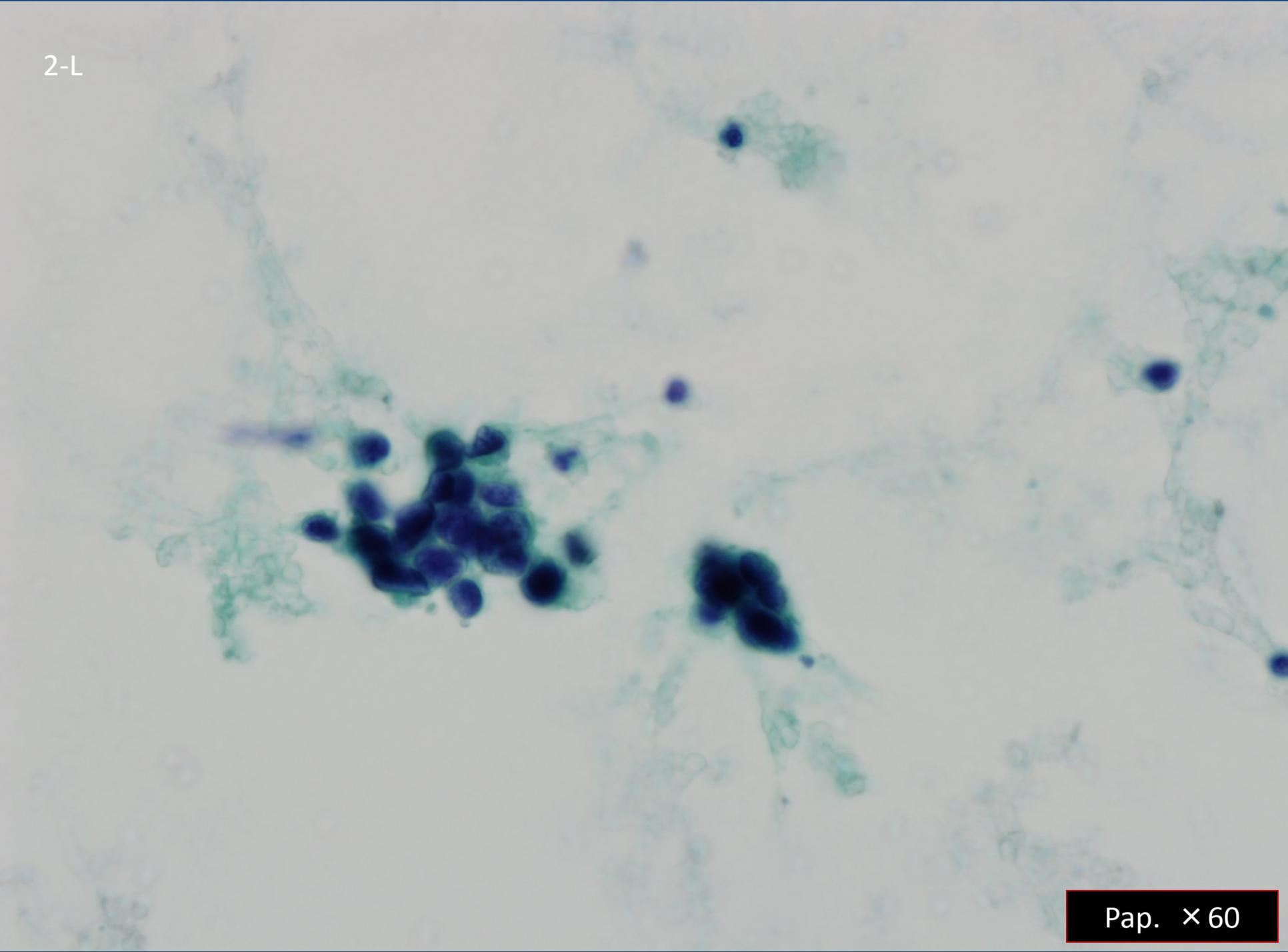

Pap. × 60

2-L



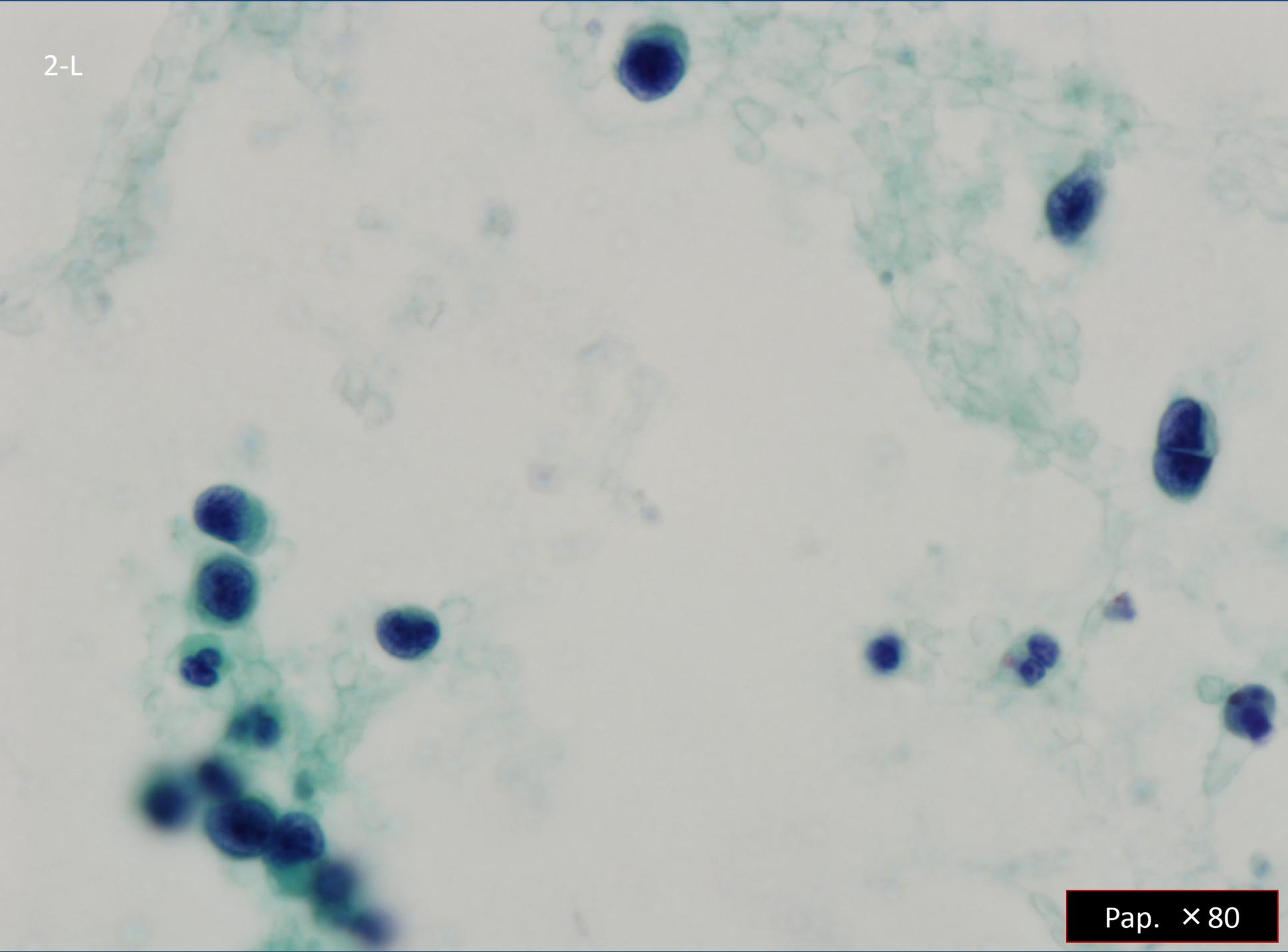

Pap. × 80