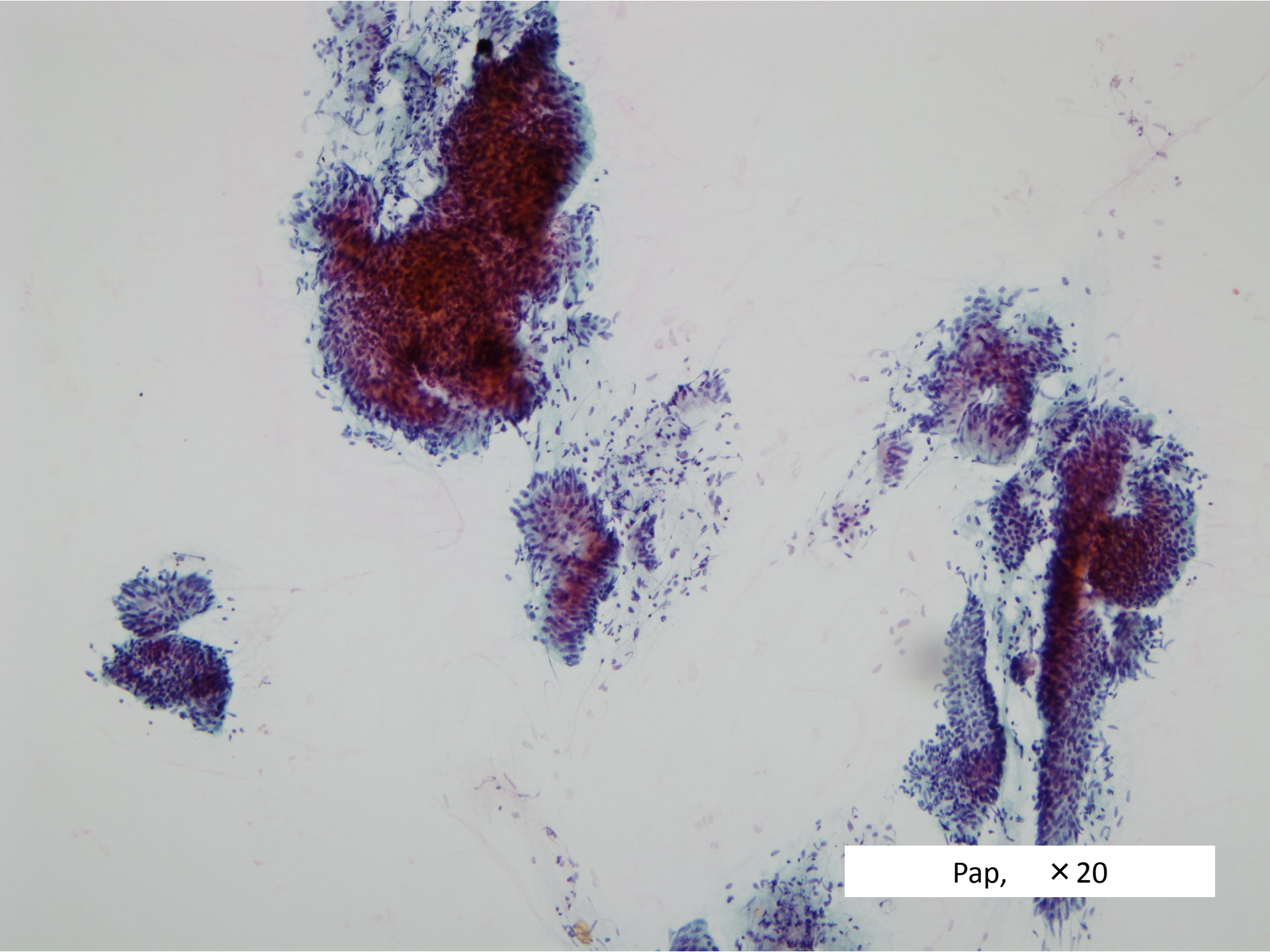
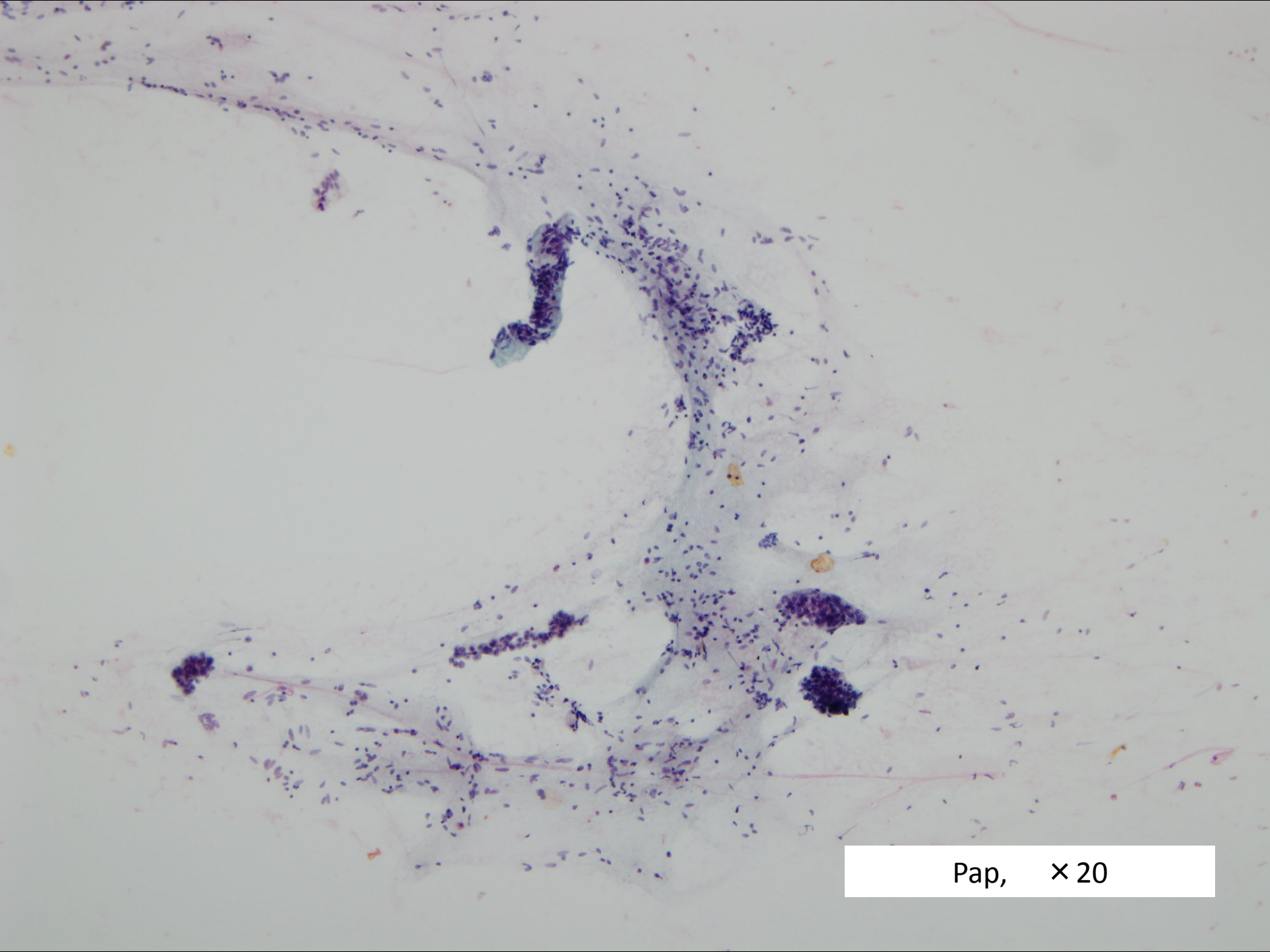
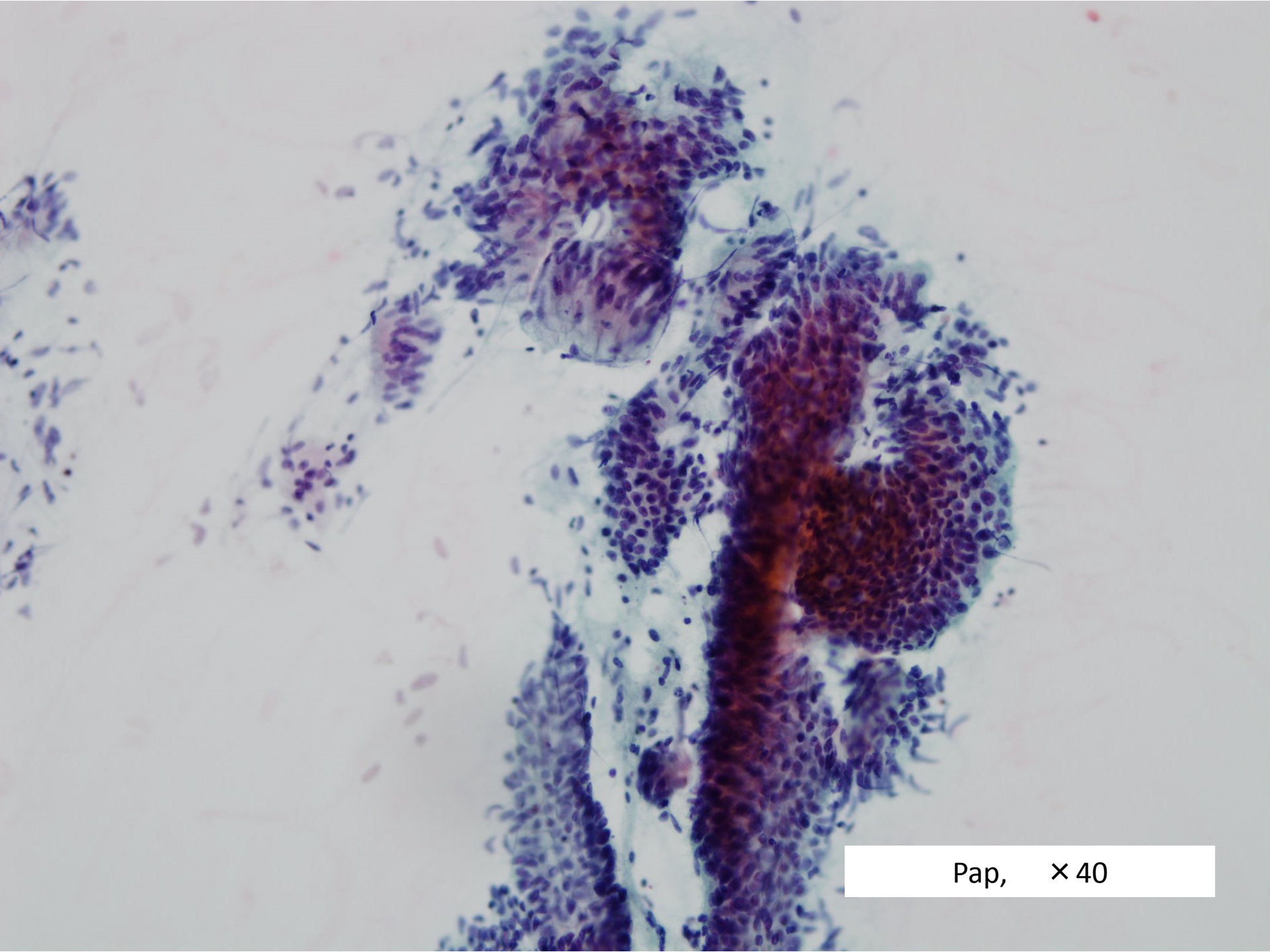
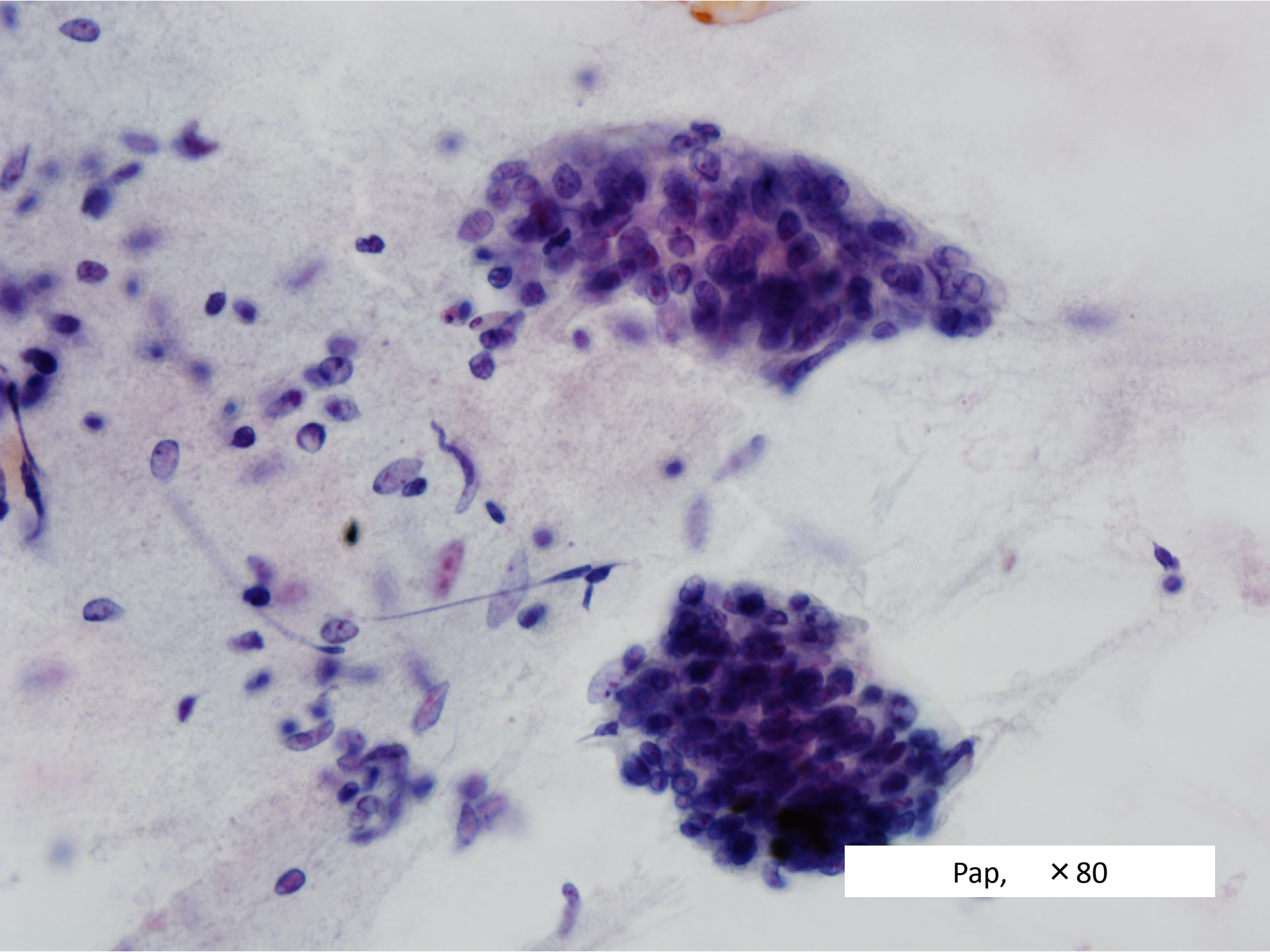
症例3

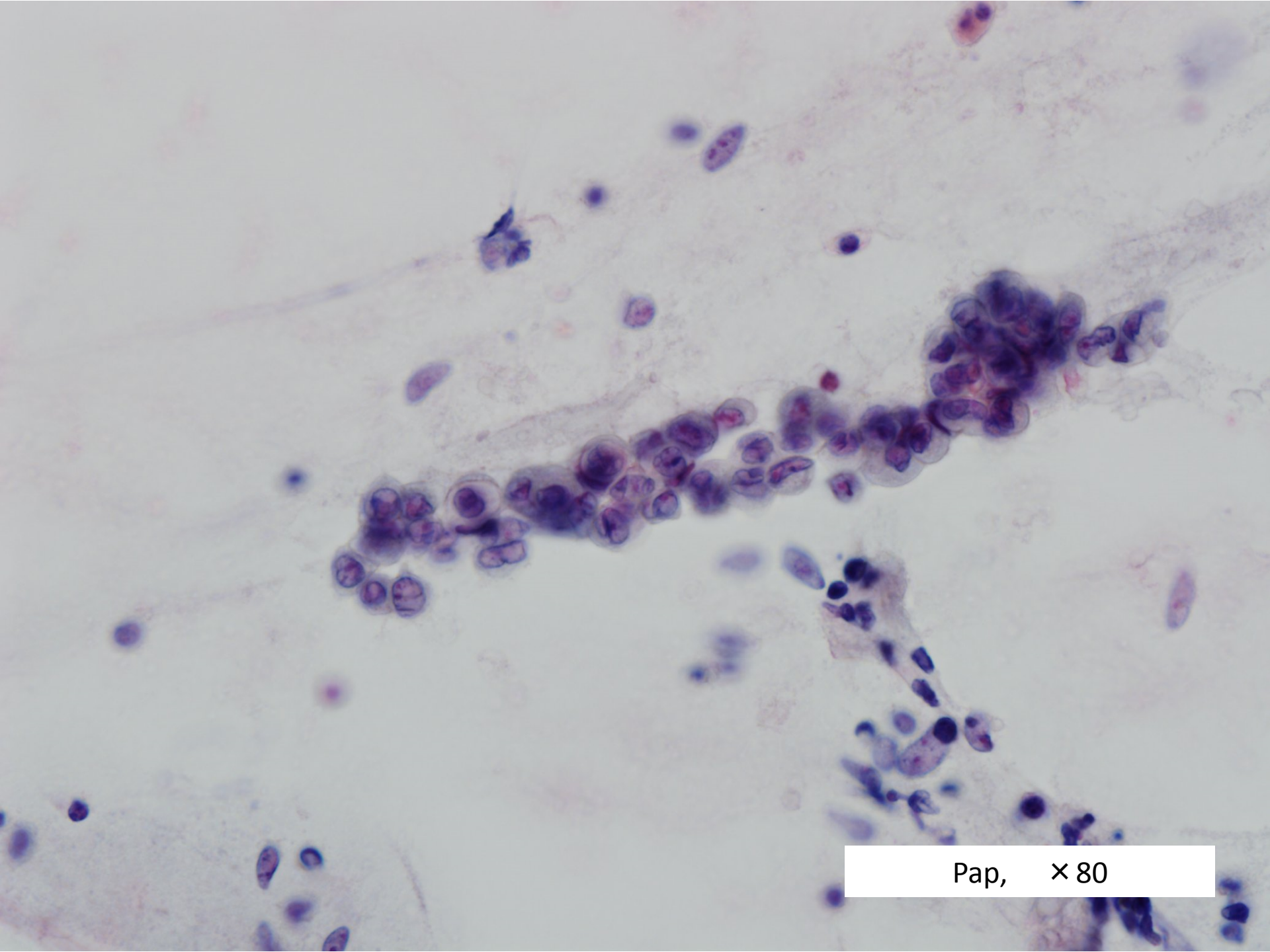
- 症　　例：50代　男性
- 臨床所見：CFにて直腸にポリープの集族を認めた。
- 検　　体：腫瘍生検捺印

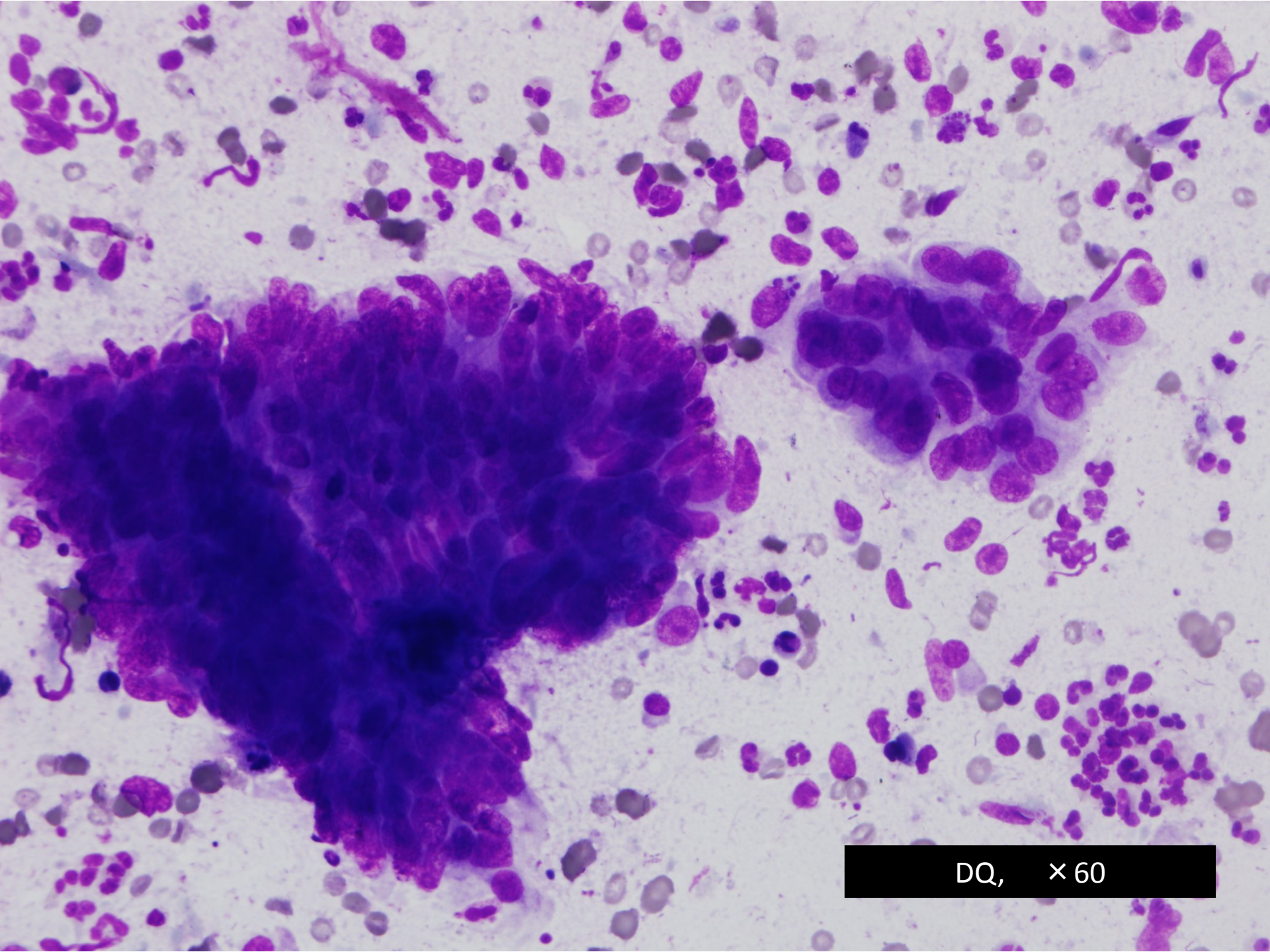

Pap, ×20


Pap, ×20


Pap, ×40


Pap, ×80


Pap, ×80


DQ, ×60