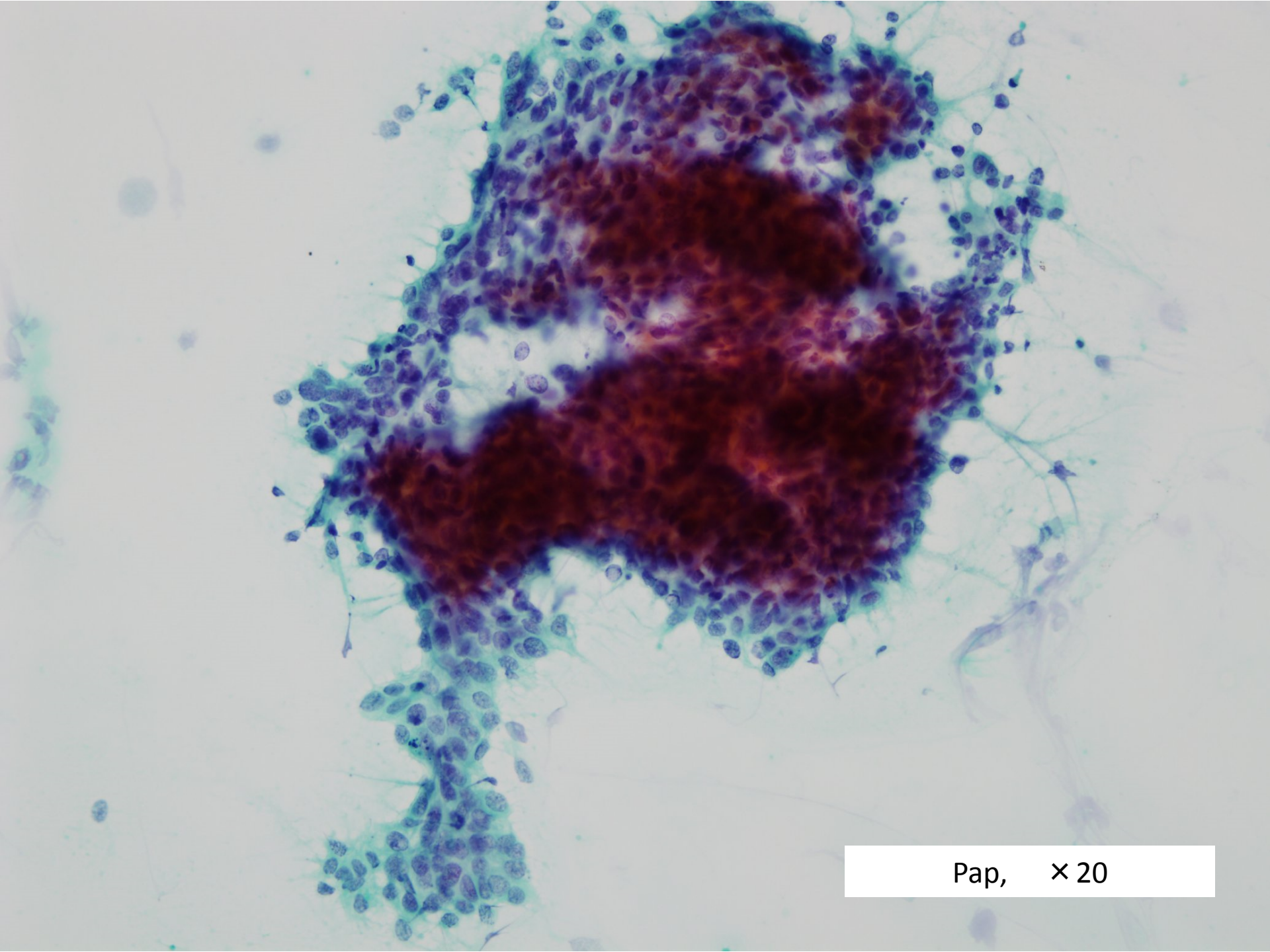
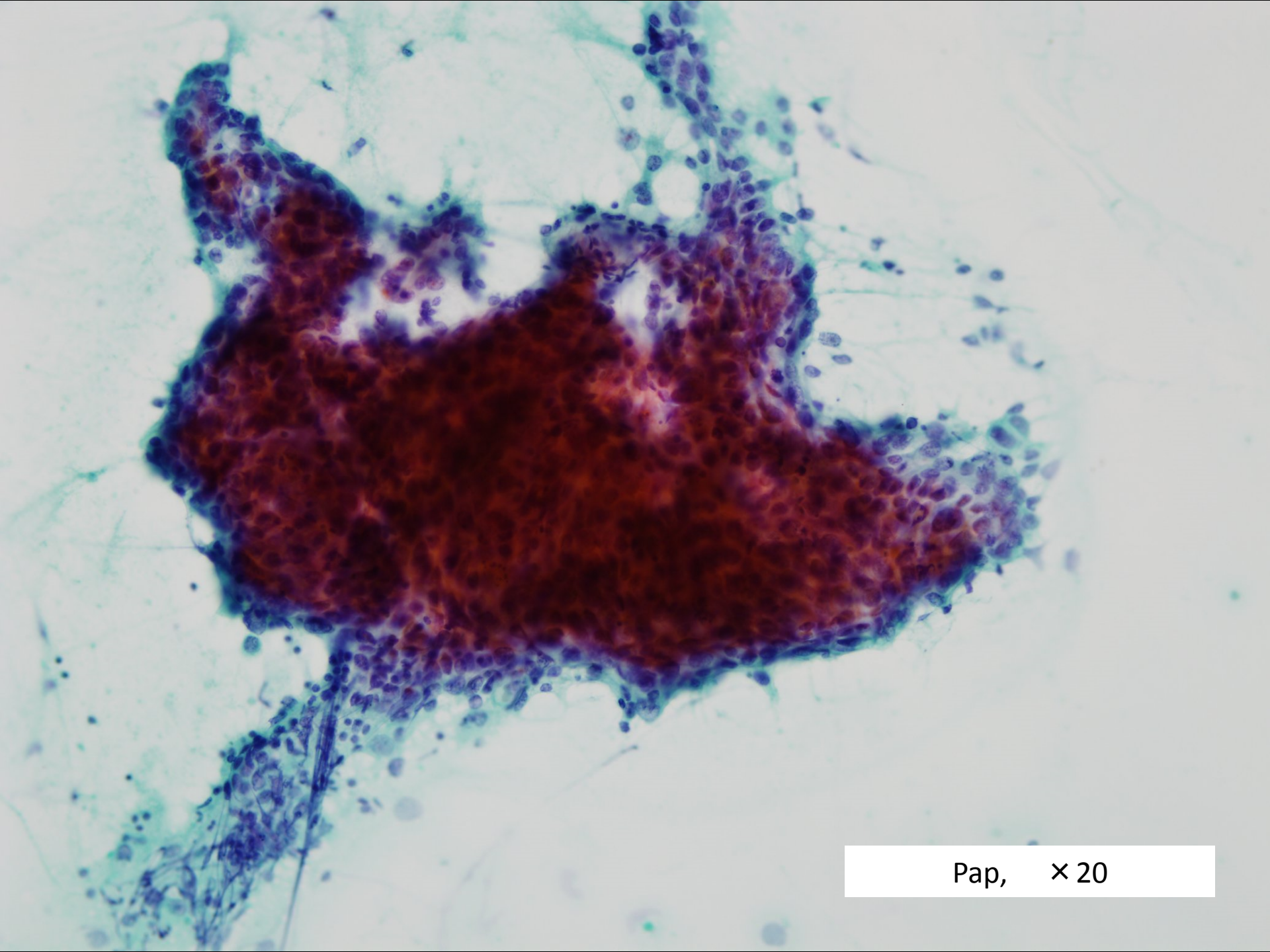
症例2

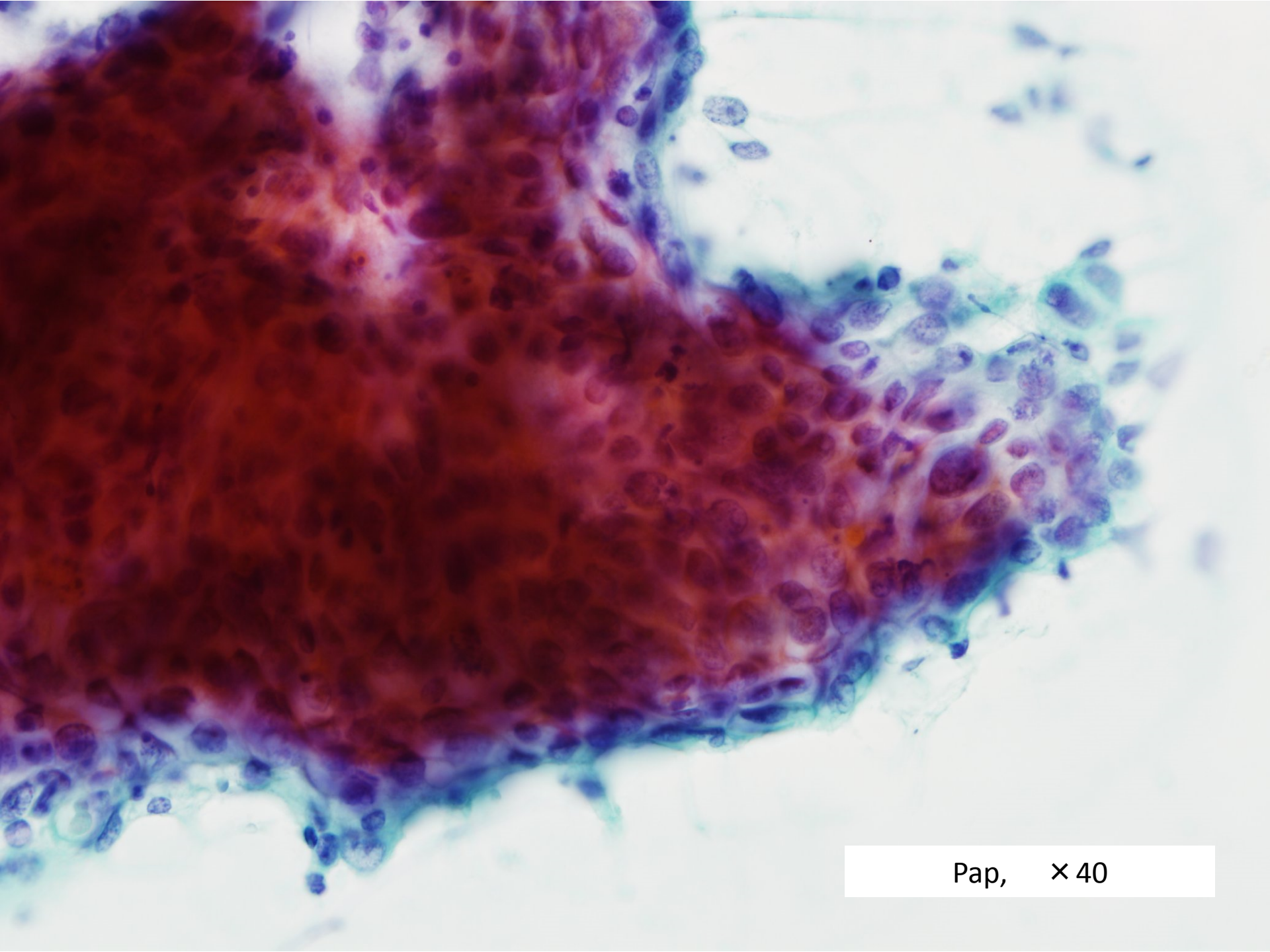
- 症　　例：80代　女性

- 臨床所見：腹膜内（尿管？）腫瘍の患者でCFにてS状結腸に全周性腫瘍を認めた。

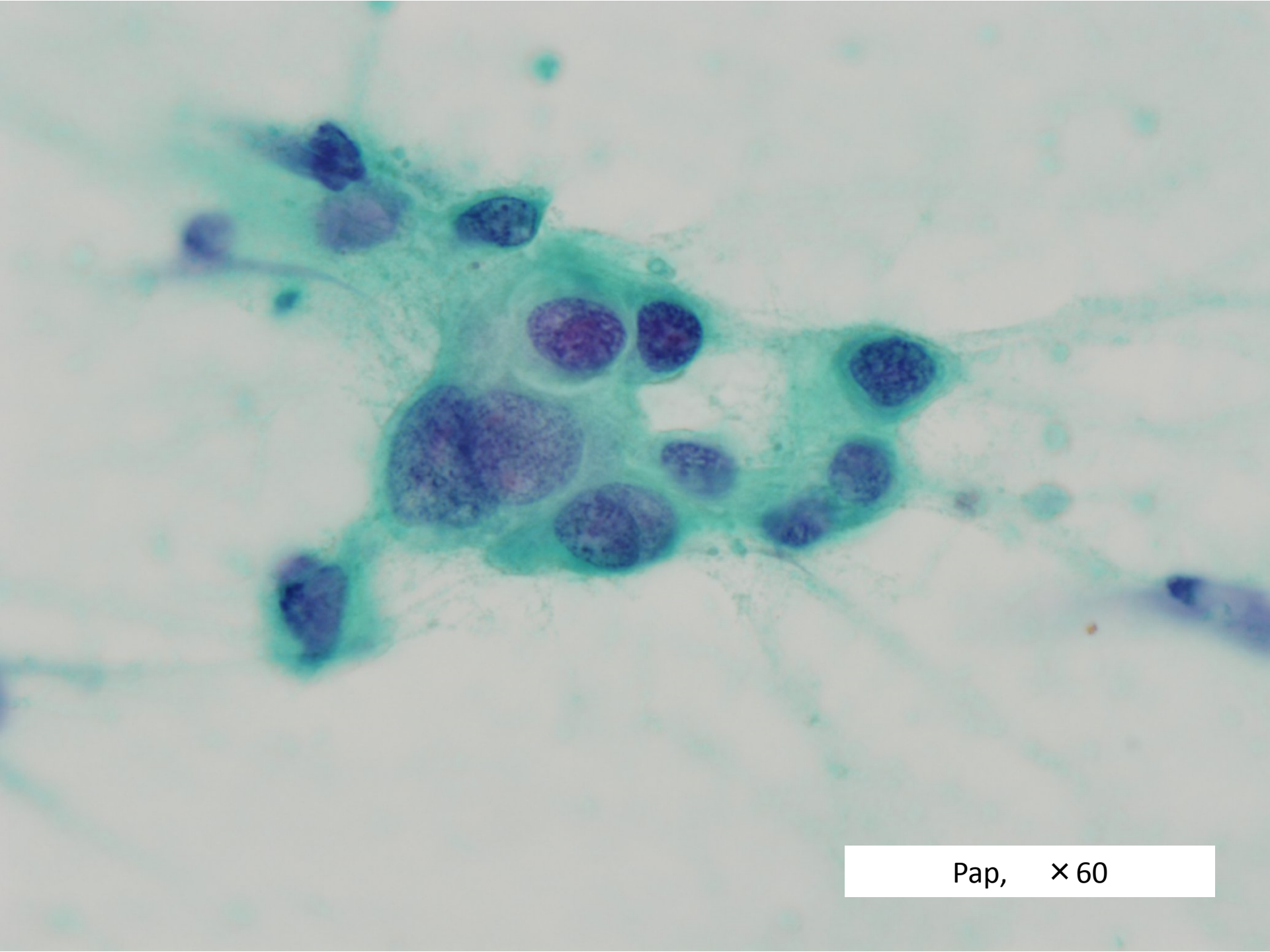
- 検　　体：S状結腸腫瘍生検捺印

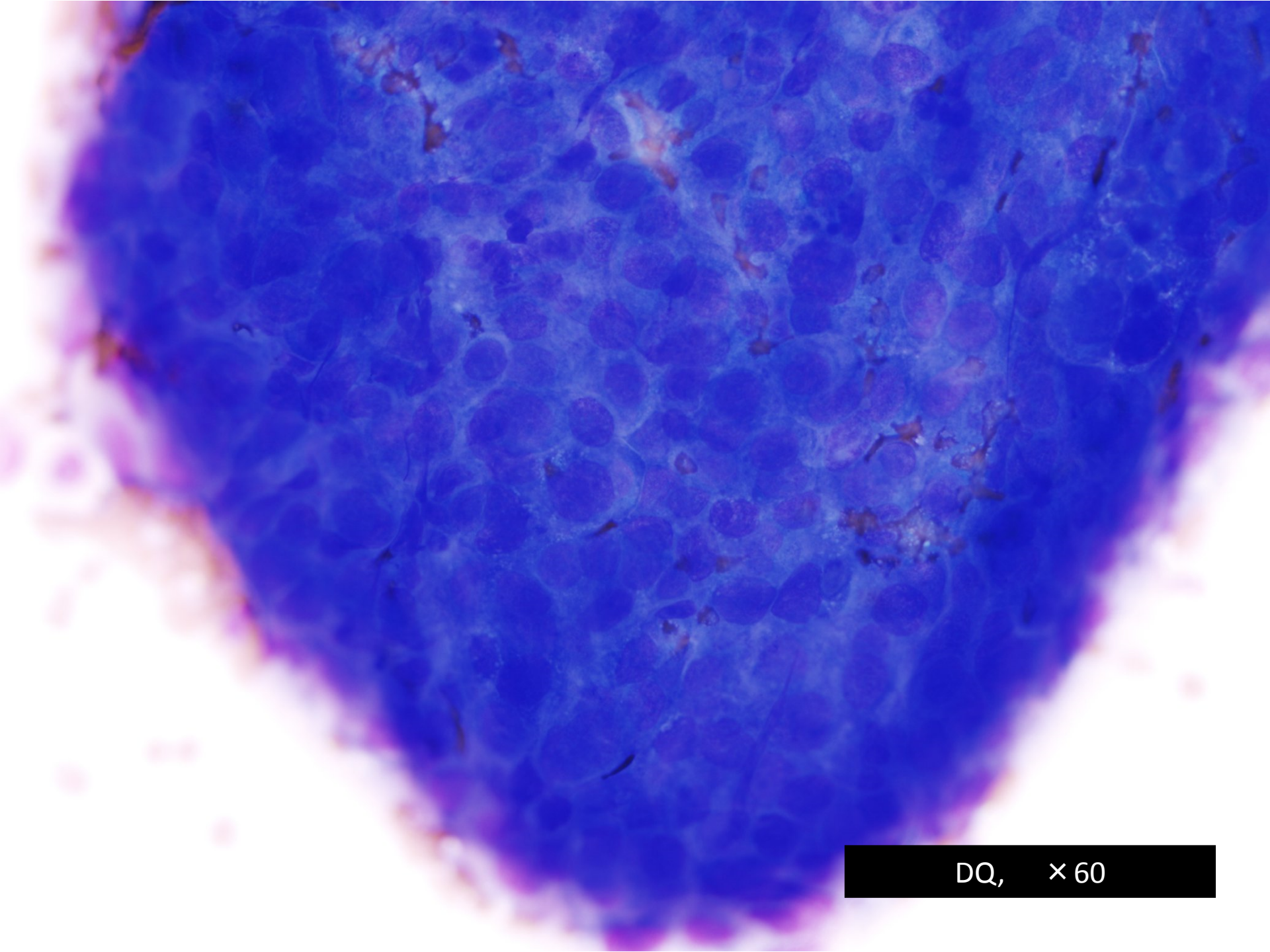

Pap, × 20

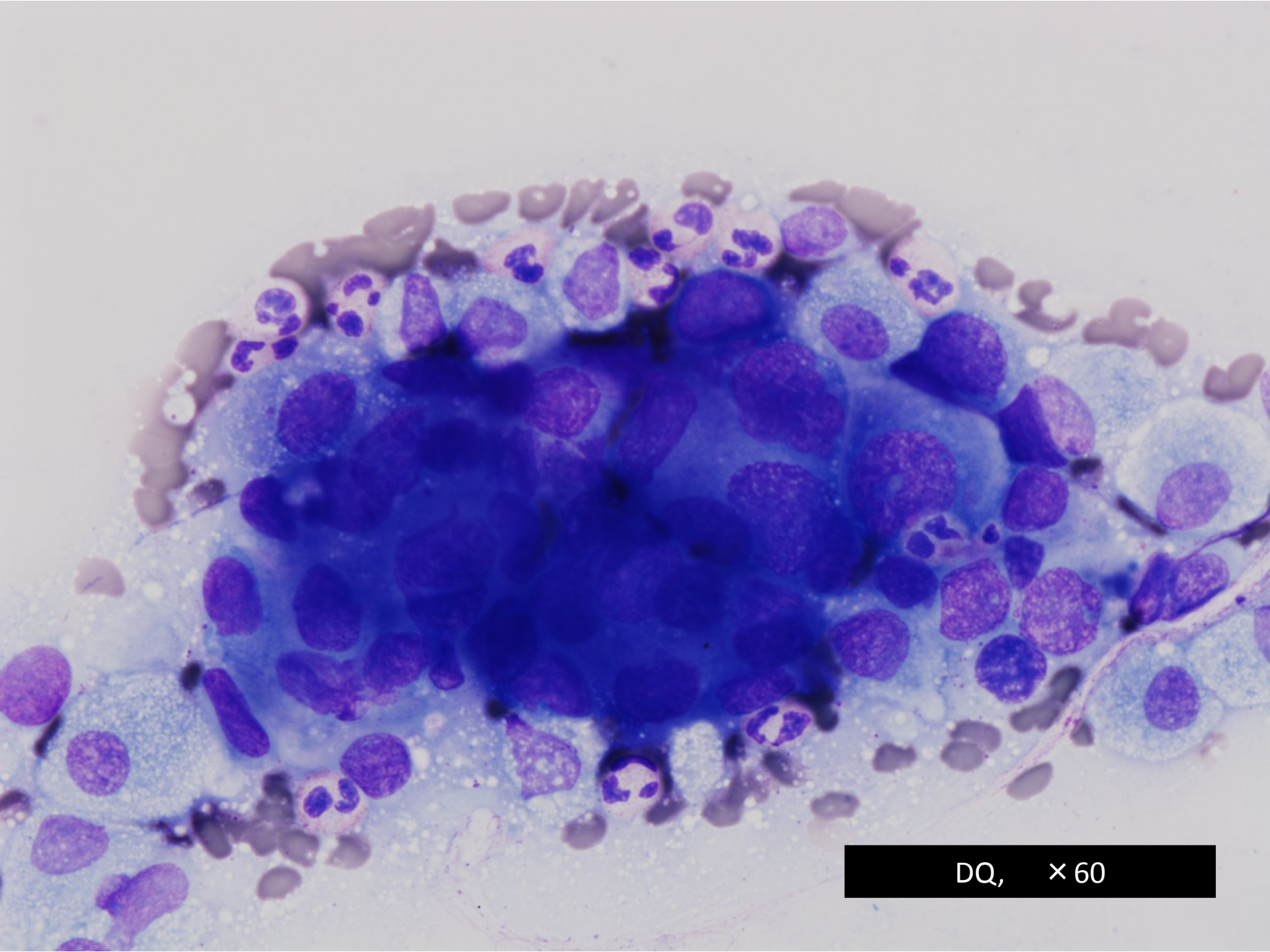

Pap, × 20



Pap, ×40


Pap, ×60


DQ, ×60


DQ, ×60