症例1

- 症 例：60代 男性
- 臨床所見：上行結腸隆起性病変
- 検 体：生検捺印



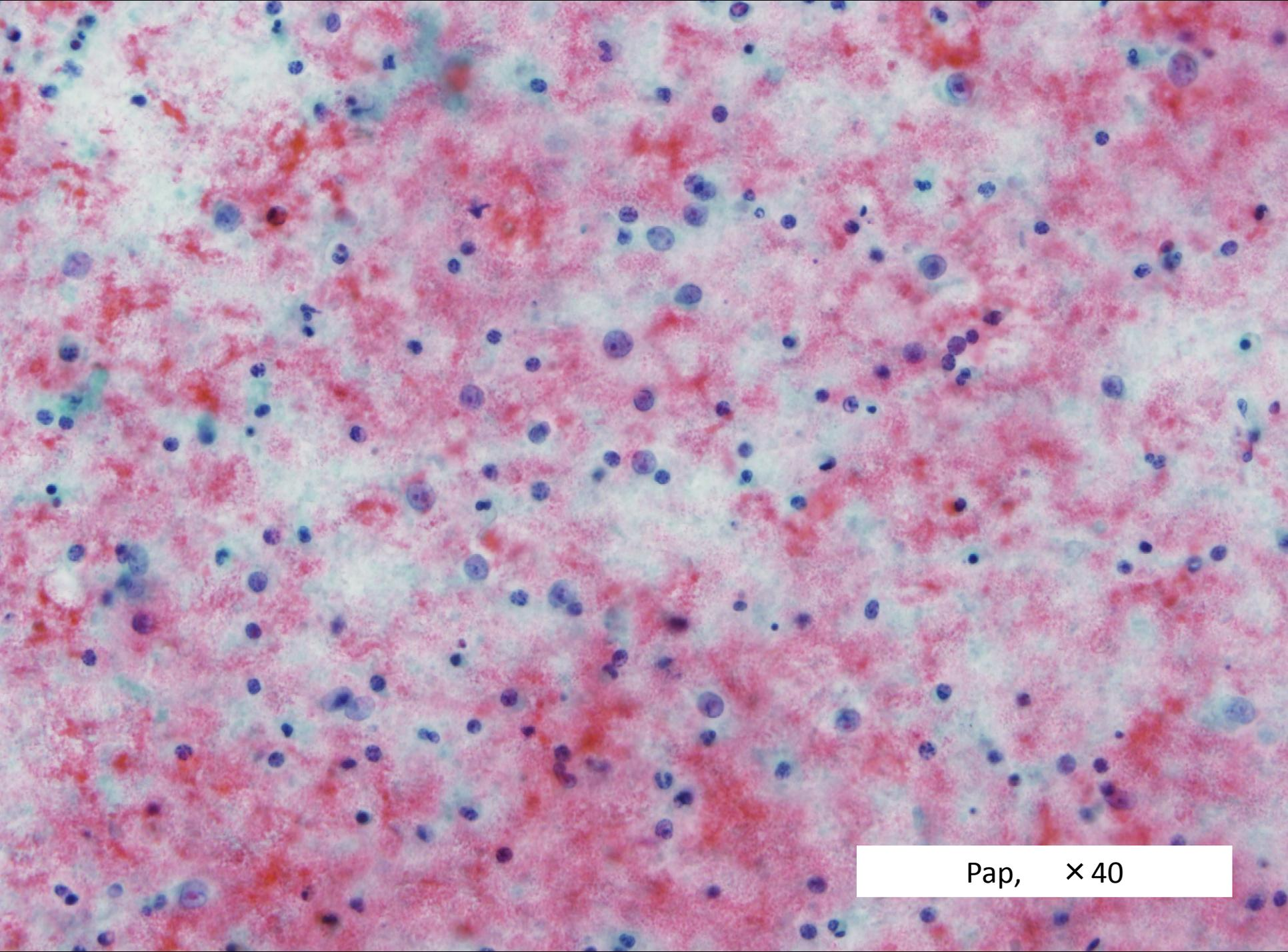

Pap, × 40



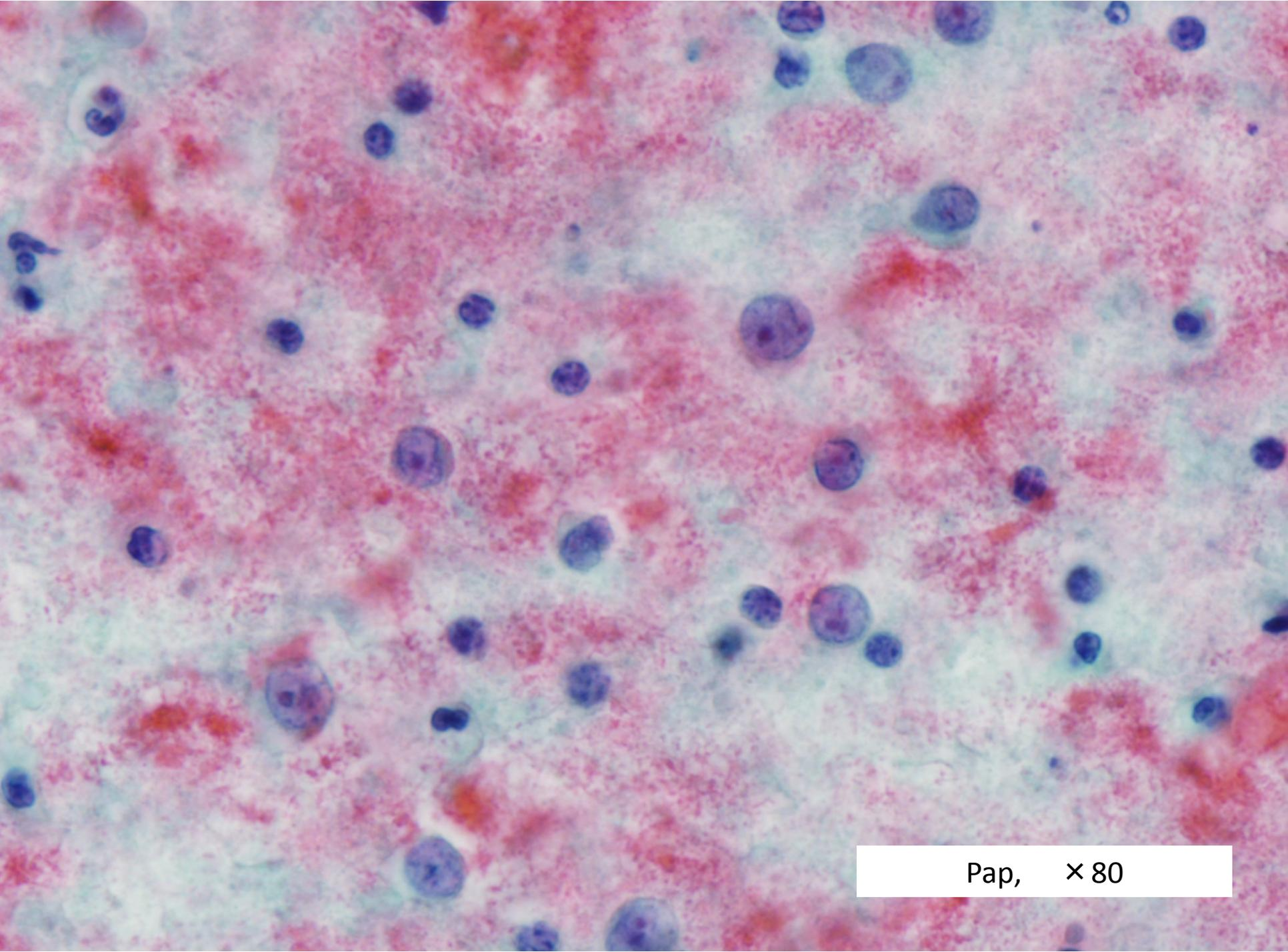

Pap, × 80



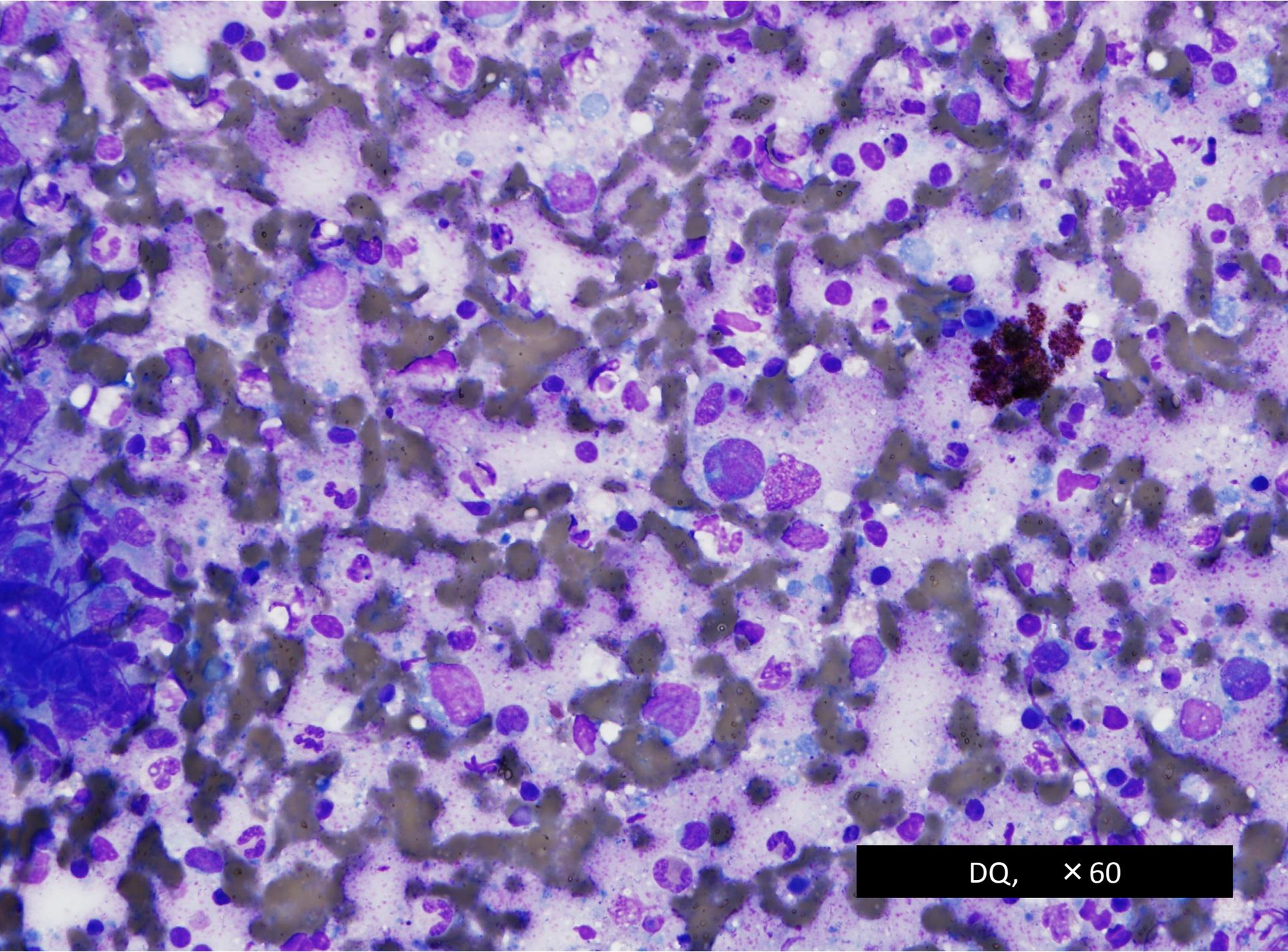

DQ, × 60



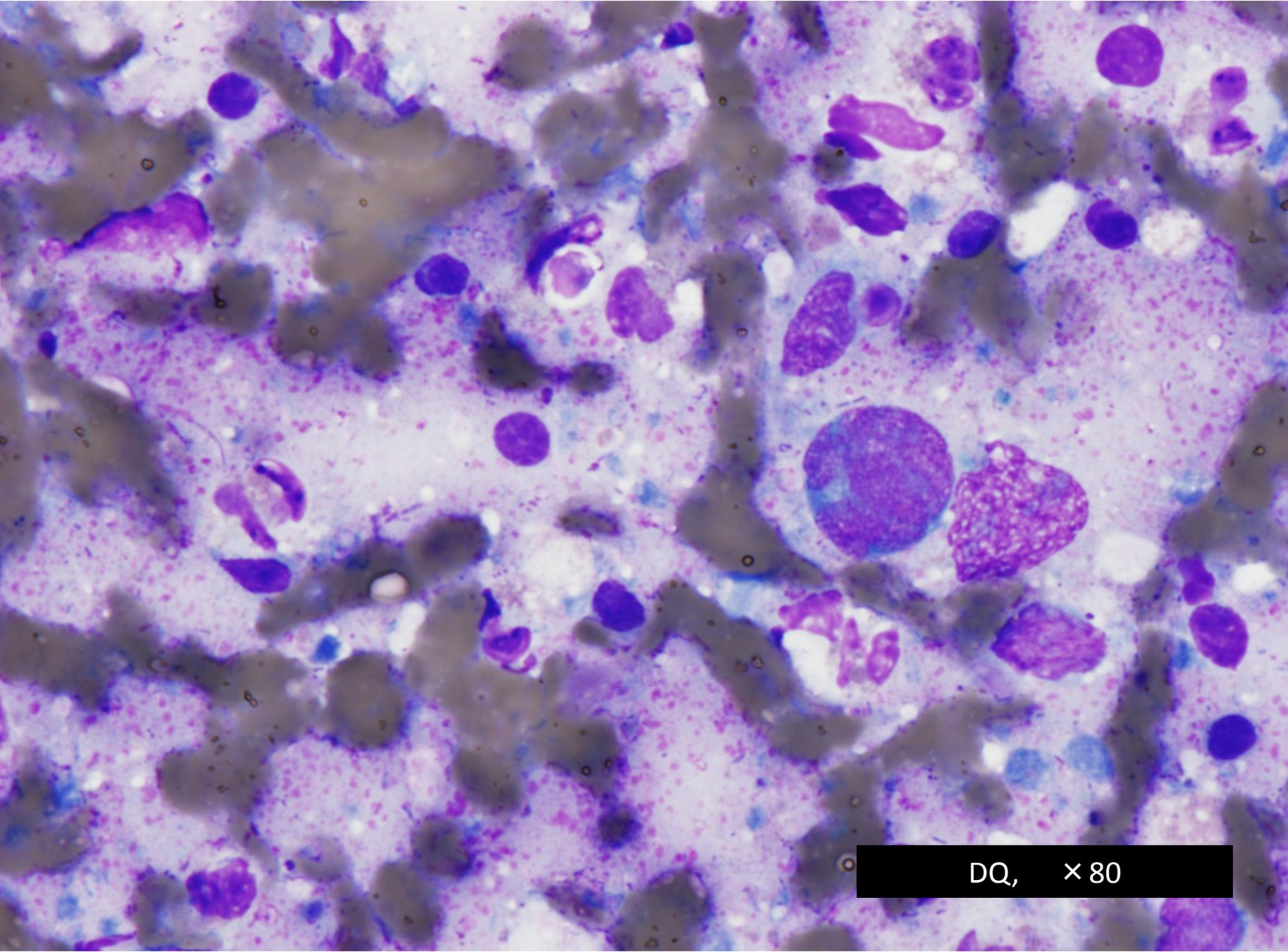

DQ, × 80